

PD-1 and PD-L1 Expression in Renal Cell Carcinoma with Sarcomatoid Differentiation

Richard W. Joseph¹, Sherri Z. Millis², Estrella M. Carballido³, David Bryant², Zoran Gatalica², Sandeep Reddy², Alan H. Bryce³, Nicholas J. Vogelzang⁴, Melissa L. Stanton⁵, Erik P. Castle⁶, and Thai H. Ho³

Abstract

Monoclonal antibodies that target the programmed death-1 (PD-1)–programmed death ligand-1 (PD-L1) axis have anti-tumor activity against multiple cancers. The presence of sarcomatoid differentiation in renal cell carcinoma (RCC) is associated with resistance to targeted therapy and poor responses to IL2 immunotherapy. Given the aggressive nature of RCC with sarcomatoid differentiation and the exclusion of sarcomatoid histology from metastatic RCC clinical trials, less is understood regarding selection of therapies. Here, we characterized the PD-1/PD-L1 axis in RCC with sarcomatoid differentiation. We directly compared two PD-L1 antibodies and found concordance of

PD-L1 positivity in 89% of tested RCCs with sarcomatoid differentiation. Coexpression of PD-L1 on neoplastic cells and the presence of PD-1–positive tumor-infiltrating lymphocytes were identified in 50% (13 of 26) of RCCs with sarcomatoid differentiation. In contrast, only 1 of 29 clear cell RCCs (3%) had concurrent expression of PD-L1 and PD-1 ($P = 0.002$). Our study suggests that RCC with sarcomatoid differentiation may express PD-1/PD-L1 at a higher percentage than RCC without sarcomatoid differentiation, and patients with these tumors may be good candidates for treatment with anti-PD-1/PD-L1 therapies. *Cancer Immunol Res*; 3(12); 1303–7. ©2015 AACR.

Introduction

Monoclonal antibodies that target the programmed death-1 (PD-1)–programmed death ligand-1 (PD-L1) axis have anti-tumor activity against multiple tumor types, including renal cell carcinoma (RCC; ref. 1). RCC and other tumors evade immune surveillance by upregulation of PD-L1, which binds PD-1 on the surface of activated T and B cells and negatively regulates the immune system. Therapeutic blockade of the PD-1/PD-L1 interaction is associated with durable responses in approximately 26% of patients with RCC, and studies suggest that tumor expression of PD-L1 is associated with a greater response to treatment (1–3).

Sarcomatoid differentiation with malignant spindle-shaped cell histologic features occurs in 5% of RCCs and shares some common pathologic features with sarcomas. It is also associated with significantly worse prognosis, with median overall survivals ranging from 4 to 9 months, compared with 29 months for clear-cell RCC (ccRCC; refs. 4–6). The presence of sarcomatoid differ-

entiation in more than 20% of cells in metastatic RCCs (mRCC) is associated with intrinsic resistance to tyrosine kinase inhibitors (TKI), such as VEGF-directed therapy, and poor responses to IL2 immunotherapy (7, 8).

Given the aggressive nature of mRCC with sarcomatoid differentiation, the rarity of the entity, and the exclusion of sarcomatoid differentiation from many clinical trials in mRCC, the selection of systemic therapy for this entity is often empiric. Increased expression of PD-L1 on RCC tumor cells is associated with higher nuclear grade and tumor necrosis (9). We aimed to analyze the PD-1/PD-L1 axis by characterizing the expression of these proteins in RCC with sarcomatoid differentiation. We examined the numbers of PD-1–positive tumor-infiltrating lymphocytes (PD-1⁺TIL) and PD-L1 expression on tumor cells and also report a response to anti-PD-1 immunotherapy in a patient with mRCC with sarcomatoid differentiation.

Materials and Methods

Case selection and histologic review

After approval from the Mayo Clinic Institutional Review Board, we used the Multidisciplinary Genitourinary Diseases Biospecimen Bank at Mayo Clinic (Scottsdale, AZ) to identify patients treated for RCC with sarcomatoid differentiation from 2007 to 2013 (10). As part of the biospecimen effort, an experienced urologic pathologist (M.L. Stanton) centrally reviewed hematoxylin–eosin (H&E)–stained slides for all patient tumors to confirm histologic classification and to systematically record standard pathologic features. In an independent cohort, cases of kidney cancer referred to Caris Life Sciences (Phoenix, AZ) between 2003 and 2014 for commercial molecular profiling were retrieved and evaluated for sarcomatoid components with central pathology review (D. Bryant). Both pathologists were blinded to treatment outcomes.

¹Division of Hematology and Medical Oncology, Mayo Clinic, Jacksonville, Florida. ²Caris Life Sciences, Phoenix, Arizona. ³Division of Hematology and Medical Oncology, Mayo Clinic, Scottsdale, Arizona. ⁴U.S. Oncology/Comprehensive Cancer Centers of Nevada, Las Vegas, Nevada. ⁵Department of Laboratory Medicine and Pathology, Mayo Clinic, Scottsdale, Arizona. ⁶Department of Urology, Mayo Clinic Hospital, Phoenix, Arizona.

Note: Supplementary data for this article are available at Cancer Immunology Research Online (<http://cancerimmunolres.aacrjournals.org/>).

R.W. Joseph and S.Z. Millis contributed equally to this article.

Corresponding Author: Thai H. Ho, Mayo Clinic, 13400 East Shea Boulevard, Scottsdale, AZ 85259. Phone: 480-301-8335; Fax: 480-301-4675; E-mail: ho.thai@mayo.edu

doi: 10.1158/2326-6066.CIR-15-0150

©2015 American Association for Cancer Research.

Immunohistochemistry for PD-L1 and PD-1 expression

Formalin-fixed, paraffin-embedded tissue sections were cut in 5- μ m slices and were deparaffinized and rehydrated. All slides were sectioned within 2 months of staining. Immunohistochemistry (IHC) analysis was performed on tumor samples using commercially available detection kits, automated staining techniques (Benchmark XT, Ventana; AutostainerLink 48, Dako), and antibodies against PD-1 (BD Pharmingen 561273) and PD-L1 (R+D systems clone 130021; Spring Bioscience Clone SP142). For the purposes of IHC scoring in RCC with sarcomatoid differentiation, only the sarcomatoid component was evaluated.

Samples were dichotomized as having positive or negative staining for each protein (11). For the detection of PD-1⁺TILs, the entire tumor was reviewed at $\times 4$ magnification, and the area of highest density of PD-1⁺ TILs adjacent to malignant cells was counted at $\times 400$ (No. of PD-1⁺ TILs/high-power field). For PD-1, a count of 0+ PD-1⁺ TILs per high-power field was considered negative, and a count of 1+ or greater was considered positive. For PD-L1, the expression was evaluated on a semiquantitative scale (0–3+): 0 for absent, 1+ for weak, 2+ for moderate, and 3+ for strong membranous and cytoplasmic staining. The percentage of PD-L1⁺ cells at the highest intensity was recorded. For PD-L1, less than 5% staining or a score of 0 or 1+ was considered negative, and 5% or more staining or a score of 2+ or 3+ was considered positive. All testing was performed at Caris Life Sciences, a Clinical Laboratory Improvement Act—certified and College of American Pathologists—accredited molecular profiling laboratory.

Statistical analysis

Prism v6.02 software (GraphPad) was used for statistical analysis. Comparisons between ccRCC and RCC with sarcomatoid differentiation were evaluated with the Fisher exact test, and a two-tailed $P < 0.05$ was considered statistically significant.

Results

Comparison of patient characteristics and clinicopathologic features

From the Mayo Clinic Biospecimen Bank, we retrieved samples from 19 patients with RCC with sarcomatoid differentiation; the independent (Caris Life Sciences) cohort included 112 cases of renal cancer, 91 of which were ccRCC without sarcomatoid differentiation and 21 were RCC with sarcomatoid differentiation.

Table 1 compares the demographic, pathologic, and clinical features of the two groups: RCC with sarcomatoid differentiation ($n = 40$) and ccRCC ($n = 91$). In both groups, tumors were collected from more men than women. In RCC with sarcomatoid differentiation, 83% of the tumors were metastatic at the time of molecular profiling.

To determine the concordance between the commercially available anti-PD-L1 antibody clones, serial sections from the 19 biobank samples of RCC with sarcomatoid differentiation were stained with either the SP142 or 130021 antibody (Fig. 1). When PD-L1 IHC scoring was dichotomized, 17 of the 19 samples (89%) had concordant positive or negative scores in serial sections (Supplementary Table).

Coexpression of PD-1 and PD-L1

Of the 112 Caris cases, IHC results for both PD-1 and PD-L1 were available for 29 cases of ccRCC and 7 cases of RCC with sarcomatoid differentiation. In the 26 total cases of RCC with sarcomatoid differentiation, the presence of PD-1⁺ TILs was identified in 25 cases (96%; Fig. 2). In contrast, PD-1⁺ TILs were identified in 18 of 29 cases of ccRCC (62%; $P = 0.003$). PD-L1 expression was identified in 14 cases (54%) of RCC with sarcomatoid differentiation and 5 cases (17%) of ccRCC ($P = 0.006$). Coexpression of PD-1/PD-L1 was identified in 13 cases (50%) of RCC with sarcomatoid differentiation. In contrast, only one ccRCC case (3%) had concurrent PD-1/PD-L1 expression ($P = 0.002$).

Tumor response to anti-PD-1 immunotherapy

In April 2014, a 47-year-old man sought care for headaches and left-sided ptosis. Imaging revealed a right renal mass (5.9-cm lesion) with multifocal brain and lung metastases. A biopsy of a lung nodule confirmed sarcomatoid differentiation. He was started on palliative radiation to his brain metastases in April 2014, followed by sequential systemic therapies consisting of gemcitabine/doxorubicin (3 cycles), gemcitabine/capecitabine/bevacizumab (4 cycles), pazopanib (2 cycles), and axitinib (2 cycles) until March 2015. Although he was taking axitinib, a new subcutaneous nodule developed and he underwent a core biopsy of the nodule to evaluate the PD-1/PD-L1 axis. The biopsy revealed 75% sarcomatoid differentiation with the remainder clear cell elements. The sarcomatoid component was PD-L1⁺ (IHC 2+, 5%) and PD-1⁻ (0 PD-1⁺ TILs/high-power field; Fig. 3). On the basis of the PD-L1 expression, he was then treated with off-label pembrolizumab (2 mg/kg) beginning in March 2015. Imaging demonstrated disappearance of the

Table 1. Patient demographics and clinical characteristics

Characteristic	Group ^a		P
	RCC-Sarc (n = 40)	ccRCC (n = 91)	
Age, y	51 (33–88)	65 (40–86)	
Men	34 (85)	68 (75)	0.25
Documented metastasis at time of tumor profiling			<0.001
Metastatic	33 (83)	29 (32)	
Missing	7 (17)	62 (68)	
Sarcomatoid component (%)	72 (10–100)	0	<0.001
Fuhrman grade			<0.001
4	40 (100)	6 (7)	
3	0	31 (34)	
2	0	40 (44)	
1	0	13 (14)	
Missing	0	1 (1)	

Abbreviation: RCC-Sarc, renal cell carcinoma with sarcomatoid differentiation.

^aValues are median (range) or number of patients (%).

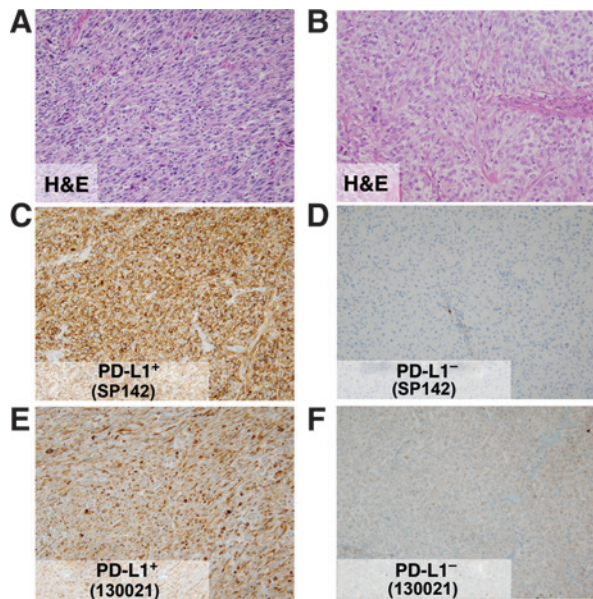

Figure 1. Representative PD-L1 immunohistochemical staining in two samples of RCC with sarcomatoid differentiation. A and B, H&E staining. C and D, staining with SP142 anti-PD-L1 antibody showing positive (C) and negative staining (D). E and F, staining with 130021 anti-PD-L1 antibody showing positive (E) and negative staining (F). A, C, and E are from a PD-L1⁺ RCC. B, D, and F are from a PD-L1⁻ RCC. All panels, original magnification, ×20.

biopsied PD-L1⁺ subcutaneous nodule. To date, the patient has completed four cycles of pembrolizumab, and his most recent imaging in July 2015 showed mixed response, with progression in subcarinal lymph nodes and no recurrence of the previously biopsied nodule.

Discussion

The presence of sarcomatoid histologic features in RCC is associated with a significantly worse prognosis. In addition, patients with RCCs with sarcomatoid differentiation are thought not to be ideal candidates for high-dose IL2 immunotherapy and only receive modest benefit from targeted therapies, when compared with ccRCC (7, 8). Although PD-L1 expression has been studied in ccRCC and non-ccRCC, few data exist regarding the PD-1/PD-L1 axis in RCC with sarcomatoid differentiation (12, 13). To our knowledge, our study is the first report of increased expression of PD-L1 on tumor cells concurrent with PD-1⁺ TILs in RCC with sarcomatoid differentiation. We also report the regression of a VEGF-refractory mRCC nodule with sarcomatoid differentiation after anti-PD-1 treatment, similar to a case presented by McDermott and colleagues (14) with the anti-PD-L1 agent MPDL3280A. These cases continue to support the therapeutic potential of PD-1/PD-L1 blockade for sarcomatoid RCC.

Aberrant expression of PD-L1, as assessed by antibody clone 5H1, occurs in 24% of ccRCCs and is associated with more aggressive pathologic features, including higher T-stage and higher-grade tumors (15). PD-L1 expression, as assessed by clones SP142 and 130021, was identified in 17% of ccRCCs without sarcomatoid differentiation and 54% of RCCs with sarcomatoid differentiation in our study. Concurrent PD-1/PD-L1 expression

with sarcomatoid differentiation was observed in 50% of tested tumors, compared with 0% to 79% of various solid tumors in a prior study (11). Anti-PD-1 therapies are approved in the second-line setting by the FDA for lung cancer and melanoma, which have concurrent PD-1/PD-L1 expression of 43% and 58%, respectively.

Reports have also demonstrated an inverse relationship between PD-L1 expression and VEGF activation. In the first report, Joseph and colleagues (16) identified in ccRCC an inverse association between PD-L1 and genes in the VEGF pathway, including *VEGFA*, *VEGFR1*, and *VEGFR2*. In the second report, Choueiri and colleagues (13) demonstrated that patients with PD-L1⁺ tumors were less likely to respond to anti-VEGF TKIs. These findings suggest that patients with PD-L1⁺ RCC may benefit more from monoclonal antibodies targeting the PD-1/PD-L1 axis than from traditional anti-VEGF agents. The presence of PD-1⁺ TILs suggests an increase in antitumor response, but, despite the increased inflammatory infiltrates, the presence of sarcomatoid differentiation is associated with a poor response to targeted therapies and shorter overall survivals. The concurrent expression of PD-L1 may attenuate the antitumor response and negatively regulate the immune system.

Our study has several limitations. First, our study is retrospective, and we could not define an amount of PD-L1 or PD-1 expression that was associated with response to therapeutic blockade of the PD-1/PD-L1 interaction. We dichotomized PD-L1 as positive or negative, based on a threshold determined

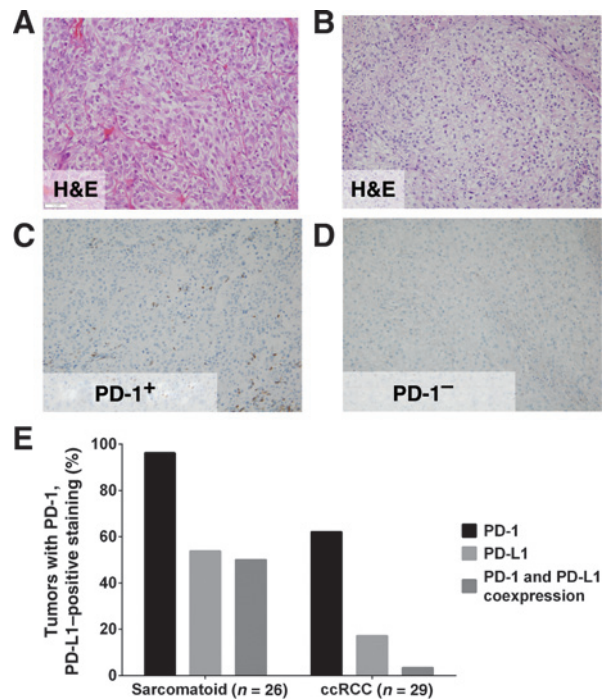

Figure 2. Representative immunohistochemical staining of PD-1 expression in RCC with sarcomatoid features and ccRCC. Staining of sarcomatoid (A and C) and ccRCC (B and D) samples. A and B, H&E. C and D, staining with anti-PD-1 antibody showing positive staining of sarcomatoid RCC (C) and negative staining of ccRCC (D). All panels, original magnification ×20. E, percentage of tumors with PD-L1 expression (clone 130021), PD-1⁺ TILs, or coexpression of PD-L1 and PD-1 in sarcomatoid RCC or ccRCC.

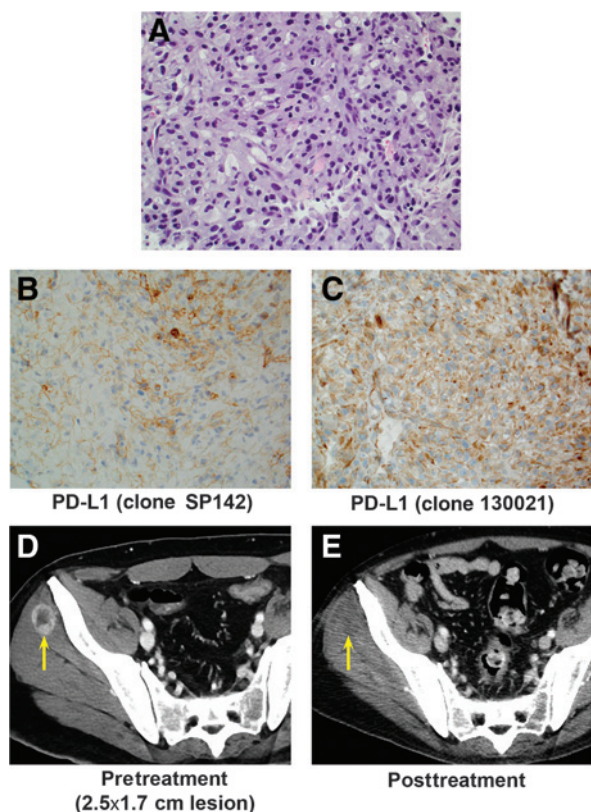

Figure 3. PD-L1 expression and tumor response to anti-PD-1 immunotherapy in a patient with mRCC with sarcomatoid differentiation. A–C, staining of biopsied tumor nodule with H&E (A), with antibody SP142 to PD-L1 (B), or with antibody 130021 to PD-L1 (C). All panels, original magnification, $\times 40$. D and E, serial computed tomographic imaging of biopsied tumor nodule (arrow) before (D) and after (E) initiation of pembrolizumab.

in a phase I clinical trial of anti-PD-L1 immunotherapy, in which the SP142 clone was used to screen for PD-L1⁺ tumors (1). PD-L1 positivity was defined as 5% or more of tumor cells with a 20% PD-L1 prevalence by IHC in RCC tumors, and similar thresholds were used in multiple studies for both PD-1 and PD-L1 inhibitors (1, 11). In our study, PD-L1 expression was identified in 54% and 17% of RCC with sarcomatoid differentiation and ccRCC, respectively. Further study is warranted to identify expression thresholds linked to improved treatment responses.

Second, tumor heterogeneity can make the molecular characterization of sarcomatoid differentiation challenging to study because it can arise from various RCC histologies and is often intermixed with adjacent epithelial components. Discordant PD-L1 expression between primary kidney tumors and metastases was observed in 21% of samples in one study (17). For scoring PD-L1 and PD-1, only the sarcomatoid component was evaluated by our pathologists, and we did not segregate tumor-associated macrophages expressing PD-L1 (13). Serial slides from whole blocks were evaluated rather than tissue microarrays because tissue microarrays may not accurately represent PD-L1 and PD-1 heterogeneity (18). We directly compared two commercial PD-L1 antibodies on serial formalin-fixed, paraffin-embedded sections and found concordance of PD-L1 positivity in 89% of tested RCCs with sarcomatoid differentiation. We also assessed both PD-L1

expression and treatment response in a subcutaneous nodule after one cycle of pembrolizumab.

Third, our molecular profiling results were from tests ordered by clinicians as part of clinical care. There may be selection bias, and our cohort most likely represents more advanced cancer cases. Indeed, if our results are confirmed in future studies, these tumor subsets should not be excluded from clinical trials of monoclonal antibodies targeting the PD-1/PD-L1 axis.

Compared with ccRCC, challenges exist in defining a standard of care for mRCC with sarcomatoid features. In an analysis of RCC treated with VEGF-directed therapy, no response was noted in RCC with sarcomatoid histologies making up more than 20% of the tumor (7). In a retrospective study, most patients had progressive disease as their best response to mTOR therapy. Similarly, the presence of sarcomatoid histology is associated with poor responses to IL2 immunotherapy (8). Cytotoxic chemotherapy is often initiated; in a phase II study of gemcitabine/ifosfamide, the median progression-free survival was 2.2 months (6, 19). In a phase II trial using the combination of doxorubicin 50 mg/m² and gemcitabine 1,500 mg/m² every 2 weeks in 39 patients with RCC with sarcomatoid features, partial responses (16%) and stable disease (26%) were observed (20).

Our data indicate that RCCs with sarcomatoid differentiation express both PD-L1 and PD-1, which supports the potential for therapeutic blockade of the PD-1/PD-L1 pathway for this entity that traditionally has poor responses to IL2 immunotherapy.

Disclosure of Potential Conflicts of Interest

R.W. Joseph is a consultant/advisory board member for Bristol-Myers Squibb, Nektar, and Castle Biosciences. N.J. Vogelzang is a member of the research committee of U.S. Oncology Research, reports receiving commercial research support from Merck, has received speakers bureau honoraria from Genentech, has ownership interest (including patents) in Caris, and is a consultant/advisory board member for Caris and Pfizer. No potential conflicts of interest were disclosed by the other authors.

Disclaimer

The contents of this article are solely the responsibility of the authors and do not necessarily represent the official view of the NIH.

Authors' Contributions

Conception and design: R.W. Joseph, S.Z. Millis, S. Reddy, N.J. Vogelzang, T.H. Ho

Development of methodology: R.W. Joseph, S.Z. Millis, Z. Gatalica, T.H. Ho

Acquisition of data (provided animals, acquired and managed patients, provided facilities, etc.): R.W. Joseph, S.Z. Millis, E.M. Carballido, D. Bryant, Z. Gatalica, S. Reddy, A.H. Bryce, N.J. Vogelzang, M.L. Stanton, T.H. Ho

Analysis and interpretation of data (e.g., statistical analysis, biostatistics, computational analysis): R.W. Joseph, S.Z. Millis, S. Reddy, A.H. Bryce, N.J. Vogelzang, T.H. Ho

Writing, review, and/or revision of the manuscript: R.W. Joseph, S.Z. Millis, E.M. Carballido, Z. Gatalica, S. Reddy, N.J. Vogelzang, E.P. Castle, T.H. Ho

Administrative, technical, or material support (i.e., reporting or organizing data, constructing databases): S.Z. Millis, N.J. Vogelzang, T.H. Ho

Study supervision: Z. Gatalica, T.H. Ho

Acknowledgments

The authors thank all patients and their families for contributions to this study.

Grant Support

The work was supported by the Gloria A. and Thomas J. Dutton Jr, Kidney Research Endowment (Mayo Clinic). This project was supported in part by

funding from the Center for Individualized Medicine (CIM). T.H. Ho is supported by funding from the ASCO Young Investigator Award from the Kidney Cancer Association, the Action to Cure Kidney Cancer, a Kathryn H. and Roger Penske Career Development Award to Support Medical Research, a Gerstner Family Foundation Career Development Award, and a U.S. NIH grant (K12CA90628). R.W. Joseph is supported by a grant from the American Association for Cancer Research and the Mayo Clinic Center for Individualized Medicine established through a gift from the Gerstner Family. This publication was made possible by CTSA grant number UL1 TR000135 from

the National Center for Advancing Translational Sciences (NCATS), a component of the NIH.

The costs of publication of this article were defrayed in part by the payment of page charges. This article must therefore be hereby marked *advertisement* in accordance with 18 U.S.C. Section 1734 solely to indicate this fact.

Received June 19, 2015; revised August 5, 2015; accepted August 12, 2015; published OnlineFirst August 25, 2015.

References

- Herbst RS, Soria JC, Kowanetz M, Fine GD, Hamid O, Gordon MS, et al. Predictive correlates of response to the anti-PD-L1 antibody MPDL3280A in cancer patients. *Nature* 2014;515:563–7.
- Brahmer JR, Tykodi SS, Chow LQ, Hwu WJ, Topalian SL, Hwu P, et al. Safety and activity of anti-PD-L1 antibody in patients with advanced cancer. *N Engl J Med* 2012;366:2455–65.
- Topalian SL, Hodi FS, Brahmer JR, Gettinger SN, Smith DC, McDermott DF, et al. Safety, activity, and immune correlates of anti-PD-1 antibody in cancer. *N Engl J Med* 2012;366:2443–54.
- Motzer RJ, Escudier B, Tomczak P, Hutson TE, Michaelson MD, Negrier S, et al. Axitinib versus sorafenib as second-line treatment for advanced renal cell carcinoma: overall survival analysis and updated results from a randomised phase 3 trial. *Lancet Oncol* 2013;14:552–62.
- Shuch B, Said J, La Rochelle JC, Zhou Y, Li G, Klatte T, et al. Cytoreductive nephrectomy for kidney cancer with sarcomatoid histology: is up-front resection indicated and, if not, is it avoidable? *J Urol* 2009;182:2164–71.
- Escudier B, Droz JP, Rolland F, Terrier-Lacombe MJ, Gravis G, Beuzeboc P, et al. Genitourinary Group of the French Federation of Cancer Centers. Doxorubicin and ifosfamide in patients with metastatic sarcomatoid renal cell carcinoma: a phase II study of the Genitourinary Group of the French Federation of Cancer Centers. *J Urol* 2002;168:959–61.
- Golshayan AR, George S, Heng DY, Elson P, Wood LS, Mekhail TM, et al. Metastatic sarcomatoid renal cell carcinoma treated with vascular endothelial growth factor-targeted therapy. *J Clin Oncol* 2009;27:235–41.
- Leibovich BC, Han KR, Bui MH, Pantuck AJ, Dorey FJ, Figlin RA, et al. Scoring algorithm to predict survival after nephrectomy and immunotherapy in patients with metastatic renal cell carcinoma: a stratification tool for prospective clinical trials. *Cancer* 2003;98:2566–75.
- Thompson RH, Dong H, Lohse CM, Leibovich BC, Blute ML, Chevillat JC, et al. PD-1 is expressed by tumor-infiltrating immune cells and is associated with poor outcome for patients with renal cell carcinoma. *Clin Cancer Res* 2007;13:1757–61.
- Ho TH, Nateras RN, Yan H, Park JG, Jensen S, Borges C, et al. A multidisciplinary biospecimen bank of renal cell carcinomas compatible with discovery platforms at Mayo Clinic, Scottsdale, Arizona. *PLoS ONE* 2015; 10:e0132831.
- Gatalica Z, Snyder C, Maney T, Ghazalpour A, Holterman DA, Xiao N, et al. Programmed cell death 1 (PD-1) and its ligand (PD-L1) in common cancers and their correlation with molecular cancer type. *Cancer Epidemiol Biomarkers Prev* 2014;23:2965–70.
- Choueiri TK, Fay AP, Gray KP, Callea M, Ho TH, Albiges L, et al. PD-L1 expression in nonclear-cell renal cell carcinoma. *Ann Oncol* 2014;25: 2178–84.
- Choueiri TK, Figueroa DJ, Fay AP, Signoretti S, Liu Y, Gagnon R, et al. Correlation of PD-L1 tumor expression and treatment outcomes in patients with renal cell carcinoma receiving sunitinib or pazopanib: results from COMPARZ, a randomized controlled trial. *Clin Cancer Res* 2015; 21:1071–7.
- McDermott DF, Sznol M, Sosman JA, Soria JC, Gordon MS, Hamid O, et al. Immune correlates and long term follow up of a phase IA study of MPDL3280A, an engineered PD-L1 antibody, in patients with metastatic renal cell carcinoma (MRCC) [abstract]. *Ann Oncol* 2014;25(suppl 4): iv280.
- Thompson RH, Kuntz SM, Leibovich BC, Dong H, Lohse CM, Webster WS, et al. Tumor B7-H1 is associated with poor prognosis in renal cell carcinoma patients with long-term follow-up. *Cancer Res* 2006;66:3381–5.
- Joseph RW, Parasramka M, Eckel-Passow JE, Serie D, Wu K, Jiang L, et al. Inverse association between programmed death ligand 1 and genes in the VEGF pathway in primary clear cell renal cell carcinoma. *Cancer Immunol Res* 2013;1:378–85.
- Callea M, Albiges L, Gupta M, Cheng SC, Genega EM, Fay AP, et al. Differential expression of PD-L1 between primary and metastatic sites in clear cell renal cell carcinoma. *Cancer Immunol Res* 2015 May 26. [Epub ahead of print].
- Eckel-Passow JE, Lohse CM, Sheinin Y, Crispin PL, Krco CJ, Kwon ED. Tissue microarrays: one size does not fit all. *Diagn Pathol* 2010;5:48.
- Bangalore N, Bhargava P, Hawkins MJ, Bhargava P. Sustained response of sarcomatoid renal-cell carcinoma to MAID chemotherapy: case report and review of the literature. *Ann Oncol* 2001;12:271–4.
- Haas NB, Lin X, Manola J, Pins M, Liu G, McDermott D, et al. A phase II trial of doxorubicin and gemcitabine in renal cell carcinoma with sarcomatoid features: ECOG 8802. *Med Oncol* 2012;29:761–7.