

REVIEW ARTICLE**Iron-Chelating Therapy and the Treatment of Thalassemia**

By Nancy F. Olivieri and Gary M. Brittenham

THE LAST 3 decades have witnessed profound changes in the management of patients with thalassemia major. Regular red blood cell (RBC) transfusions eliminate the complications of anemia and compensatory bone marrow (BM) expansion, permit normal development throughout childhood, and extend survival. In parallel, transfusions result in a "second disease" while treating the first, that of the inexorable accumulation of tissue iron that, without treatment, is fatal in the second decade of life. Further altering the prognosis of thalassemia major over the last 20 years has been progress in the development of iron-chelating therapy for iron overload. Deferoxamine mesylate, first introduced in short-term studies in iron-loaded patients in the early 1960s, gained acceptance as standard therapy over a decade later in countries able to support the high costs of this therapy. Twenty years later, extended survival free of iron-induced complications, and dramatically improved quality of life, are observed in well-chelated patients. Indeed, over this period, iron-chelating therapy for thalassemia major has resulted in one of the most dramatic alterations in morbidity and mortality associated with a genetic disease. In this review the experience gained in the use of deferoxamine, the benefits of and problems associated with this agent in the treatment and prevention of iron overload, and recent progress in the development of orally effective iron-chelating drugs will be reviewed.

ADJUNCTS TO THE USE OF CHELATING THERAPY

Adjuncts to the use of chelating therapy to reduce iron accumulation in patients with thalassemia major include the judicious use of transfusion to minimize iron loading while adequately suppressing endogenous erythropoiesis, the appropriate timing of splenectomy to minimize administration of transfusions, and the specific therapy of complications that may result from iron-induced organ damage. These will be briefly reviewed here.

Transfusion Regimens

Untransfused children with homozygous β -thalassemia usually exhibit some or all of the complications of anemia and ineffective erythropoiesis; the prevention of these complications is the goal of regular transfusions.⁵ The transfusion regimen itself appears critical in the control of body iron loading. Maintenance of a regimen in which pretransfusion hemoglobin concentrations do not exceed 9.5 g/dL has been shown to result in a reduced transfusion requirement and

improved control of body iron burden,⁷ compared with a transfusion schedule (termed "supertransfusion") in which baseline hemoglobins are permitted to exceed 11⁸ g/dL.

Type of RBC Concentrates

Early studies of the use of neocytes, or young RBCs, predicted that prolonged survival in vivo of these concentrates should reduce the RBC mass required to maintain appropriate baseline hemoglobin concentrations.¹ Clinical investigations confirmed that an extension of transfusion interval of 13% to 25% in thalassemia could be achieved with the use of neocytes.¹²⁻¹⁶ A recent study found that a 15% extension of transfusion interval during administration of neocyte concentrates, expected to minimally reduce the requirement for iron chelation therapy, could be achieved but at the cost of an increased exposure to donated units and a fivefold increment in preparation expenses over those of standard concentrates.¹⁶ Hence, the use of neocytes should have a limited impact on the long-term management of most chronically transfused patients. In contrast, the use of automated RBC exchange transfusions in regularly transfused patients with sickle cell disease has been reported to substantially reduce transfusional iron accumulation, permitting reduction in the intensity of chelation therapy.¹⁷ Pilot studies in thalassemia major¹⁸ suggest that a similar approach may warrant careful evaluation in this disorder.

Splenectomy

In patients with thalassemia in whom yearly transfusion requirements exceed 200 mL packed cells per kilogram body weight, splenectomy should significantly diminish RBC requirements and iron accumulation.^{19,20} Hypersplenism may be avoided by early and regular transfusion; many patients reaching adolescence in this decade have not required splenectomy.²¹ Because of the risk of postsplenectomy infection,

From The Hospital for Sick Children, Toronto, Ontario, Canada; and MetroHealth Medical Center, Case Western Reserve University, Cleveland, OH.

Submitted February 29, 1996; accepted October 1, 1996.

N.F.O. is a Scientist of the Medical Research Council of Canada. Address reprint requests to Nancy F. Olivieri, MD, Director, Hemoglobinopathy Program, The Hospital for Sick Children, Room 9413, 555 University Ave, Toronto, Ontario, Canada M5G 1X8.

© 1997 by The American Society of Hematology.

0006-4971/97/8903-0043\$3.00/0

splenectomy should generally be delayed until the age of 5 years or later.²²

Treatment of Hepatitis

Liver disease is reported as a common cause of death after age 15 years in patients with thalassemia.²³ Iron-induced hepatic damage is exacerbated by a second complication of transfusions, infection with hepatitis C virus,^{24,25} the most frequent cause of hepatitis in thalassemic children.²⁶ The high incidence of liver failure and hepatocellular carcinoma in patients who have acquired the virus through transfusions²⁷ supports the use of antiviral therapy for patients with thalassemia. The results of recent trials of interferon- α in hepatitis-C-infected patients with thalassemia^{28,29} suggest that the clinical and pathologic responses to this agent may be inversely related to body iron burden.²⁹ The effectiveness of antiviral therapy in thalassemia may therefore depend on that of iron-chelating therapy; such therapy should be intensified in hepatitis-C-infected patients.

Iron Overload

The most important consequence of life-saving transfusions in thalassemia is the inexorable accumulation of iron within tissues, causing progressive organ dysfunction that is fatal without chelating therapy.² The toxicity of iron has been thoroughly reviewed previously.³⁰ Here, the sites and toxicity of chelatable iron important in patients with thalassemia will be briefly considered.

SITES AND TOXICITY OF IRON IN VIVO

Nontransferrin-Bound Iron

The toxicity of iron is mediated, in part, by its catalysis of reactions which generate free hydroxyl radicals, propagators of oxygen-related damage.³⁰⁻³² Hydroxyl radicals induce lipid peroxidation of cellular organelles including mitochondria, lysosomes, and sarcoplasmic membranes. Evidence of peroxidant damage has been demonstrated in vivo in the tissues of iron-loaded animals³³ and of thalassemic patients.³⁴ Iron unbound to storage or transport proteins is particularly toxic in this regard; in normal individuals, tight binding of plasma iron to the transport protein transferrin prevents the catalytic activity of iron in free radical production.^{35,36} In very heavily iron-loaded patients, transferrin becomes fully saturated and a nontransferrin-bound fraction of iron becomes detectable in plasma.³⁷⁻⁴³ Nontransferrin-bound iron may accelerate the formation of free hydroxyl radical⁴¹ and facilitate uptake of iron by tissues.^{35,44} The effectiveness of an iron-chelating agent depends in part on its ability to bind nontransferrin-bound iron over sustained periods of time, thereby decreasing tissue uptake and iron-catalyzed toxic reactions.

Chelatable Tissue Iron

On delivery to cells by transferrin, iron is immediately available for chelation from a low-molecular-weight iron pool through which the intracellular traffic of iron may pass.⁴⁵ When this pool is large, it may be toxic to cells with a limited capacity to generate iron storage proteins.^{46,47} Excess iron is deposited in reticuloendothelial cells, where it

appears to be relatively harmless, or in parenchymal tissues, where it may cause significant damage.³⁰

Deferoxamine

Iron overload may be prevented or treated with a chelating agent capable of complexing with iron and promoting its excretion. The only iron-chelating agent presently available for clinical use is deferoxamine B, a trihydroxamic acid produced by *Streptomyces pilosus*, with relative specificity for ferric iron.⁴⁸ Deferoxamine is poorly absorbed orally⁴⁹ and rapidly metabolized in plasma,⁵⁰ conferring on the drug its principal drawback: the requirement for prolonged parenteral infusions during which plasma concentrations reach a plateau at 12 hours.³⁰ The sources of iron chelatable by deferoxamine have been thoroughly reviewed.^{22,30,51,52} Iron bound by deferoxamine is rendered virtually inactive metabolically and deferoxamine can prevent or reverse effects of free radical formation and lipid peroxidation in many experimental systems.^{33,44,53-57}

Clinical Use of Deferoxamine

Substantial iron excretion was first reported after administration of intramuscular, intravenous (IV),^{58,59} and subcutaneous bolus injections⁶⁰ of deferoxamine in the early 1960s. A decade later, chronic intramuscular administration was shown to slow iron accumulation and arrest hepatic fibrosis in transfused patients.⁶¹ Over the next 10 years, the effectiveness of 24-hour infusions of IV^{62,63} and subcutaneous deferoxamine,^{64,65} the efficacy and feasibility of 12-hour subcutaneous infusions,⁶⁶ and the substantial fecal iron excretion induced by deferoxamine⁶⁷ were reported. Together, these studies permitted the design of regimens of nightly subcutaneous deferoxamine using portable ambulatory pumps.⁶⁴⁻⁶⁶ Clinical studies important in our understanding of the use and benefits of deferoxamine are outlined in Table 1.

CLINICAL COMPLICATIONS OF IRON OVERLOAD AND THE IMPACT OF IRON-CHELATING THERAPY

The Heart

In the absence of chelating therapy, myocardial disease remains the life-limiting complication of transfusional iron overload. As detailed over 30 years ago, irregularly transfused, unchelated children frequently developed left ventricular hypertrophy and conduction disturbances by late childhood, and ventricular arrhythmias and refractory congestive failure by the mid-teens.⁶⁸ Within the heart, even small amounts of unbound iron may generate reactive harmful oxygen metabolites and toxicity, while both chronic pulmonary hypertension⁶⁹ and myocarditis⁷⁰ may accelerate iron-induced cardiac failure in thalassemia. These observations may explain the variable correlation observed between the severity of myocardial iron deposition and that of cardiac fibrosis.^{71,72}

The Impact of Iron-Chelating Therapy on Cardiac Disease and Survival

The beneficial effects of deferoxamine therapy on survival and cardiac disease in patients with thalassemia were first reported in the early 1980s.^{23,73-80} Over the subsequent de-

Table 1. Important Studies of Deferoxamine Therapy in Thalassemia

Finding	Date	Reference
IV and intramuscular administration promote iron excretion	1962	58, 59
Subcutaneous administration induces iron excretion	1964	60
Intramuscular therapy stabilizes hepatic iron, arrests hepatic fibrosis in transfused patients	1974	61
Supplemental ascorbic acid increases deferoxamine-induced ordinary iron excretion	1974	62, 248
24-h IV infusions calculated to achieve iron balance	1976	62, 63
24-h subcutaneous infusions calculated to achieve iron balance	1976	64, 65
Portable infusion pump used to administer 24-h subcutaneous infusions	1976	64, 65
12-h infusions calculated to achieve iron balance	1978	64
Long-term subcutaneous therapy reduces hepatic iron concentration	1981	98, 99
Significant fecal iron excretion induced by deferoxamine	1982	66
Long-term subcutaneous therapy reduces incidence of cardiac disease in compliant patients	1985	83
Early therapy extends survival in young cohort of patients	1989	23
IV and subcutaneous therapy normalize hepatic iron concentration	1989	102
Regulation therapy started before age 10 years reduces incidence of gonadal dysfunction	1990	137
Long-term therapy extends survival free of glucose intolerance and cardiac disease	1994	91, 92

cade, several studies observing reduction in morbidity and mortality examined periods of follow-up too short to provide definitive conclusions regarding the long-term benefits of deferoxamine on cardiac disease.⁸¹⁻⁹⁰ Only in the present decade did patients who started deferoxamine in early childhood reach an age at which long-term survival could be assessed with greater certainty. Two recent trials, both of over 10 years duration, have demonstrated unequivocally that effective long-term use of deferoxamine in thalassemia major is associated with long-term survival free of the complications of iron overload.^{91,92} Both studies identified the magnitude of the body iron burden as the principal determinant of clinical outcome. One trial used the serum ferritin to evaluate iron loading.⁹¹ Over the period of follow-up, patients with most serum ferritin concentrations less than 2,500 $\mu\text{g/L}$ had an estimated cardiac disease free survival of 91% after 15 years, in contrast to patients in whom most serum ferritin concentrations had exceeded 2,500 $\mu\text{g/L}$, who had an estimated cardiac disease free survival after 15 years of less than 20% (Fig 1). The other trial quantitatively examined the relationship between the total amount of iron administered by transfusion, the cumulative use of deferoxamine and the magnitude of the body iron burden, as assessed by measurements of hepatic iron stores.⁹² Using a threshold for transfused iron and deferoxamine use that is equivalent to a hepatic storage iron of about 80 μmol iron per gram liver, wet weight (about 15 mg iron per gram liver, dry weight),⁹³ patients were classified as having received ineffective or effective chelation therapy. Ineffective chelating-therapy was associated with the greatest risk of clinical complications and early death in patients with thalassemia major; the probability of survival to at least the age of 25 years was only 32% among patients above the threshold. By contrast, effective chelation helped protect against impaired glucose tolerance, diabetes mellitus, cardiac disease, and early death; no deaths had occurred among patients below the threshold.

The Liver

The liver is a major repository of transfused iron. Hepatic parenchymal iron accumulation, demonstrated after only 2 years of transfusion therapy,² may rapidly result in portal

fibrosis in a significant percentage of patients: one center has observed portal fibrosis in a high percentage of biopsies in children under the age of 3 years.⁹⁴ In young adults with thalassemia major, in whom liver disease remains a common cause of death,²³ viral infection^{24,25} and alcohol ingestion⁹⁵ may act synergistically with iron in accelerating the development of liver damage.

The Impact of Iron-Chelating Therapy on Liver Disease

Reports of reduction in liver iron concentration, improvement in laboratory abnormalities of liver function, and arrest of hepatic fibrosis provide evidence for the beneficial effects of subcutaneous deferoxamine on iron loading within the liver.^{61,96-101} High-dose IV deferoxamine has been reported to

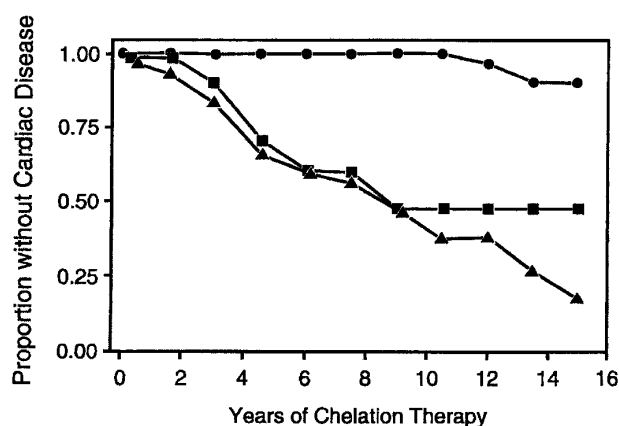

Fig 1. Survival without cardiac disease according to the proportion of serum ferritin measurements greater than 2,500 $\mu\text{g/dL}$. The circles show cardiac disease free survival among patients in whom less than 33% of serum ferritin measurements exceeded 2,500 $\mu\text{g/L}$; squares show survival among patients in whom 33% to 67% of ferritin measurements exceeded 2,500 $\mu\text{g/L}$; and triangles show survival among patients in whom more than 67% of ferritin measurements exceeded 2,500 $\mu\text{g/L}$. (Reprinted by permission of *The New England Journal of Medicine*, Olivieri NF, Nathan DG, MacMillan JH, et al. Volume 331, pp 574-578, 1994. Copyright 1994. *Massachusetts Medical Society*. All rights reserved.)⁹¹

achieve the same benefits in patients with massively elevated hepatic iron concentrations.¹⁰²

Endocrine Function and Growth

The most common endocrine abnormalities in patients with thalassemia in the modern era include hypogonadotropic hypogonadism, growth hormone deficiency, and diabetes mellitus.^{103,104} Variable incidences of hypothyroidism,¹⁰⁵ hypoparathyroidism,¹⁰⁶ and low levels of adrenal androgen secretion with normal glucocorticoid reserve,¹⁰⁷ have been less commonly reported. Although normal rates of prepubertal linear growth may be observed in patients maintained on regular transfusion programs,¹⁰⁸⁻¹¹⁰ poor pubertal growth and impaired sexual maturation have been observed in well-transfused patients.^{107,110-114} Poor pubertal growth has been attributed to iron-induced selective central hypogonadism,^{105,110,115,116} interference of iron with the production of insulin-like growth factor (IGF-1),¹¹⁷⁻¹¹⁹ or both. The role of iron is supported by histologic findings of selective iron deposition in pituitary gonadotropes¹²⁰ and by the reversibility of hypogonadism in primary hemochromatosis with intensive phlebotomy.^{121,122} Poor pubertal growth has also been attributed to several other causes, including impaired growth hormone responses to growth hormone-releasing hormone,¹²³ abnormalities in growth hormone secretion¹²⁴ or in the growth hormone-receptor itself¹²⁵ in the presence of normal growth hormone reserves in most patients¹²⁶⁻¹²⁸; growth may improve with administration of exogenous growth hormone.^{129,130} Hyposecretion of adrenal androgen,^{106,107} delay in pubertal development itself,^{131,132} zinc deficiency,¹³³⁻¹³⁵ and free-hemoglobin-induced inhibition of cartilage growth¹³⁶ have also been implicated in impairment of growth in patients with thalassemia major.

Impact of Iron-Chelating Therapy on Endocrine Function and Growth

The effectiveness of deferoxamine in the prevention of growth failure and gonadal dysfunction was first reported in a cohort of patients regularly treated since mid-childhood, 90% of whom reached normal puberty. In contrast, in a group of patients who had administered a relatively lower total dose of deferoxamine beginning in the early teens, only 38% achieved normal pubertal status. In both cohorts, final height did not differ significantly from mid-parental height.¹³⁷ In parallel, a striking increase in fertility in men and women with thalassemia has been reported over the last decade.¹³⁸ These findings contrast with older,^{107,110,113} and some recent,¹³⁹ studies in which a high incidence of gonadal dysfunction in chelated patients has been reported. While insufficient length or intensity of therapy in some of these studies almost certainly explains the lack of reported benefit of deferoxamine in the preservation of pubertal function, it is disappointing to note that secondary amenorrhea may eventually develop in many thalassaemic women with previous evidence of normal pituitary function.¹³⁹ Intensive deferoxamine administration itself may be associated with impaired linear growth.¹⁴⁰⁻¹⁴⁴

Diabetes mellitus in thalassemia has been attributed to impaired secretion of insulin secondary to chronic pancreatic

iron overload,^{106,145-150} and to insulin resistance¹⁵¹⁻¹⁵⁴ as a consequence of iron deposition within liver¹⁵² or skeletal muscle.¹⁵⁵ Diabetes has also been linked temporally to episodes of acute viral hepatitis in some patients.^{149,150} In most studies there exists a direct relationship between the development of diabetes and the severity and duration of iron overload.^{150,156} Iron-induced free hydroxyl radical-induced islet cell damage, shown to induce diabetes in animals,¹⁵⁷ may also play a role in the development of this complication in iron-loaded patients.

Impact of Iron-Chelating Therapy on Diabetes

Reduction in the risk of diabetes mellitus and glucose intolerance has been reported in patients who used more deferoxamine in relationship to their transfusional iron load, compared to a group who had begun deferoxamine at a more advanced age and had administered therapy less intensively.⁹²

Reversal of Iron-Induced Organ Dysfunction

Evidence that established iron-induced dysfunction of the heart^{78,79,85,87} and liver⁹⁶⁻¹⁰¹ may improve during intensive deferoxamine therapy has been presented in several reports. Even if administration of deferoxamine does not reverse iron-induced cardiac dysfunction altogether, the outlook for patients who develop cardiac disease in the modern era but who thereafter comply with chelating therapy is strikingly improved, compared with the prognosis reported 30 years ago in similar patients.⁶⁸ A recent study reported that iron-induced cardiac disease was fatal in most patients in whom body iron burdens remained high, but that extended survivals were observed in patients who had reduced iron stores, as estimated by serum ferritin concentration, 2 years after the onset of this complication.¹⁵⁸ In patients with true "end-stage" iron-related disease, both cardiac transplantation¹⁵⁹ and combined cardiac and liver transplantation¹⁶⁰ has been successful in extending survival in patients with thalassemia major.

Although pituitary growth hormone reserve has been reported to improve after deferoxamine therapy in adults with acquired transfusional iron overload,⁸⁴ reversal of established pituitary failure has not been reported in thalassemia major. In contrast, improvement in both thyroid function⁷⁵ and glucose intolerance²² has been reported following deferoxamine treatment in this disorder.

Management of Chelation Therapy

Several practical problems are associated with long-term chelation therapy. One of the most important of these is the accurate assessment of body iron burden, essential to the evaluation of the effectiveness of deferoxamine, as well as to that of new chelators entering clinical trials. As well, issues regarding the appropriate age for the initiation of deferoxamine treatment, the maintenance of balance between its effectiveness and toxicity, and the problems of compliance with deferoxamine arise frequently in the management of patients with thalassemia.

Table 2. Assessment of Body Iron Burden in Thalassemia

Test		Comments	Reference
Indirect:			
Serum/plasma ferritin concentration		Most tests widely available Noninvasive Lacks sensitivity and specificity Poorly correlated with hepatic iron concentration in individual patients	162-169
Serum transferrin saturation		Lacks sensitivity	163, 164
Tests of 24-h deferoxamine-induced urinary iron excretion		Less than half of outpatient aliquots collected correctly Ratio of stool:urine iron variable; poorly correlated with hepatic iron concentration	51, 52, 67, 163, 164
Imaging of tissue iron			
Computed tomography:	Liver	Variable correlation with hepatic iron concentration reported	170-174
Magnetic resonance:	Liver	Variable correlations with hepatic iron concentration reported Treatment-induced changes confirmed by liver biopsy	176-191 192
	Heart	Only modality available to image cardiac iron stores; changes observed during chelating therapy are consistent with reduction in cardiac iron	192, 193
	Anterior pituitary	Only modality available to image pituitary iron; signal moderately well correlated with pituitary reserve	196-198
Evaluation of organ function		Most tests lack sensitivity and specificity; may identify established organ dysfunction	199-207
Direct:			
Cardiac iron quantitation: Biopsy		Most tests not widely available Imprecise due to inhomogeneous distribution of cardiac iron	194, 195
Hepatic iron quantitation: Biopsy		Reference method; provides direct assessment of body iron burden, severity of fibrosis and inflammation Safe when performed with ultrasound guidance	161, 208-218 221
Superconducting susceptometry (SQUID)		Noninvasive; excellent correlation with biopsy-determined hepatic iron	209-212

ASSESSMENT OF BODY IRON

Both direct and indirect means for the assessment of body iron are available but no single indicator or combination of indicators is ideal for the evaluation of iron status in all clinical circumstances (Table 2). Measurement of hepatic iron stores provides the most quantitative means of assessing the body iron burden in patients with thalassemia major¹⁶¹ and may be considered the reference method for comparison with other techniques. Data that have accumulated over the past 10 years permit a quantitative approach to the management of iron overload, and provide guidelines for the control of body iron burden in individual patients treated with chelating therapy.

Indirect Assessment

Serum or plasma estimates of body iron burden. The measurement of plasma or serum ferritin is the most commonly used indirect estimate of body iron stores.^{52,162-166} Normally, ferritin concentrations decrease with depletion of storage iron and increase with storage iron accumulation. A maximum glycosylated plasma ferritin concentration of

about 4,000 $\mu\text{g/L}$ may represent the upper physiologic limit of the rate of synthesis¹⁶⁷; higher concentrations are thought to be caused by the release of intracellular ferritin from damaged cells. Interpretation of ferritin values may be complicated by a variety of conditions that alter concentrations independently of changes in body iron burden, including ascorbate deficiency, fever, acute infection, chronic inflammation, acute and chronic hepatic damage, hemolysis, and ineffective erythropoiesis,^{168,169} all of which are common in thalassemia major. In one study of patients with thalassemia major or sickle cell disease, the 95% prediction intervals for hepatic iron concentration, given the plasma ferritin, were so broad as to make determination of plasma ferritin a poor predictor of body stores. As a consequence, reliance on ferritin alone can lead to inaccurate assessment of body iron burden in individual patients (Fig 2). The serum iron, transferrin, transferrin saturation, and transferrin receptor concentration do not quantitatively reflect body iron stores.

Twenty-four r-hour deferoxamine-induced urinary iron excretion. The usefulness of measurement of the amount of chelated iron in the urine induced by a single intramuscular dose or prolonged subcutaneous infusion of deferoxamine¹¹²

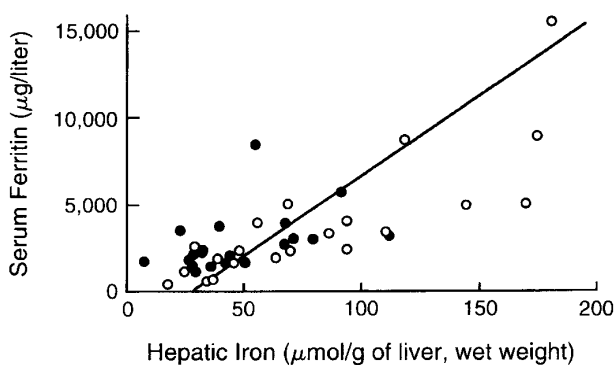

Fig 2. Comparison of hepatic iron and serum ferritin concentrations in patients with thalassemia major. Indirect estimation of body iron load, based on serum ferritin concentration, is compared with the reference method, direct measurement of hepatic iron concentration (by chemical analysis or magnetic-susceptibility studies) in patients with thalassemia major treated with deferiprone. Open circles denote the values determined prior to deferiprone therapy and solid circles those at the time of final analysis after 1 to 5 years of treatment. The diagonal line denotes the simple linear least-squares regression between the two variables. (Reprinted by permission of *The New England Journal of Medicine*, Olivieri NF, Brittenham GM, Matsui D, et al. Volume 332, pp 918-922, 1995. Copyright 1995. Massachusetts Medical Society. All rights reserved.)⁹³

has several limitations in the accurate assessment of body iron burden. Most important is the poor correlation between urinary iron excretion and hepatic iron concentration, in part because the relative amounts of iron excreted into stool and urine vary with the dose of deferoxamine administered, body iron burden, and erythroid activity.⁵¹ Chelator-induced urinary iron excretion is also vulnerable to extraneous influences by infection, inflammation, the activity and effectiveness of erythropoiesis, extramedullary hematopoiesis, liver disease, and ascorbic acid deficiency.

Imaging of tissue iron. Computed tomography,¹⁷⁰⁻¹⁷⁴ nuclear resonance scattering (NRS) from manganese-56,¹⁷⁵ and the most widely used modality, magnetic resonance imaging,¹⁷⁶⁻¹⁹³ have all been used to evaluate tissue iron stores in vitro and in vivo, but none is clinically available for the measurement of hepatic iron concentrations. Biopsy-demonstrated reductions in hepatic iron have been reflected by magnetic resonance imaging (MRI) in individual patients¹⁹² (Fig 3), but correlations between hepatic iron concentrations determined by biopsy and those estimated by magnetic resonance have varied with differences in both equipment and method. Magnetic resonance represents the only imaging method in clinical use with the potential to detect iron within the heart^{189,192,193} (Fig 4). Although imprecision in the quanti-

tation of cardiac iron obtained at biopsy^{194,195} prevents direct correlation with values of cardiac iron estimated by MRI in humans, good correlation between MRI-derived, and biopsy-determined, cardiac iron has been observed in a thalassemic mouse model.¹⁹³ Furthermore, MRI changes consistent with the reduction of cardiac iron (Fig 5) that are paralleled by improvement in cardiac function have been reported in individual patients.¹⁹² Similarly, MRI studies of the iron-loaded anterior pituitary gland^{196,197} have reported variations in pituitary iron that are correlated with pituitary reserve in individual patients with thalassemia.¹⁹⁸ In summary, although many studies show that MRI can reflect the presence of, and changes in, tissue iron in vivo, this method has not been validated as one that provides measurements of tissue iron that are quantitatively equivalent to those determined at tissue biopsy.

Assessment of Organ Function

Cardiac function. Electro- or resting echo-cardiograms may be normal late in the course of iron-induced cardiac disease, and therefore are not sufficiently sensitive for the early detection of iron-induced cardiac dysfunction.¹⁹⁹⁻²⁰³ Decreased left ventricular contractile reserve in clinically asymptomatic patients can be demonstrated with multi-gated exercise cardiac radionuclide angiography²⁰³ or with low-dose dobutamine stimulation²⁰⁴; these modalities may be useful in the diagnosis of early iron-induced cardiac disease. Diastolic dysfunction in asymptomatic individuals²⁰⁴⁻²⁰⁷ has been shown to have prognostic significance for the development of symptomatic iron-induced cardiac disease in some,^{205,206} but not all,⁷⁰ studies.

Anterior pituitary reserve. Measurement of peak serum lutenizing hormone following a bolus of gonadotropin releasing hormone may be useful in the evaluation of pituitary reserve.¹³⁷ In one study, 72% of patients with absent or very mild pituitary iron loading had a normal increase of lutenizing hormone, while only 5% of those with moderate or severe pituitary iron loading had a normal response.¹⁹⁸

Direct Assessment

Measurement of hepatic iron concentration is the most quantitative, specific, and sensitive method for determining the body iron burden in patients with thalassemia major.²⁰⁸ Liver biopsy is the best direct means of assessing iron deposition, permitting chemical measurement of the nonheme (storage) iron concentration and histochemical examination of the pattern of iron accumulation in hepatocytes and Kupfer cells as well as evaluation of the extent of inflammation, fibrosis, and cirrhosis. Magnetic susceptometry using a su-

Fig 6. Hepatic iron concentrations shown are those in normal individuals (approximately 0.6 to 1.2 mg iron per gram liver, dry weight)²⁰⁹; concentrations observed in heterozygotes for hereditary hemochromatosis associated with normal survival free of the complications of iron overload (approximately 3.2 to 7 mg iron per gram liver, dry weight),²¹⁴ designated "optimal" (see text) and considered a goal for transfusion-dependent patients in whom phlebotomy cannot safely decrease body iron burden; concentrations associated with an increased risk of iron-induced complications including hepatic fibrosis and diabetes mellitus (exceeding 7 mg iron per gram liver, dry weight)^{215,217,218}; and concentrations associated with a greatly increased risk for iron-induced cardiac disease and early death (at or exceeding 15 mg iron per gram liver, dry weight).⁹¹ Mean hepatic iron concentrations for patients with thalassemia major studied before the availability of iron-chelating therapy,⁶¹ and those observed in homozygotes and heterozygotes for hereditary hemochromatosis.²¹⁴

Fig 3. Prussian blue stain showing (top figures) hepatic iron in hepatocytes and portal macrophages, before (left) and after (right) 9 months of chelating therapy with the orally active chelating agent deferiprone in a patient with homozygous β thalassemia. Hepatic iron concentration in the sample on left was approximately 16 mg/g dry weight liver tissue; in that on the right hepatic iron concentration was less than 2 mg/g dry weight tissue. Coronal MRI (lower figures) of hepatic iron before (left) and after (right) therapy with the orally active iron chelating agent deferiprone in the same patient. Complete absence of liver signal in the MRI on the left is compatible with significant iron deposition, while improvement in signal intensity after 9 months of therapy (right) indicates that the liver iron content is reduced compared with that of the previous study. (Reprinted with permission.¹⁹²)

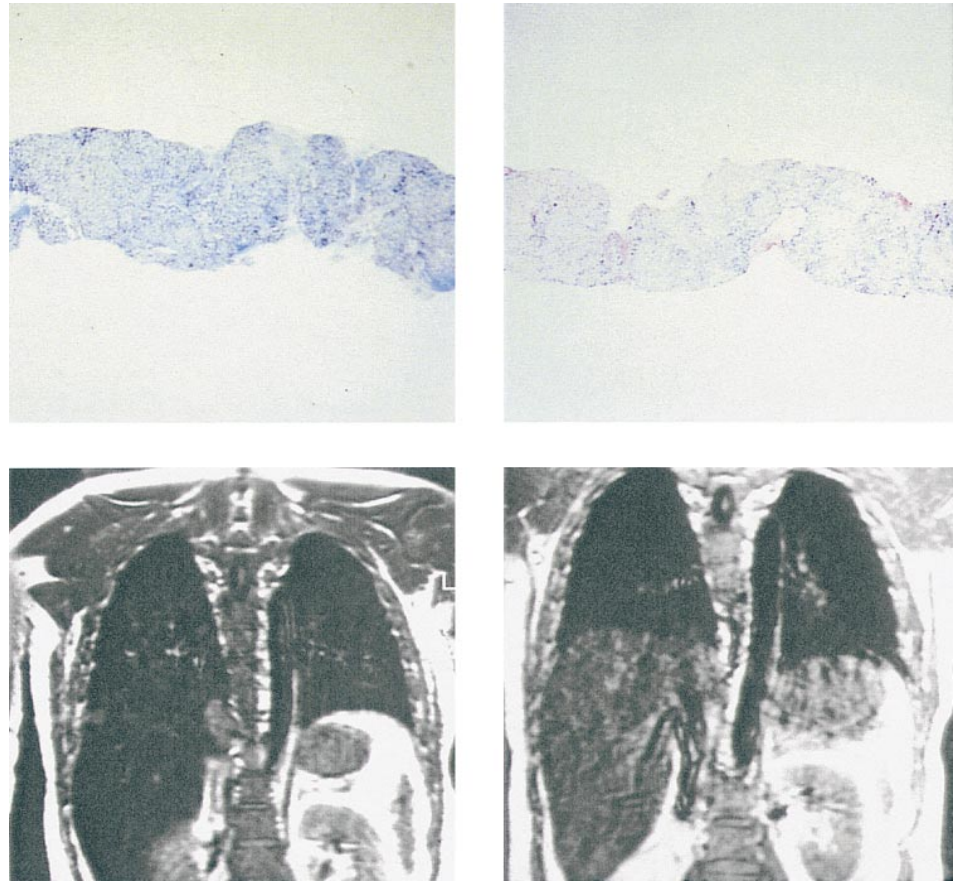

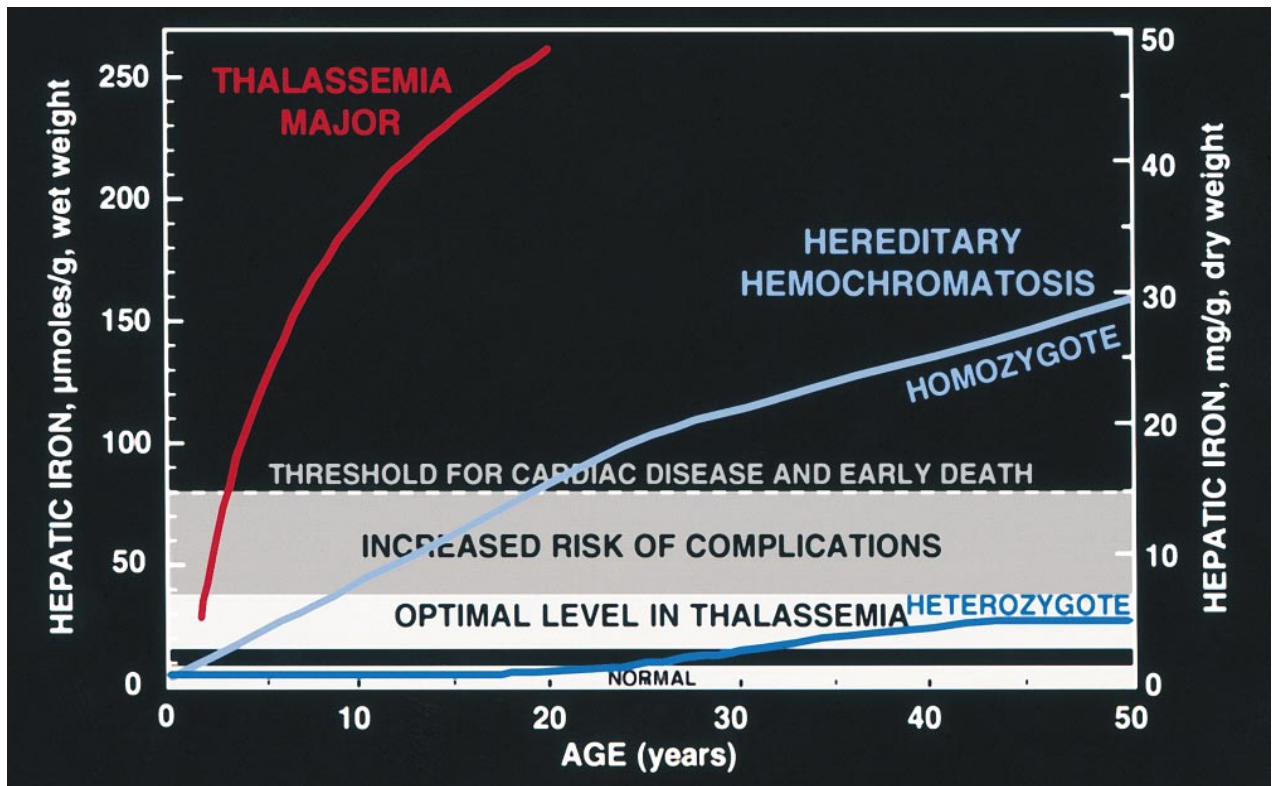

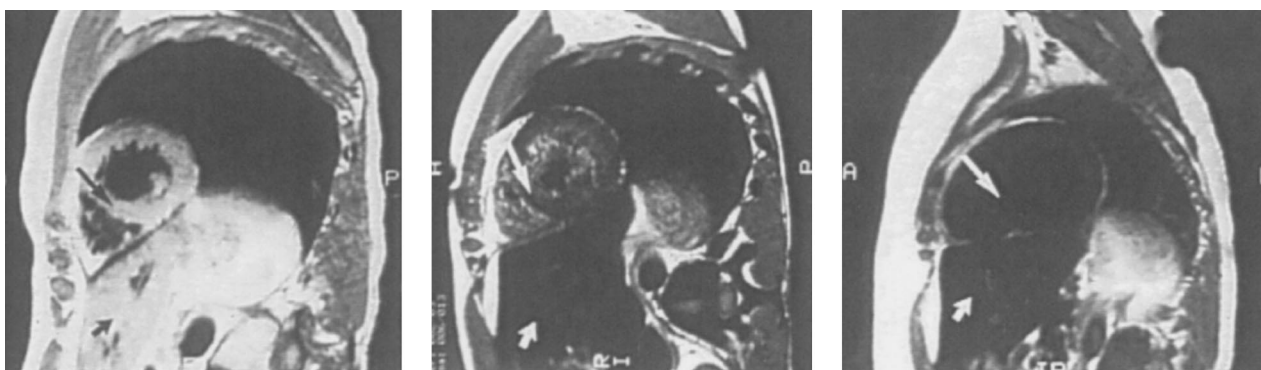

Fig 4. Sagittal MRI of the heart in three patients with homozygous β thalassemia and transfusional iron overload. (A, left) Normal signal from the septum (long arrow) and posterior wall of the heart, consistent with the presence of very mild cardiac iron loading, in a transfused patient regularly compliant with iron chelating therapy. The homogenous signal of the liver, consistent with very mild iron loading in this organ (short arrow), is also seen below the image of the heart. (B, middle): Inhomogeneity of signal from the septum (long arrow) and posterior wall, consistent with moderate iron deposition in a transfused patient erratically compliant with iron chelating therapy. Loss of liver signal (short arrow) is consistent with heavier iron loading in this organ. (C, right): Absence of signal from the septum (arrow), posterior wall and liver (short arrow), compatible with heavy iron deposition in a transfused patient who has been noncompliant with iron chelating therapy over several years.

perconducting quantum interference device (SQUID) magnetometer provides a direct measure of hepatic storage iron that is based on a fundamental physical property of ferritin and hemosiderin.²⁰⁹⁻²¹² Use of the magnetic susceptibility of a tissue to determine the storage iron is much simpler than the use of the resonance behavior produced by the application of the oscillating magnetic fields used in magnetic resonance studies. When body iron stores are increased, the results of noninvasive determinations of magnetic susceptibility and of the chemical analysis of hepatic tissue obtained by biopsy are quantitatively equivalent.²⁰⁹⁻²¹¹ Magnetic susceptometry has been useful in clinical investigation of iron overload but is not generally available, in part because only two sites, one in the United States²⁰⁹ and one in Germany,²¹² have the specialized equipment needed for measurements of hepatic magnetic susceptibility.

OPTIMAL BODY IRON IN PATIENTS WITH THALASSEMIA MAJOR

Because the magnitude of the body iron burden seems to be the principal determinant of clinical outcome,⁹¹⁻⁹³ the

prime goal of iron-chelating therapy in patients with thalassemia major is the control of body iron. The optimal body iron should minimize both the risk of adverse effects from the iron-chelating agent and the risk of complications from iron overload. With stable transfusion requirements and in the absence of other confounding factors, the lower the level of body iron desired, the higher the dose of iron chelator needed. As detailed below, with many of the adverse reactions encountered with deferoxamine, the higher the dose, the greater the risk of adverse reactions. As a consequence, therapy to maintain a normal body iron, corresponding to a hepatic iron of about 1 to 9 μmol iron per gram liver, wet weight (about 0.2 to 1.6 mg iron per gram liver, dry weight)²⁰⁹ might abate the likelihood of complications of iron overload but greatly increase the probability of dose-related drug toxicity. At the opposite extreme, with high body iron burdens corresponding to hepatic iron concentrations greater than 80 μmol iron per gram liver, wet weight (about 15 mg iron per gram liver, dry weight),^{92,93} deferoxamine toxicity is rare but the risk of cardiac disease and early death is greatly increased.

In the absence of prospective clinical trials in patients

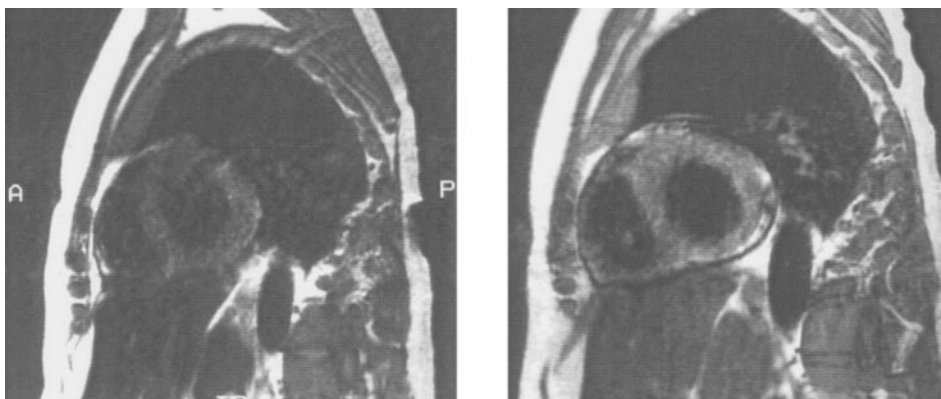

Fig 5. Sagittal MRI of cardiac iron before (left) and after (right) therapy with the orally active iron chelating agent deferiprone in the same patient with homozygous β thalassemia whose liver histology and hepatic MRI are shown in Fig 3. Inhomogeneity of cardiac signal in the MRI on the left is compatible with significant iron deposition, while improvement in signal intensity after nine months of chelating therapy indicates that the cardiac iron content is reduced compared with that of the previous study. (Reprinted with permission.¹⁹²)

with thalassemia major adequate for the evaluation of life-long therapy, guidance about the risk of complications associated with lower levels of body iron may be derived from the clinical experience with hereditary hemochromatosis. In this autosomal recessive disorder, the iron overload is the result of an abnormality affecting the regulation of iron absorption that produces an inappropriate increase in iron uptake, with homozygotes developing a chronic progressive increase in body iron stores.⁵² A candidate gene for this disorder has been recently identified.²¹³ Minor iron loading develops in about one quarter of those heterozygous for hereditary hemochromatosis, but body iron stores in these individuals do not seem to increase beyond about two to four times the upper limit of normal.²¹⁴ Body iron loads of the magnitude found in heterozygotes for hereditary hemochromatosis have no apparent ill effects and are associated with a normal life expectancy.²¹⁴ By contrast, homozygotes who develop greater iron burdens have an increased risk of cardiac disease, hepatic fibrosis, diabetes mellitus, endocrine abnormalities, and other complications of iron overload. Just as for transfusional iron overload, in the iron overload of hereditary hemochromatosis, the greater the body iron excess, the higher the risk of adverse consequences.²¹⁵⁻²¹⁸ The toxic manifestations of iron overload depend not only on the amount of excess iron but also on (1) the rate of iron accumulation, (2) the duration of exposure to increased iron, (3) the partition of the iron burden between relatively benign sites in the macrophage and more hazardous deposits in parenchymal cells, (4) ascorbate status, which helps determine the allocation of iron between macrophage and parenchymal cells, (5) the extent of internal redistribution of iron between macrophage and parenchymal sites, and (6) non-iron-related factors, such as alcohol and viral hepatitis.⁵² Nonetheless, the considerations above would suggest that a conservative goal for iron chelation therapy in patients with thalassemia major is to maintain an "optimal" body iron corresponding to hepatic storage iron concentrations of about 18 to 38 μmol iron per gram liver, wet weight (about 3.2 to 7 mg iron per gram liver, dry weight), in the range found in heterozygotes for hereditary hemochromatosis. The risks of deferoxamine toxicity associated with regimens to maintain body iron within this range are likely minor (see below) but are almost certainly increased at lower body iron burdens. Patients with higher body iron burdens, up to about 80 μmol iron per gram liver, wet weight (about 15 mg iron per gram liver, dry weight) are considered to be at an increased risk of hepatic fibrosis, diabetes mellitus, and other complications and need more intensive iron chelation therapy. Patients with still higher body iron burdens are recognized as having a greatly increased risk of cardiac disease and early death and are candidates for continuous IV ambulatory deferoxamine²¹⁹ or other special programs of management.¹⁰² These ranges are shown graphically in Fig 6 and suggestions for management are summarized in Table 3.

If measurement of the hepatic iron concentration is not feasible, serum ferritin concentrations provide an alternative but less reliable means of determining if the body iron is in a optimal range (Fig 2). As noted above, a serum ferritin concentration of about 2,500 $\mu\text{g/L}$ may be used as a threshold value to identify patients at an increased risk of cardiac

disease and early death.⁹¹ Patients with most serum ferritin concentrations in excess of 2,500 $\mu\text{g/L}$ had an estimated cardiac disease free survival after 15 years of less than 20% (Fig 1). The serum ferritin concentrations corresponding to the optimal range for hepatic iron shown in Fig 6 are less clearly defined. Preliminary analysis of studies of a large number of adults with thalassemia major over more than 15 years of deferoxamine therapy found that very rigorous control of body iron burden—as estimated by maintenance of serum ferritin concentrations under 1,000 $\mu\text{g/L}$ —was associated with a very low incidence of iron-induced complications. Iron-related morbidity increased strikingly with even slightly less effective iron-chelating therapy.²²⁰

INITIATION OF CHELATING THERAPY

Uncertainties as to the optimal age for the start of chelation therapy continue to exist. Reports of abnormal linear growth and metaphyseal dysplasia observed in children treated with deferoxamine before the age of 3 years¹⁴¹⁻¹⁴⁴ have prompted recommendations for later therapy.¹⁴¹ In parallel, ultrastructural observations of liver biopsy specimens in transfused patients with thalassemia, including a unique study of three infants whose biopsies at this early age, have revealed moderate to severe iron overload.⁹⁴ Furthermore, elevated hepatic iron concentrations associated with hepatic fibrosis, not uniformly evident by determinations of serum ferritin or laboratory abnormalities of liver function, have been observed in transfused thalassaemic children less than 3 years of age.^{221,222} These data suggest that that some modified program of chelating therapy is likely indicated before this age (below and Table 3).

How can one identify the patient for whom iron chelation therapy should be initiated? Because of the imprecision of indirect measurements, we recommend that initiation of therapy be based on hepatic iron concentration obtained after 1 year of regular transfusions. Liver biopsy under ultrasound guidance is a safe procedure in children, with a complication rate of 0 in patients aged less than 5 years in a series of 1,184 biopsies performed before marrow transplantation for thalassemia.²²¹ Although this must be viewed as an estimate with certain confidence limits, a similar experience has been observed from two other centers, including our own, with large numbers of patients regularly undergoing liver biopsies under ultrasound guidance²²³ (and Olivieri N.F., unpublished data, November 1996).

Few guidelines exist with respect to the initiation of iron-chelating therapy. In practice, the approach of most clinicians is to determine the serum ferritin concentration after a period of regular transfusions and, based on the value of this parameter, to begin a regimen of nightly subcutaneous deferoxamine therapy. As emphasized above, reliance on serum ferritin measurements alone can lead to inaccurate assessment of body iron burden in individual patients.¹⁶⁵ Therefore, we recommend that all children with thalassemia major undergo determination of liver iron concentration after 1 year of regular transfusions. The value of hepatic iron that should prompt therapy is in the range of the same concentrations which should be ideally maintained during chronic iron-chelating therapy, as discussed above.

If liver biopsy is not available at the start of therapy,

Table 3. Management of Iron Chelating Therapy in Thalassemia

Timepoint	Assessment	Comment	Results	Treatment Recommendations
At start of therapy	Liver biopsy under U/S guidance with quantitative liver iron, histology, PCR for hepatitis C RNA	Should be obtained after approximately 1 yr of regular transfusion	HIC < 3.2 mg/g dry weight	Defer chelation; reassess HIC in 6 mo
			HIC ≥ 3.2 mg/g dry weight	Initiate DFO at 25 mg/kg/night × 5 nights/wk
	Radiographs of cartilage in wrists, knees, thoracolumbosacral spine; bone age	Should be reviewed by pediatric radiologist and endocrinologist with previous experience in toxicity of DFO		
	Standing and sitting heights			
	Serum ferritin, Fe, and TIBC			
	Serum ALT			
	Hepatitis screen			
	WBC ascorbate concentration			If WBC ascorbate low, administer vitamin C PO 100 mg/night during DFO infusion
Yearly, before age 5 yr	Liver Bx under U/S guidance; assessments as above		HIC < 3.2 mg/g dry weight	Discontinue DFO; reassess HIC in 6 mo
			HIC ≥ 3.2 but < 7 mg/g dry weight	Continue DFO at 25 mg/kg/night × 5 nights/wk
			HIC ≥ 7 mg/g dry weight	Increase DFO to 35 mg/kg/night × 6-7 nights/wk
	Radiographs as above	Same as above	If severe spinal or metaphyseal changes present, reduce DFO to 25 mg/kg/night × 4 nights/wk even if HIC ≥ 7 mg/g dry weight. Reassess in 6 mo	
	Standing and sitting heights			
	Serum ferritin, serum iron, and TIBC			
	Serum ALT			
	Hepatitis screen			
	WBC ascorbate concentration			If WBC ascorbate low, administer vitamin C PO 100 mg/night during DFO infusion
Q18 mo, from age 5-10 yr	Liver Bx under U/S guidance with quantitative HIC, histology, PCR for hepatitis C RNA		HIC < 3.2 mg/g dry weight	Discontinue DFO; reassess HIC in 6 mo
			HIC ≥ 3.2 but < 7 mg/g dry weight	Maintain DFO at 40 mg/kg/night × 5 nights/wk
			HIC ≥ 7 but < 15 mg/g dry weight	Maintain DFO at 40 mg/kg/night × 6-7 nights/wk
			HIC ≥ 15 mg/g dry weight	Maintain DFO at 40-50 mg/kg/night × 7 nights/wk
	Radiographs as above	Same as above	If abnormal, reassess HIC promptly	Titrate DFO as above
	Standing and sitting heights			
	Serum ferritin, Fe, and TIBC			
	Serum ALT			
	Hepatitis screen			
	WBC ascorbate concentration			If WBC ascorbate low, administer vitamin C PO 100 mg/night during DFO infusion

(Continued on following page)

Table 3 (Cont'd). Management of Iron Chelating Therapy in Thalassemia

Timepoint	Assessment	Comment	Results	Treatment Recommendations
Q18 mo, after 10 yr	Liver Bx under U/S guidance; assessments as above		HIC < 3.2 mg/g dry weight	Discontinue DFO; reassess HIC in 6 mo
			HIC ≥ 3.2 but < 7 mg/g dry weight	Maintain DFO at 40 mg/kg/night × 5 nights/wk
			HIC ≥ 7 but < 15 mg/g dry weight	Maintain DFO at 40 mg/kg/night × 6-7 nights/wk
			HIC ≥ 15 mg/g dry weight	Maintain DFO at 50 mg/kg/night × 7 nights/wk
	Radiographs as above Standing and sitting heights Serum ferritin, Fe, and TIBC Serum ALT Hepatitis screen WBC ascorbate concentration	Same as above	If abnormal, reassess HIC promptly	Titrate DFO as above If WBC ascorbate low, administer vitamin C PO 100 mg/night during DFO infusion

Abbreviations: PCR, polymerase chain reaction; WBC, white blood cell; PO, orally; Q, every; HIC, hepatic iron concentration; DFO, deferoxamine; U/S, ultrasound; TIBC, total iron binding capacity; ALT, alanine aminotransferase; BX, biopsy.

therapy with subcutaneous deferoxamine, not exceeding 25 to 35 mg deferoxamine per kilogram body weight/24 hours in young children, should be initiated after approximately 1 year of regular transfusions. The basis for this recommendation, and a titration scheme that has provided ideal chelating efficacy while attempting to circumvent drug toxicity, is detailed below and in Table 4.

BALANCE BETWEEN EFFECTIVENESS AND TOXICITY OF DEFEROXAMINE

It has been recognized that most toxic effects of deferoxamine have been observed in patients during administration of doses exceeding 50 mg per kilogram body weight, or smaller doses in the presence of very modestly elevated

Table 4. Monitoring of Deferoxamine-Related Toxicity

Toxicity	Investigations	Frequency	Alteration in Therapy
(1) High frequency sensorineural hearing loss	Audiogram	Yearly; if patient symptomatic, immediate reassessment	Interrupt DFO immediately; directly assess body iron burden; discontinue DFO × 6 mo if HIC 3.2-7 mg/g dry weight tissue; repeat audiogram Q3 mo until normal or stable; adjust DFO to HIC as per Table 3
(2) Retinal abnormalities	Retinal examination	Yearly; if patient symptomatic, immediate reassessment	Interrupt DFO immediately; directly assess body iron burden; discontinue DFO × 6 mo if HIC 3.2-7 mg/g dry weight tissue; review Q3 mo until normal or stable; adjust DFO to HIC as per Table 3
(3) Metaphyseal and spinal abnormalities	X-rays of wrists, knees, thoraco-lumbar-sacral spine; bone age of wrist	Yearly	Reduce DFO to 25 mg/kg/d × 4/wk; directly assess body iron burden; discontinue DFO × 6 mo if HIC ≥ 3 mg/g dry weight tissue; Reassess HIC after 6 mo; adjust DFO to HIC as per Table 3
(4) Decline in height velocity and/or sitting height	Determination of sitting and standing heights	Twice yearly	As in (3) above; Regular (6-monthly) assessment by pediatric endocrinologist

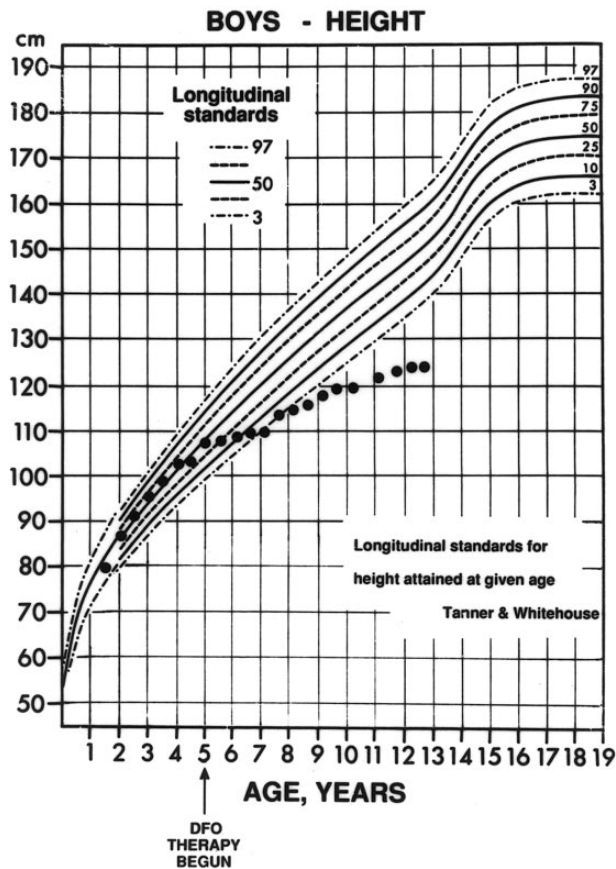

Fig 7. Decline in height percentile observed in a child with thalassemia major. The patient began therapy at age 4 years, 11 months (arrow) with nightly subcutaneous deferoxamine (initial dose, 11 mg deferoxamine per kilogram per day; mean dose over the first 3 years of therapy, 55 ± 17 mg/kg/d). This patient had normal radiographs before the start of deferoxamine (see Fig 8A) but subsequently developed marked growth failure with a dramatic decline in height percentile, from the 37th percentile for age 6 months before initiation of deferoxamine, to less than the 3rd percentile 36 months later. (Reprinted with permission.¹⁴⁴)

body iron burdens.²²⁴ The observation that the toxicity of deferoxamine is enhanced as the serum ferritin concentration declines, and deferoxamine dose increases, is supported by most analyses of this complication.^{141,142,224-226} As emphasized above, attempts to maintain normal hepatic iron concentrations with deferoxamine in patients with thalassemia major may be associated with increased deferoxamine toxicity.

Adverse effects associated with deferoxamine include ocular and auditory abnormalities,^{225,227-235} sensorimotor neurotoxicity,²³⁶ changes in renal function,^{237,238} and pulmonary toxicity.^{239,240} A toxic manifestation of deferoxamine therapy of great concern in young children is failure of linear growth (Fig 7), associated with evidence of cartilagenous dysplasia of the long bones (Fig 8) and spine (Fig 9).^{141,142,241-247} Over the past 3 years, it has been recognized that short stature, primarily related to disproportionate truncal growth and loss of sitting height in thalassemic children,^{141,142} may be due to the effect of deferoxamine on spinal cartilage.²⁴⁴⁻²⁴⁶ At the

same time, the findings of iron overload and hepatic damage in young transfused children outlined above have prompted our recommendations of the use of deferoxamine early in life, using reduced doses as a balance between risk and benefit. This practice is supported by studies of children who have received low-dose deferoxamine (15 to 35 mg/kg/night) since the age of 3 years, all of whom had normal sitting heights, standing heights, and normal spinal x-rays. By contrast, in a second cohort of children in which deferoxamine, administered at standard doses (50 mg/kg) from an equally early age had induced a comparable reduction in body iron burden, mean sitting height was markedly abnormal and significant x-ray abnormalities were observed.²⁴⁶ These data suggest that abnormal linear growth may be a direct toxic effect of prolonged administration of higher doses of deferoxamine, unrelated to changes in body iron. Because improvement in linear growth of patients with spinal abnormalities has not been observed even with reduction of deferoxamine dose, it would appear important to prevent this toxicity.

In summary, deferoxamine-induced toxicity can be avoided by regular, direct assessment of body iron burden with regular evaluation of the hepatic iron concentration. If hepatic iron concentration is not regularly assessed, a "toxicity" index, defined as the mean daily dose of deferoxamine (mg/kg) divided by the serum ferritin concentration ($\mu\text{g/L}$) should be calculated for each patient every 6 months, and should not exceed 0.025.²²⁶ We recommend that doses of deferoxamine not exceed 50 mg/kg/d. Although higher doses have been used in an attempt to "rescue" patients with severe iron-related organ failure, such attempts have not infrequently been associated with deferoxamine toxicity, including permanent hearing loss and fatal pulmonary toxicity.^{225,240} Hence, it is difficult to justify the use of higher doses, especially because very few centers now administer deferoxamine to patients in whom the body iron burden has been determined precisely using the hepatic iron concentration, rather than estimated using the serum ferritin concentration. Regular evaluation of deferoxamine toxicity (Table 4) is strongly recommended in all patients maintained on any dose of deferoxamine.

Ascorbate supplementation. The dilemma of ascorbate supplementation has been thoroughly reviewed.³⁰ Low ascorbic acid levels have been found in iron-loaded thalassemic patients²⁴⁸⁻²⁵⁰ in whom ascorbate supplementation results in a marked improvement in deferoxamine-induced iron excretion²⁵¹ by expansion of the chelatable iron pool to which deferoxamine has access.²⁴⁸⁻²⁵³ In parallel, ascorbate-induced expansion of this pool may enhance free radical formation, and aggravate the toxicity of iron in vivo.²⁵⁴⁻²⁵⁷ Although routine ascorbate supplementation has been therefore discouraged in patients with thalassemia,²² observation of loss of sustained efficacy of deferoxamine in an unsupplemented patient should prompt determination of tissue ascorbate concentrations. If these are reduced, 100 mg ascorbic acid per day should be administered. If possible, patients should administer ascorbic acid approximately 30 minutes to 1 hour after the start of an infusion of deferoxamine, only on days during which deferoxamine is administered. The toxicity of ascorbate supplementation during therapy with other chelating agents is presently unknown.



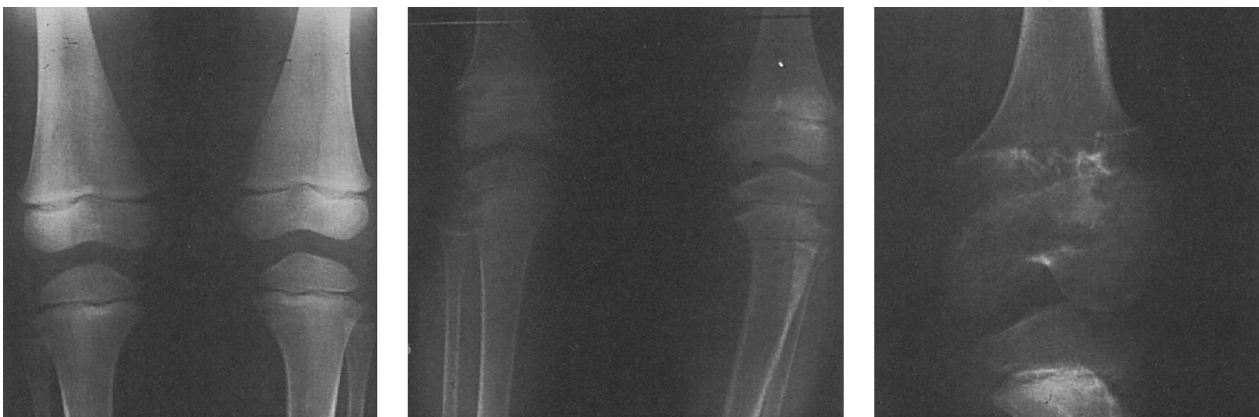

Fig 8. Radiographs of the femoral and tibial metaphyses of a child treated with deferoxamine therapy. Shown are the metaphyses prior to initiation of nightly subcutaneous deferoxamine (Fig 7A); 3 years after initiation of deferoxamine therapy (Fig 7B); and 6 years after initiation of deferoxamine therapy (Fig 7C). Radiographs show evidence of progressive widening and irregularity of the unossified metaphyseal matrix, which has irregular sclerotic margins. Similar processes in the proximal tibial metaphyses produced both varus and valgus deformities requiring bracing and osteotomy. (Reprinted with permission.¹⁴⁴)

COMPLIANCE WITH DEFEROXAMINE AND ALTERNATIVES TO SUBCUTANEOUS INFUSIONS

The most common difficulty associated with long-term therapy with subcutaneous deferoxamine is erratic compliance with therapy, which may decline as supervision of this regimen becomes increasingly the responsibility of the patient; objectively monitored compliance with deferoxamine is less than 70% in many older patients.²⁵⁸ Compliance with deferoxamine may be improved with intensive social and psychological support.^{259,260}

IV deferoxamine. Regimens of IV ambulatory deferoxamine administered through implantable venous access ports

reduce the local pain and irritation of subcutaneous infusions, and are associated with rapid reduction of body iron burden.¹⁰² Regimens of continuous IV ambulatory deferoxamine in which the infusion site is changed weekly by medical personnel require infusion site care and a weekly clinic visit, but remove the need for nightly self-administration and improve patient compliance.²¹⁹

Bolus injections of subcutaneous deferoxamine. Very recently, studies of iron-loaded nonthalassemic¹⁹¹ and thalassemic patients²⁶¹ patients have reported that deferoxamine administered by twice daily subcutaneous injections may be as effective as the same dose administered by subcutaneous

Fig 9. Lateral view of the thoracic spine in an 11-year, 9-month-old girl with thalassemia major treated with intensive deferoxamine throughout childhood. The spine shows decreased vertebral height with intervertebral disc calcification, flattening and lengthening and anterior tapering of the vertebrae, wedging and moderate kyphosis in this region. Detailed inset shows a bone-within-bone appearance, demarcating a zone of pronounced calcification. (Reprinted by permission from *Pediatric Radiology*, Spinal deformities in deferoxamine-treated beta-thalassemia major patients, Hartkamp MJ, Babyn PS, Olivieri NF, Volume 23, pp 525-528, Figure 2, 1993, Copyright Springer-Verlag GmbH & Co, KG. 1993.)²⁴⁴



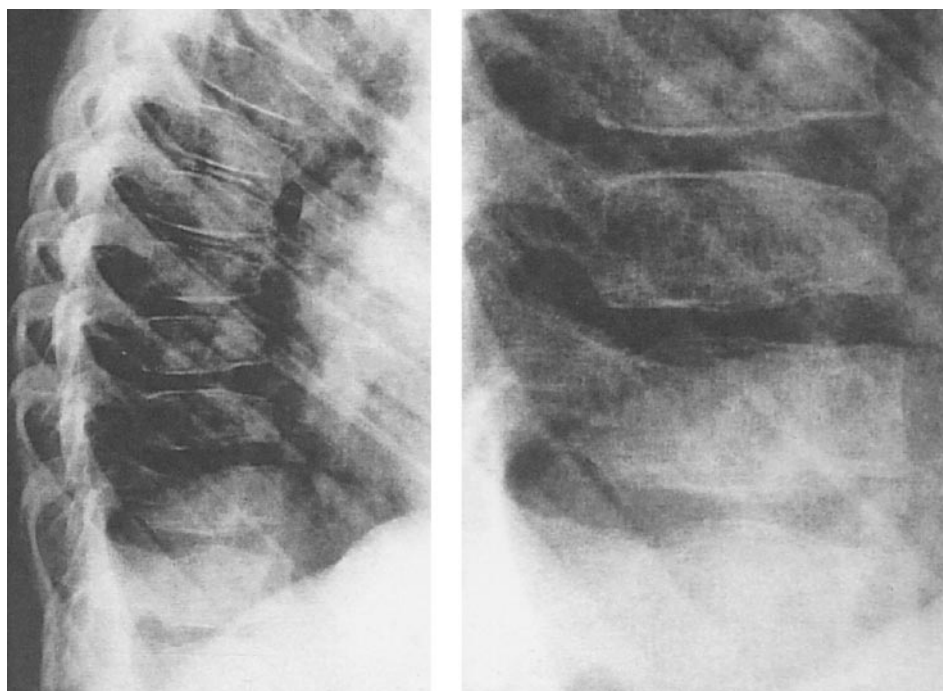

infusion. Although bolus injections were administered in early clinical studies of deferoxamine, these reports represent the first attempts to evaluate the response to subcutaneous bolus injections, rather than infusions, of deferoxamine. If these early observations are confirmed, such a regimen may provide an alternative to prolonged infusions and freedom from infusion pumps.

Other forms of deferoxamine: Hydroxyethyl starch deferoxamine (HES-deferoxamine). Chemical attachment of deferoxamine to a hydroxyethyl starch polymer creates a high-molecular-weight chelator with affinity for iron identical to, but a vascular half-life 10 to 30 times longer than, that of standard deferoxamine.^{262,263} During a 4-hour IV infusion of HES-deferoxamine at doses equivalent to approximately 80 mg deferoxamine per kilogram body weight, no serious adverse clinical effects were observed in normal subjects.²⁶⁴ The efficacy and safety of a single infusion of this compound has now been assessed in a rising single dose study of eight iron-loaded patients.²⁶⁵ In patients with thalassemia major, approximately 50 or 85 mg of HES-deferoxamine per kilogram body weight induced urinary iron excretion equal to that achieved during a mean of 3 days of subcutaneous deferoxamine, with one patient excreting as much urinary iron after a single infusion of HES-deferoxamine as was achieved during 7 days of subcutaneous deferoxamine. A single infusion of HES-deferoxamine reduced nontransferrin-bound iron to zero or very low concentrations for 12 to 96 hours after infusion; nontransferrin-bound iron increased at the time point at which circulating chelator concentration began to decrease below the total plasma iron concentration. In one patient, urticaria prompted drug discontinuation; subsequent skin testing showed no allergy to starch, deferoxamine, or HES-deferoxamine. The efficacy and lack of toxicity of HES-deferoxamine in this single dose study in iron-loaded patients suggest that, if efficacy can be modified so that iron excretion after one infusion achieves that during 1 week of subcutaneous deferoxamine, this new compound might play a useful role in long-term reduction of body iron burden in selected patients with iron overload.

Other Indications for Chelating Therapy

Thalassemia "intermedia." Iron loading secondary to increased gastrointestinal iron absorption in patients with thalassemia "intermedia" is less accelerated than that of transfusional iron overload in thalassemia major.^{266,267} Striking elevations of hepatic iron concentration, in parallel with modestly elevated levels of serum ferritin, have been observed in adult patients with thalassemia intermedia²⁶⁸; therefore, direct determination of body iron burden is indicated in any patient with thalassemia intermedia and an elevated serum ferritin concentration. Chelating therapy should be initiated if the hepatic iron concentration exceeds 7 mg per gram dry weight liver tissue, and hepatic iron concentration should be assessed at frequent intervals during therapy. As detailed below, the orally active iron-chelating agent deferiprone has been shown to be rapidly effective in reducing body iron stores in thalassemia intermedia.¹⁹²

Chelation therapy after BM transplantation (BMT) for thalassemia. Successful allogeneic BMT in thalassemia liberates patients from chronic transfusions²⁶⁹ but does not

eliminate the necessity for iron-chelating therapy in all patients. Timely reduction of hepatic iron concentration is observed only in younger patients with low pretransplantation body iron burdens; parenchymal hepatic iron overload persists, up to 6 years after marrow transplantation, in most patients who do not receive posttransplant deferoxamine treatment.²⁷⁰ Short-term deferoxamine is safe and effective in the reduction of tissue iron in the "ex-thalassemic" patient,²⁷¹ and should be initiated 1 year after successful marrow transplantation if the hepatic iron concentration exceeds 7 mg iron/gram liver tissue, dry weight, at that time.

Orally active iron chelators. The expense and inconvenience of deferoxamine has mandated a 20-year search for an orally active iron chelator, four of which have reached clinical trials in the past decade. The compounds N,N'-bis(2-hydroxybenzoyl) ethylenediamine N,N'-diacetic acid (HBED), the aryl hydrazone pyridoxal isonicotinoyl hydrazone (PIH), and the di-ethyl hydroxypyridinone CP94, have all been evaluated in short-term trials over the last 5 years,²⁷²⁻²⁷⁴ but are not under clinical development at this time. The orally active iron-chelating agent most extensively evaluated to date is 1,2-dimethyl-3-hydroxypyridin-4-one (deferiprone; L1), one of the 3-hydroxypyridin-4-one bidentate iron chelators patented in 1982 as an alternative to deferoxamine for the treatment of chronic iron overload.²⁷⁵ Deferiprone, a neutral molecule, forms a neutral 3:1 chelator:ferric iron complex at pH 7.4. The drug may mobilize iron from ferritin, hemosiderin, lactoferrin, and diferric transferrin.^{276,277} Animal studies have reported variable efficacy in rodents and rabbits,²⁷⁸⁻²⁸⁴ and efficiency of chelation apparently insufficient to maintain negative iron balance in iron-loaded primates.²⁸⁵ In transfused patients with thalassemia major, 75 mg of deferiprone per kilogram body weight induces urinary iron excretion approximately equivalent to that achieved with 30 to 40 mg of deferoxamine per kilogram,²⁸⁶⁻²⁸⁸ sufficient to induce net negative iron balance in many patients with thalassemia major. Because fecal iron excretion induced by deferiprone is much less than that by deferoxamine,^{286,289} the short-term efficacy of deferiprone is unquestionably inferior to that of deferoxamine.

Effectiveness of deferiprone in long-term trials of thalassemia. Although the earliest studies reported no sustained decrease in serum ferritin concentration over 1 to 15 months of deferiprone therapy,²⁹⁰⁻²⁹³ two trials subsequently reported statistically significant reductions in mean serum ferritin concentration in patients with thalassemia major, with the most substantial decreases observed in those whose prestudy ferritin concentrations exceeded 5,000 $\mu\text{g/L}$, and in whom treatment had been administered for at least 18 months.^{294,295} A recent study demonstrated that, over the short term, deferiprone may reduce or maintain the serum ferritin concentration to levels associated with cardiac disease free survival in deferoxamine-treated patients,⁹³ using criteria derived from a prospective trial in deferoxamine-treated patients.⁹¹ As noted above, reliance on serum ferritin concentrations alone may lead to inaccurate assessment of body iron burden in individual patients, and direct assessment of changes in tissue iron is particularly crucial in the evaluation of any new chelator. These studies of serum ferritin supported, but did not establish, the efficacy of deferiprone in the reduction of body iron burden.

Reduction in hepatic iron stores during deferiprone therapy was first shown in a patient with thalassemia "intermedia,"¹⁹² followed by a study reporting deferiprone-induced reduction in hepatic iron concentration in patients with thalassemia major.⁹³ This study demonstrated that deferiprone was able, over a mean of 3 years of therapy, to reduce or maintain hepatic storage iron at concentrations associated with prolonged survival free of the clinical complications of iron overload, using the criteria derived from a prospective trial in deferoxamine-treated patients of 80 μmol of iron per gram liver, wet weight (15 mg of iron per gram liver, dry weight).⁹² Overall, the mean hepatic iron concentration of this cohort declined over a mean period of 3 years. These patients constitute the only group worldwide to receive long-term deferiprone therapy in conjunction with repeated measurements of hepatic iron concentration. This trial was terminated by its sponsor, Apotex Pharmaceuticals (Weston, Ontario, Canada) in May 1996.

Relative effectiveness of deferiprone and deferoxamine. The relative effectiveness and safety of, and compliance with, deferiprone and deferoxamine were being compared in a prospective randomized trial begun in Canada in 1993.²⁵⁸ Patients stratified for hepatic iron concentration had been randomized to receive 75 mg deferiprone per kilogram per day, or 50 mg subcutaneous deferoxamine per kilogram per night. This trial was intended to provide information about the relative long-term effectiveness of deferiprone and deferoxamine, but was also terminated prematurely by Apotex Pharmaceuticals in May 1996.

Toxicity of Deferiprone

Animal studies. As detailed previously,²⁸⁸ deferiprone did not receive full formal toxicologic evaluation before being given to humans; permission to administer the drug in early studies in the United Kingdom, India, Europe, and Canada was granted on the basis of limited toxicity studies in rodents. Acute toxicity studies have estimated an LD50 of 1,000 mg/kg in mice,²⁷⁸ and one of approximately 650 mg/kg in rats.²⁹⁶ Subacute toxicity studies in non-iron-loaded animals reported anemia, leukopenia, and thrombocytopenia in mice,^{278,283} anemia and leukopenia in rats,²⁹⁷ and death in dogs²⁹⁸ at doses 2- and 10-fold times those administered to iron-loaded humans. Adrenal hypertrophy, gonadal and thymic atrophy, bone marrow atrophy and pancytopenia, growth retardation, and embryotoxicity have also been reported in animals.²⁹⁹

Human trials. The most common adverse effect associated with administration of deferiprone has been arthralgias, primarily of the large joints,^{294,295,300} the etiology of which remains elusive. The most serious adverse effect associated with the administration of deferiprone has been severe neutropenia or agranulocytosis, first reported in 1989.³⁰¹ To date, this complication has been reported in 13 patients, of whom 10 have thalassemia major,³⁰¹⁻³⁰⁵ as early as 6 weeks and up to 21 months after the initiation of deferiprone. No deaths have been reported as a result of this adverse effect. In five patients in whom rechallenge with deferiprone has been attempted after white blood cell counts returned to normal, a second decrease in neutrophil count has been observed.³⁰⁵ The mechanism of deferiprone-induced neutropenia is un-

known. Although studies in animals and early reports in humans suggested that this effect might be related to administration of high doses of deferiprone, at least 7 patients have developed agranulocytosis during administration of the standard daily dose of 75 mg deferiprone per kilogram body weight; this adverse effect thus appears not to be dose-dependent, but idiosyncratic and unpredictable. A large trial of deferiprone in Italy and the United States is expected to provide an estimate of the incidence of this serious adverse effect, which is likely to limit the widespread use of deferiprone therapy.

Concerns regarding the adverse effects of deferiprone on immunologic function were raised in a case report describing fatal "systemic lupus erythematosus" in a patient receiving deferiprone in India,^{306,307} in studies reporting inhibition of human lymphocyte proliferation by deferiprone *in vitro*,³⁰⁸ and in studies describing thymic atrophy in rats.²⁹⁹ The significance of these reports remains unclear. The data from the case reports do not indicate a definite causal relationship between the symptom complex and treatment with deferiprone. Although deaths related to infection in deferiprone-treated patients in India have been attributed to immune dysfunction,³⁰⁹ these deaths were considered by the physicians responsible for the long-term treatment of the patients to be no different from those of other Indian patients, in whom pyogenic meningitis is a relatively common cause of death.³¹⁰ Other adverse effects reported with deferiprone administration include dermatologic changes associated with decreases in serum zinc concentration resolving with oral zinc supplementation,³¹¹ nausea, and transient or sustained liver enzyme abnormalities.³¹²

The licensing of deferiprone. Deferiprone was administered to humans before full animal toxicologic evaluation required by the United States Food and Drug Administration (FDA) had been obtained. The data from available animal toxicity studies and clinical trials were first reviewed by representatives of the FDA in 1991, at which time approval for an investigational new drug application for deferiprone was deferred. At a second review in 1993, representatives of the FDA judged that a prospective, randomized trial to compare therapy with deferiprone with deferoxamine, and a second prospective study to estimate the incidence of serious adverse effects of deferiprone in a large cohort of patients, would be required for the licensing of deferiprone in the United States. Both of these studies were supported in part by the Canadian pharmaceutical company Apotex Pharmaceuticals. The first has been terminated prematurely by Apotex, while the second was completed in September 1996. In 1995, deferiprone was licensed for sale in India.

SUMMARY

Iron-chelating therapy with deferoxamine in patients with thalassemia major has dramatically altered the prognosis of this previously fatal disease. The successes achieved with deferoxamine, as well as the limitations of this treatment, have stimulated the design of alternative strategies of iron-chelating therapy, including orally active iron chelators. The development of the most promising of these, deferiprone, has progressed rapidly over the last 5 years; data from several trials have provided direct and supportive evidence for its

short-term efficacy. At the same time, the toxicity of this agent mandates a careful evaluation of the balance between risk and benefit of deferiprone in patients with thalassemia, in most of whom long-term deferoxamine is safe and efficacious therapy.

NOTE ADDED IN PROOF

Although support for both the long-term treatment cohort of deferiprone-treated patients⁹³ and a randomized trial of deferiprone and deferoxamine²⁵⁸ was terminated prematurely by their corporate sponsor, APOTEX Pharmaceuticals (Weston, Canada) in 1996, follow-up of hepatic storage iron concentrations in both cohorts have provided information regarding the long-term effectiveness of deferiprone in thalassemia major. In the long-term treatment cohort of deferiprone-treated patients reported previously,⁹³ hepatic iron concentrations are now above the threshold associated with increased risk of heart disease and early death in thalassemia major⁹¹ in one third of patients.³¹³ In the randomized trial of deferiprone and deferoxamine,²⁵⁸ review of available hepatic iron concentrations in patients who had completed 2 years of study by August 1996 showed a mean increase in hepatic iron concentration of approximately 50% over baseline in patients treated with deferiprone, but no significant change in those treated with deferoxamine.³¹⁴ These results, recently reported to the Canadian drug regulatory agency, Health Protection Branch, Ottawa, Canada, raise concerns that long-term therapy with deferiprone may not provide adequate control of body iron in a substantial proportion of patients with thalassemia major.

REFERENCES

1. Weatherall DJ, Clegg JB: *The Thalassemia Syndromes* (ed 3). Oxford, UK, Blackwell Scientific Publications, 1981
2. Cohen AR: Management of iron overload in the pediatric patient. *Hematol Oncol Clin North Am* 521, 1987
3. Wolman IJ: Transfusion therapy in Cooley's anemia: Growth and health as related to long range hemoglobin levels. A progress report. *Ann NY Acad Sci* 119:736, 1964
4. Wolman IJ, Ortolani M: Some clinical features of Cooley's anemia patients as related to transfusion schedules. *Ann NY Acad Sci* 165:407, 1969
5. Piomelli S, Danoff S, Becker M, Lipera M, Travis S: Prevention of bone malformations and cardiomegaly in Cooley's anemia by early hypertransfusion regimen. *Ann NY Acad Sci* 165:427, 1969
6. Cazzola M, De Stefano P, Ponchio L, Locatelli F, Dessi C, Beguin Y, Barella S, Dessi C, Cao A, Galanello R: Relationship between transfusion regimen and suppression of erythropoiesis in beta thalassemia major. *Br J Haematol* 89:473, 1995
7. Cazzola M, Locatelli F, De Stefano P: Deferoxamine in thalassemia major [letter]. *N Engl J Med* 332:271, 1995
8. Propper RD, Button LN, Nathan DG: New approaches to the transfusion management of thalassemia. *Blood* 55:55, 1980
9. Piomelli S, Seaman C, Reibman J, Tyrus A, Graziano J, Tabachnik N: Separation of younger red cells with improved survival in vivo: An approach to chronic transfusion therapy. *Proc Natl Acad Sci USA* 75:3474, 1978
10. Corash L, Klein H, Deisseroth A, Shafer B, Rosen S, Beman J, Griffith P, Neinhuis A: Selective isolation of young erythrocytes for transfusion support of thalassemia major patients. *Blood* 57:599, 1981
11. Bracey AW, Klein HG, Chambers S, Corash L: Ex-vivo selective isolation of young red blood cells using the IBM-2991 cell washer. *Blood* 61:1068, 1983
12. Cohen AR, Schmidt JM, Martin MB, Barnsley W, Schwartz E: Clinical trial of young red cell transfusions. *J Pediatr* 104:865, 1984
13. Marcus RE, Wonke B, Bantock HM, Thomas MJ, Parry ES, Taite H, Huehns ER: A prospective trial of young red cells in 48 patients with transfusion-dependent thalassemia. *Br J Haematol* 60:153, 1985
14. Kevy SV, Jacobson MS, Fosburg M, Renaud M, Scanlon A, Carmen R, Nelson E: A new approach to neocyte transfusion: Preliminary report. *J Clin Apheresis* 4:194, 1988
15. Simon TL, Sohmer P, Nelson EF: Extended survival of neocytes produced by a new system. *Transfusion* 29:221, 1989
16. Collins AF, Dias GC, Haddad S, Talbot R, Herst R, Tyler BJ, Zuber E, Blanchette VS, Olivieri NF: Evaluation of a new neocyte transfusion preparation vs. washed cell transfusion in patients with homozygous beta thalassemia. *Transfusion* 34:517, 1994
17. Cohen AR, Martin MB, Silber JH, Kim HC, Ohene-Frempong K, Schwartz E: A modified transfusion program for prevention of stroke in sickle cell disease. *Blood* 79:1657, 1994
18. Berdoukas VA, Kwan YL, Sansotta ML: A study on the value of red cell exchange transfusion in transfusion dependent anemias. *Clin Lab Haematol* 8:209, 1986
19. Modell B: Total management of thalassaemia major. *Arch Dis Child* 52:489, 1977
20. Cohen A, Gayer R, Mizanin J: Longterm effect of splenectomy on transfusion requirements in thalassemia major. *Am J Hematol* 30:254, 1989
21. Olivieri NF: Unpublished observations, November 1996
22. Fosburg M, Nathan DG: Treatment of Cooley's anemia. *Blood* 76:435, 1990
23. Zurlo MF, De Stefano P, Borgna-Pignatti C, Di Palma A, Piga A, Melevendi C, Di Gregorio F, Burattini MG, Terzoli S: Survival and causes of death in thalassaemia major. *Lancet* 2:27, 1989
24. Piperno A, Fargion S, D'Alba R: Liver damage in Italian patients with hereditary hemochromatosis is highly influenced by hepatitis B and C virus infection. *J Hepatol* 16:364, 1992
25. Sher GD, Milone SD, Cameron R, Jamieson FB, Krajden M, Collins AF, Matsui D, Entsua B, Berkovitch M, Hackman R, Francombe WH, Olivieri NF: Hepatitis C virus infection in transfused patients with β hemoglobinopathies accelerates iron-induced hepatic damage. *Blood* 82:360a, 1993 (abstr, suppl 1)
26. Lai ME, De Virgili S, Argioli F, Farci P, Mazzoleni AP, Lisci V, Rapicetta M, Clemente MG, Nurchis P, Arnone M, Bales-trieri A, Cao A: Evaluation of antibodies to hepatitis C virus in a long-term prospective study of posttransfusion hepatitis among thalassemic children: Comparison between first- and second-generation assay. *J Pediatr Gastroenterol Nutr* 16:458, 1993
27. Tong MT, El-Farra NS, Reikes AR, Co RL: Clinical outcomes after transfusion-associated hepatitis C. *N Engl J Med* 332:1463, 1995
28. Donohue SM, Wonke B, Hoffbrand AV, Reittie J, Ganeshguru K, Scheuer PJ, Brown D, Dusheiko G: Alpha interferon in the treatment of chronic hepatitis C infection in thalassaemia major. *Br J Haematol* 83:491, 1993
29. Clemente MG, Congia M, Lai ME, Killiu F, Lampis R, Frau F, Frau MR, Faa G, Diana G, Dessi C, Melis A, Mazzoleni AP, Cornacchia G, Cao A, De Virgili S: Effect of iron overload on the response to recombinant interferon-alfa treatment in transfusion-dependent patients with thalassemia major and chronic hepatitis C. *J Pediatr* 125:123, 1994
30. Hershko C, Weatherall DJ: Iron-chelating therapy. *CRC Crit Rev Clin Lab Sci* 26:303, 1988

31. Halliwell B, Gutteridge JMC: Oxygen toxicity, oxygen radicals, transition metals and disease. *Biochem J* 219:1, 1984
32. Slater TF: Free radical mechanisms in tissue injury. *Biochem J* 222:1, 1984
33. Bacon BR, Tavill AS, Brittenham GM, Park CH, Recknagel RO: Hepatic lipid peroxidation *in vivo* in rats with chronic iron overload. *J Clin Invest* 71:429, 1983
34. Heys AD, Dormandy TL: Lipid peroxidation in iron loaded spleens. *Clin Sci* 60:295, 1981
35. Hershko C, Peto TEA: Annotation: Non-transferrin plasma iron. *Br J Haematol* 66:149, 1987
36. Sutton HC: Efficiency of chelated iron compounds as catalysts for the Haber-Weiss Reaction. *J Free Radical Biol Med* 1:195, 1985
37. Hershko C, Graham G, Bates CW, Rachmilewitz EA: Non-specific serum iron in thalassemia: An abnormal serum iron fraction of potential toxicity. *Br J Haematol* 40:255, 1978
38. Batey RG, LaiChung Fong P, Sherlock S: The nature of serum iron in primary haemochromatosis. *Clin Sci* 55:24, 1978
39. Anuwatanakulchua M, Pootrakul P, Thuvasethakul P, Wasi P: Non-transferrin plasma iron in β -thalassaemia/HbE and haemoglobin H diseases. *Scand J Haematol* 32:153, 1984
40. Wagstaff M, Peters SW, Jones BM, Jacobs A: Free iron and iron toxicity in iron overload. *Br J Haematol* 61:566, 1985
41. Gutteridge JMC, Rowley DA, Griffiths E, Halliwell B: Low-molecular-weight iron complexes and oxygen radical reactions in idiopathic haemochromatosis. *Clin Sci* 68:463, 1985
42. Wang WC, Ahmed N, Hanna M: Non-transferrin-bound iron in long-term transfusion in children with congenital anemias. *J Pediatr* 108:552, 1986
43. al-Refaie FN, Wickens DG, Wonke B, Kontoghiorghes GJ, Hoffbrand AV: Serum non-transferrin-bound iron in beta-thalassaemia major patients treated with desferrioxamine and L1. *Br J Haematol* 82:431, 1992
44. Link G, Pinson A, Hershko C: Heart cells in culture: A model of myocardial iron overload and chelation. *J Lab Clin Med* 106:147, 1985
45. White GP, Jacobs A, Grady RW, Cerami A: The use of Chang cells cultured *in vitro* to evaluate potential iron chelating drugs. *Br J Haematol* 33:487, 1976
46. Jacobs A: in Fitzsimons DW (ed): *Iron Metabolism: Ciba Foundation Symposium*. Amsterdam, The Netherlands, Elsevier, 1977, p 91
47. Gutteridge JMC, Halliwell B: Iron toxicity and oxygen radicals. *Bailliere's Clin Hematol* 2:195, 1989
48. Keberle H: The biochemistry of desferrioxamine and its relation to iron metabolism. *Ann NY Acad Sci* 119:758, 1964
49. Callender ST, Weatherall DJ: Iron chelation with oral desferrioxamine. *Lancet* 2:689, 1980
50. Summers MR, Jacobs A, Tudway D, Perera P, Ricketts C: Studies in desferrioxamine and ferrioxamine metabolism in normal and iron-loaded subjects. *Br J Haematol* 42:547, 1979
51. Pippard M: Desferrioxamine induced iron excretion in humans. *Bailliere's Clin Hematol* 2:323, 1989
52. Brittenham GM: Disorders of iron metabolism: Deficiency and overload, in Hoffman R, Benz E, Shattil S, Furie B, Cohen H (eds): *Hematology: Basic Principles and Practice*. New York, NY, Churchill Livingstone, 1994, p 492
53. Willis ED: Lipid peroxide formation in microsomes. The role of non-haem iron. *Biochem J* 13:325, 1969
54. Morehouse LA, Thomas CE, Aust SD: Superoxide generation of NADPH-Cytochrome P-450 reductase: The effect of iron chelators and the role of superoxide in microsomal lipid peroxidation. *Arch Biochem Biophys* 232:366, 1984
55. O'Connell MJ, Ward RJ, Baum H, Peters TJ: The role of iron in ferritin- and haemosiderin-mediated lipid peroxidation in liposomes. *Biochem J* 229:135, 1985
56. Hershko C, Link G, Pinson A: Modification of iron uptake and lipid peroxidation by hypoxia, ascorbic acid and α -tocopherol in iron-loaded rat myocardial cell cultures. *J Lab Clin Med* 110:355, 1987
57. Link G, Athias P, Grynberg A, Pinson A, Hershko C: Effect of iron loading on transmembrane potential, contraction and automaticity of rat ventricular muscle cells in culture. *J Lab Clin Med* 113:103, 1989
58. Sephton-Smith R: Iron excretion in thalassaemia major after administration of chelating agents. *Br Med J* 2:1577, 1962
59. Bannerman RM, Callender ST, Williams DL: Effect of desferrioxamine and DTPA in iron overload. *Br Med J* 2:1573, 1962
60. Sephton-Smith R: Chelating agents in the diagnosis and treatment of iron overload in thalassemia. *Ann NY Acad Sci* 119:776, 1964
61. Barry M, Flynn D, Letsky E, Risdon RA: Long term chelation therapy in thalassaemia major: Effect on liver iron concentration, liver histology and clinical progress. *Br Med J* 2:16, 1974
62. Modell CB, Beck J: Long-term desferrioxamine therapy in thalassaemia. *Ann NY Acad Sci* 232:201, 1974
63. Propper RD, Shurin SB, Nathan DG: Reassessment of the use of desferrioxamine B in iron overload. *N Engl J Med* 294:421, 1976
64. Hussain MAM, Flynn DM, Green N, Hussein S, Hoffbrand AV: Subcutaneous infusion and intramuscular injection of desferrioxamine in patients with transfusional iron overload. *Lancet* 2:1278, 1976
65. Propper RL, Cooper B, Rufo RR, Nienhuis AW, Anderson W, Bunn HF, Rosenthal A, Nathan DG: Continuous subcutaneous administration of deferoxamine in patients with iron overload. *N Engl J Med* 297:418, 1977
66. Pippard MJ, Callender ST, Weatherall DJ: Intensive iron-chelation therapy with desferrioxamine in iron-loading anaemias. *Clin Sci Mol Med* 54:99, 1978
67. Pippard MJ, Callender ST, Finch CA: Ferrioxamine excretion in iron loaded man. *Blood* 60:288, 1982
68. Engle MA, Erlandson M, Smith CH: Late cardiac complications of chronic, severe, refractory anemia with hemochromatosis. *Circulation* 30:689, 1964
69. Grisaru D, Rachmilewitz FA, Mosseri M, Gotsman, Latari JS, Okon E, Goldfarb A, Hasin Y: Cardiopulmonary assessment in β -thalassaemia major. *Chest* 98:1138, 1990
70. Kremastinos DTh, Tiniakos G, Theodorakis GN, Katritsis DG, Toutouzas PK: Myocarditis in β -thalassaemia major: A cause of heart failure. *Circulation* 91:66, 1995
71. Buja LM, Roberts W: Iron in the heart: Etiology and clinical significance. *Am J Med* 51:209, 1971
72. MacDonald RA, Mallory GK: Haemochromatosis and haemosiderosis: Study of 21 autopsied cases. *Arch Int Med* 105:686, 1960
73. Graziano JH, Piomelli S, Hilgartner M, Giardian P, Karparkin M, Andrew M, Lo Iacomo N, Seaman C: Chelation therapy in β -thalassaemia major. III. The role of splenectomy in achieving iron balance. *J Pediatr* 99:695, 1981
74. Modell B, Letsky EA, Flynn DM, Peto R, Weatherall DJ: Survival and desferrioxamine in thalassaemia major. *Br Med J* 284:1081, 1982
75. Flynn DM, Hoffbrand AV, Politis D: Subcutaneous desferrioxamine: The effects of three years' treatment on liver iron, serum ferritin, and comments on echocardiography. *Birth Defects* 18:347, 1982
76. Weatherall DJ, Pippard MJ, Callender ST: Iron loading in thalassemia—Five years with the pump. *N Engl J Med* 308:456, 1983
77. Pippard MJ, Callender ST: The management of iron chelation therapy. *Br J Haematol* 54:503, 1983
78. Freeman AP, Giles RW, Berdoukas VA, Walsh WF, Choy

- D, Murray PC: Early left ventricular dysfunction and chelation therapy in thalassemia major. *Ann Intern Med* 99:450, 1983
79. Marcus RE, Davies SC, Bantock HM, Underwood SR, Walton S, Huehns ER: Desferrioxamine to improve cardiac function in iron-overloaded patients with thalassaemia major. *Lancet* 1:392, 1984
80. Anon: High-dose chelation therapy in thalassaemia. *Lancet* 1:373, 1984
81. Hyman CB, Agness CL, Rodriguez-Funes R, Zednikova M: Combined subcutaneous and high-dose intravenous deferoxamine therapy of thalassemia. *Ann NY Acad Sci* 445:293, 1985
82. Giardina PJV, Ehlers KH, Engle MA, Grady RW, Hilgartner MW: The effect of subcutaneous deferoxamine on the cardiac profile of thalassemia major: A five-year study. *Ann NY Acad Sci* 445:282, 1985
83. Wolfe L, Olivieri N, Sallan D, Colan S, Rose V, Propper R, Freedman MH, Nathan DG: Prevention of cardiac disease by subcutaneous deferoxamine in patients with thalassemia major. *N Engl J Med* 312:1600, 1985
84. Schafer AI, Rabinow S, LeBoff MS, Bridges K, Cheron RG, Dluhy R: Long-term efficacy of deferoxamine iron chelation therapy in adults with acquired transfusional iron overload. *Arch Intern Med* 145:1217, 1985
85. Rahko PS, Salerni R, Uretsky BF: Successful reversal by chelation therapy of congestive cardiomyopathy due to iron overload. *J Am Coll Cardiol* 8:426, 1986
86. Brittenham G, Nienhuis A: Desferrioxamine use protects against heart disease and death from transfusional iron overload in thalassemia major. *Blood* 72:56a, 1988 (abstr, suppl 1)
87. Aldouri MA WB, Hoffbrand AV, Flynn DM, Ward SE, Agnew JE, Hilson AJW: High incidence of cardiomyopathy in beta-thalassemia patients receiving transfusion and iron chelation: reversal by intensified chelation. *Acta Haematol* 84:113, 1990
88. Lerner N, Blei F, Bierman F, Johnson L, Piomelli S: Chelation therapy and cardiac status in older patients with thalassemia major. *Am J Ped Hematol Oncol* 12:56, 1990
89. Olivieri NF, McGee A, Liu P, Koren G, Freedman MH, Benson LN: Cardiac disease-free survival in patients with thalassemia major treated with subcutaneous deferoxamine. *Ann NY Acad Sci* 612:584, 1990
90. Ehlers KH, Giardina PJ, Lesser ML, Engle MA, Hilgartner MW: Prolonged survival in patients with beta-thalassemia major treated with deferoxamine. *J Pediatr* 118:549, 1991
91. Olivieri NF, Nathan DG, MacMillan JH, Wayne AD, Martin M, McGee A, Koren G, Liu PP, Cohen AR: Survival of medically treated patients with homozygous β thalassemia. *N Engl J Med* 331:574, 1994
92. Brittenham GM, Griffith PM, Nienhuis AW, McLaren CE, Young NS, Tucker EE, Allen CJ, Farrell DE, Harris JW: Efficacy of deferoxamine in preventing complications of iron overload in patients with thalassemia major. *N Engl J Med* 331:567, 1994
93. Olivieri NF, Brittenham GM, Matsui D, Berkovitch M, Blendis LM, Cameron RG, McClelland RA, Liu PP, Templeton DM, Koren G: Iron-chelation therapy with oral deferiprone in patients with thalassemia major. *N Engl J Med* 332:918, 1995
94. Iancu TC, Neustein HB. Ferritin in human liver cells of homozygous β thalassemia: Ultrastructural observations. *Br J Haematol* 37:527, 1977
95. Tsukamoto H, Horne W, Kamimura S, Niemelä O, Parkkila S, Ylä-Herttula S, Brittenham GM: Experimental liver cirrhosis induced by alcohol and iron. *J Clin Invest* 96:620, 1995
96. Hoffbrand AV, Gorman A, Laulicht M, Garidi M, Economikidou J, Georgipoulou P, Hussain MAM, Flynn DM: Improvement in iron status and liver function in patients with transfusional iron overload with long-term subcutaneous desferrioxamine. *Lancet* 1:946, 1979
97. Janka GE, Mohring P, Helmig M, Haas RJ, Betke K: Intravenous and subcutaneous desferrioxamine therapy in children with severe iron overload. *Eur J Pediatr* 137:385, 1981
98. Cohen A, Martin M, Schwartz E: Response to long-term deferoxamine therapy in thalassemia. *J Pediatr* 99:689, 1981
99. Cohen A, Martin M, Schwartz E: Depletion of excessive liver iron stores with desferrioxamine. *Br J Haematol* 58:369, 1984
100. Cohen A, Mizanin J, Schwartz E: Treatment of iron overload in Cooley's anemia. *Ann NY Acad Sci* 445:374, 1985
101. Aldouri MA, Wonke B, Hoffbrand AV, Flynn DM, Laulicht M, Fenton LA, Scheuer PJ, Kibbler CC, Allwood CA, Brown D, Thomas HC: Iron state and hepatic disease in patients with thalassaemia major treated with long term subcutaneous desferrioxamine. *J Clin Pathol* 40:1352, 1987
102. Cohen AR, Mizanin J, Schwartz E: Rapid removal of excessive iron with daily, high-dose intravenous chelation therapy. *J Pediatr* 115:151, 1989
103. Grundy RG, Woods RA, Savage MO, Evans JPM: Relationship of endocrinopathy to iron chelation status in young patients with thalassaemia major. *Arch Dis Child* 71:128, 1994
104. Kwan EYW, Lee ACW, Li AMC, Tam SCF, Chan CF, Lau YL, Low LCK: A cross-sectional study of growth, puberty and endocrine function in patients with thalassaemia major in Hong Kong. *J Paediatr Child Health* 31:83, 1995
105. Landau H, Matoth I, Landau-Cordova Z, Goldfarb A, Rachmilewitz EA, Glaser B: Cross-sectional and longitudinal study of the pituitary-thyroid axis in patient with thalassaemia major. *Clin Endocrinol* 38:55, 1993
106. McIntosh N: Endocrinopathy in thalassaemia major. *Arch Dis Child* 51:195, 1976
107. Sklar CA, Lew LQ, Yoon DJ, David R: Adrenal function in thalassemia major following long term treatment with multiple transfusions and chelation therapy. Evidence for dissociation of cortisol and adrenal androgen secretion. *Am J Dis Child* 141:327, 1987
108. Kattamis C, Touliatos N, Haidas S, Matsaniotis N: Growth of children with thalassaemia: Effect of different transfusional regimens. *Arch Dis Child* 45:502, 1970
109. Costin G, Kogut MD, Hyman CB, Ortega JA: Endocrine abnormalities in thalassemia major. *Am J Dis Child* 133:497, 1979
110. Maurer HS, Lloyd-Still JD, Ingrisano C, Gonzalez-Crussi F, Honig CR. A prospective evaluation of iron chelation therapy in children with severe β -thalassaemia: A six-year study. *Am J Dis Child* 142:287, 1988
111. Modell B: Advances in the use of iron-chelating agents for the treatment of iron overload. *Prog Hematol* 11:267, 1979
112. Modell B, Berdoukas V: *The Clinical Approach to Thalassaemia*. London, UK, Grune and Stratton, 1984
113. Borgna-Pignatti C, De Stefano P, Zonta L, Vullo C, De Sanctis V, Melevendi C, Naselli A, Masera G, Terzoli S, Gabutti V, Piga A: Growth and sexual maturation in thalassemia major. *J Pediatr* 106:150, 1985
114. Kattamis C, Liakopoulou T, Kattamis A: Growth and development in children with thalassaemia major. *Acta Paediatr Scand* 366:111, 1990 (suppl)
115. Kletzky OA, Costin G, Marrs RP, Bernstein G, March CM, Mishell DR Jr: Gonadotropin insufficiency in patients with thalassemia major. *J Clin Endocrinol Metab* 48:901, 1979
116. Wang C, Tso SC, Todd D: Hypogonadotropic hypogonadism in severe β -thalassaemia: Effect of chelation and pulsatile gonadotropin-releasing hormone therapy. *J Clin Endocrinol Metab* 68:511, 1989
117. Saenger P, Schwartz E, Markenson AL, Graziano JH, Levine LS, New AMI, Hilgartner MW: Depressed serum somatomedin activity in beta-thalassemia. *J Pediatr* 96:214, 1980
118. Werther GA, Matthews RN, Burger HG, Herington AC: Lack of response of nonsuppressible insulin-like activity to short

term administration of human growth hormone in thalassemia major. *J Clin Endocrinol Metab* 53:806, 1981

119. Herington AC, Werth GA, Matthews RN, Burger HG: Studies on the possible mechanism for deficiency of nonsuppressible insulin-like activity in thalassemia major. *J Clin Endocrinol Metab* 52:293, 1981

120. Bergeron C, Kovacs K: Pituitary siderosis: A histologic, immunocytologic, and ultrastructural study. *Am J Pathol* 9:295, 1978

121. Kelly TM, Edwards CQ, Meikle AW, Kushner JP: Hypogonadism in hemochromatosis: Reversal with iron depletion. *Ann Intern Med* 101:629, 1984

122. Siemons LJ, Mahler CH: Hypogonadotropic hypogonadism in hemochromatosis: Recovery of reproductive function after iron depletion. *J Clin Endocrinol Metab* 65:585, 1987

123. Pintor C, Cella G, Manso P, Corda R, Dessi C, Locatelli V, Muller EE: Impaired growth hormone (GH) response to GH-releasing hormone in thalassemia major. *J Clin Endocrinol Metab* 62:263, 1986

124. Shehadeh N, Hazani A, Rudolf MCJ, Peleg I, Benderly A, Hochberg Z: Neurosecretory dysfunction of growth hormone secretion in thalassaemia major. *Acta Paediatr Scand* 79:790, 1990

125. Postel-Vinay MC, Girot R, Leger J, Hocquette JF, McKelvie P, Amar-Costesec A, Rappaport R: No evidence for a defect in growth hormone binding to liver membranes in thalassemia major. *J Clin Endocrinol Metab* 68:94, 1989

126. Masala A, Melom T, Gallisai D, Alagna S, Rovasio PP, Rassa S, Milia AF: Endocrine functioning in multitransfused prepubertal patients with homozygous β -thalassemia. *J Clin Endocrinol Metab* 58:667, 1984

127. Tolis G, Politis C, Kontopoulou I, Poulatzas N, Rigas G, Saridakis C, Athanasiou V, Mortoglou A, Malachtari, Ling N: Pituitary somatotrophic and corticotrophic function in patients with β -thalassaemia on iron chelation therapy. *Birth Defects* 23:449, 1988

128. Leger J, Girot R, Crosnier H, Postel-Vinay MC, Rappaport R: Normal growth hormone (GH) response to GH-releasing hormone in children with thalassemia major before puberty: A possible age-related effect. *J Clin Endocrinol Metab* 69:453, 1989

129. Scacchi M, Danesi L, De Martin M, Dubini A, Forni L, Masala A, Gallisai D, Burrai C, Terzoli C, Marzano C, Cavagnini F: Treatment with biosynthetic growth hormone of short thalassaemic patients with impaired growth hormone secretion. *Clin Endocrinol* 35:335, 1991

130. Low LCK, Kwan EYW, Lim YJ, Lee ACW, Tam CF, Lam KSL: Growth hormone treatment of short Chinese children with β -thalassaemia major without growth hormone deficiency. *Clin Endocrinol* 42:359, 1995

131. Bozzola M, Argente J, Cristernino M, Moretta A, Valtorta A, Biscaldi I, Donnadiu M, Evain-Brion D, Severi F: Effect of human chorionic gonadotropin on growth velocity and biological growth parameters in adolescents with thalassaemia major. *Eur J Pediatr* 148:300, 1989

132. Flynn DM, Fairney A, Jackson D, Clayton BE: Hormonal changes in thalassaemia major. *Arch Dis Child* 51:828, 1976

133. Arcasoy A, Cavdar A, Cin S, Erten J, Babacan E, Gozdasoglu S, Akar N: Effects of zinc supplementation on linear growth in beta thalassemia (a new approach). *Am J Hematol* 24:127, 1987

134. Leek JC, Vogler JB, Gershwin ME, Golub MS, Hurley LS, Hendrickx AG: Studies of marginal zinc deprivation in rhesus monkeys. V. Fetal and infant skeletal effects. *Am J Clin Nutr* 40:1203, 1984

135. Nishi Y, Hatano S, Aihara K, Fujie A, Kihara M: Transient partial growth hormone deficiency due to zinc deficiency. *J Am Coll Nutr* 8:93, 1989

136. Vassilopoulou-Sellin R, Oyedeji CO, Foster PL, Thompson MM, Saman NA: Haemoglobin as a direct inhibitor of cartilage growth in vitro. *Horm Metab Res* 21:11, 1989

137. Bronsiegel-Weintrob N, Olivieri NF, Tyler BJ, Andrews D, Freedman MH, Holland FJ: Effect of age at the start of iron chelation therapy on gonadal function in β -thalassaemia major. *N Engl J Med* 323:713, 1990

138. Jensen CE, Tuck SM, Wonke B: Fertility in thalassaemia major: A report of 16 pregnancies, preconceptional evaluation and a review of the literature. *Br J Obstet Gynaecol* 102:625, 1995

139. Chatterjee R, Katz M, Cox TF, Porter JB: Prospective study of the hypothalamic-pituitary axis in thalassaemic patients who developed secondary amenorrhea. *Clin Endocrinol* 39:287, 1993

140. De Sanctis V, Katz M, Vullo C, Bagni B, Ughi M, Wonke B: Effect of different treatment regimes on linear growth and final height in β -thalassaemia major. *Clin Endocrinol* 40:91, 1994

141. Rodda CP, Reid ED, Johnson S, Doery J, Matthews R, Bowden DK: Short stature in homozygous β -thalassaemia is due to disproportionate truncal shortening. *Clin Endocrinol* 42:587, 1995

142. Piga A, Luzzatto L, Capalbo P, Gambotto S, Tricta F, Gabutti V: High-dose desferrioxamine as a cause of growth failure in thalassaemic patients. *Eur J Haematol* 40:380, 1988

143. DeVirgilio S, Congia M, Frau F, Argioli F, Diana G, Cucca F, Varsi A, Sanna G, Podda G, Fodde M, Franco-Piratu G, Cao A: Deferoxamine-induced growth retardation in patients with thalassaemia major. *J Pediatr* 113:661, 1988

144. Olivieri NF, Koren G, Harris J, Khattak S, Freedman MH, Templeton DM, Bailey JD, Reilly BJ: Growth failure and bony changes induced by deferoxamine. *Am J Pediatr Hematol Oncol* 14:48, 1992

145. Lassman MN, Genel M, Wise JK, Hendler R, Felig P: Carbohydrate homeostasis and pancreatic islet cell function in thalassaemia. *Ann Intern Med* 80:65, 1974

146. Costin G, Kogut MD, Hyman C, Ortega JA: Carbohydrate metabolism and pancreatic islet-cell function in thalassaemia major. *Diabetes* 26:230, 1977

147. Saudek CD, Hemm RM, Peterson CM: Abnormal glucose tolerance in β -thalassaemia major. *Metabolism* 26:43, 1977

148. Zuppinger K, Molinari B, Hirt A, Imbach P, Bugler E, Tönz O, Zurbrugg RP: Increased risk of diabetes mellitus in beta-thalassaemia major. *Helv Paediatr Acta* 4:197, 1979

149. De Sanctis V, D'Ascola G, Wonke B: The development of diabetes mellitus and chronic liver disease in long term chelated β -thalassaemic patients. *Postgrad Med J* 62:831, 1986

150. De Sanctis V, Zurlo MG, Senesi E, Boffa C, Cavallo L, Di Gregorio F: Insulin dependent diabetes in thalassaemia. *Arch Dis Child* 63:58, 1988

151. Dandona P, Hussain MAM, Varghese Z, Politis D, Flynn DM, Hoffbrand AV: Insulin resistance and iron overload. *Ann Clin Biochem* 20:77, 1983

152. Merkel PA, Simonson DC, Amiel SA, Plewe G, Sherwin RS, Pearson HA, Tamborlane WV: Insulin resistance and hyperinsulinemia in patients with thalassaemia major treated by hypertransfusion. *N Engl J Med* 318:809, 1988

153. Dmochowski K, Finegood DT, Francombe WH, Tyler B, Zinman B: Factors determining glucose tolerance in patients with thalassaemia major. *J Clin Endocrinol Metab* 77:478, 1993

154. Cavello-Perin P, Pacini B, Cerutti F, Bessone A, Condo C, Sacchetti L, Piga A, Pagano G: Insulin resistance and hyperinsulinemia in homozygous β -thalassaemia. *Metabolism* 44:281, 1995

155. Torrance JD, Charlton RW, Schamman A, Lynch SR, Bothwell TH: Storage iron in 'muscle.' *J Clin Path* 21:495, 1968

156. Olivieri NF, Ramachandran S, Tyler B, Bril V, Moffatt K, Daneman D: Diabetes mellitus in older patients with thalassaemia major: Relationship to severity of iron overload and presence of microvascular complications. *Blood* 76:72a, 1990 (abstr, suppl 1)

157. Awai M, Yamanoi Y, Kuwashima J, Seno S: Induction mechanism of diabetes by ferric nitriloacetate injection, in Saltman

- P, Hegenauer J (eds): *The Biochemistry and Physiology of Iron*. Amsterdam, The Netherlands, Elsevier/North, 1982, p 543
158. Olivieri NF, Snider MA, Nathan DG, Gee B, Muroff A, Martin M, Vichinsky EP, Cohen AR: Survival following the onset of iron-induced cardiac disease in thalassemia major. *Blood* 86:250a, 1995 (abstr, suppl 1)
 159. Perrimond H, Michel G, Orsini A, Kreitman B, Metras D: First report of a cardiac transplantation in a patient with thalassaemia major. *Br J Haematol* 78:467, 1991
 160. Olivieri NF, Liu PP, Sher GD, Collins AF, McCusker PJ, Levy G, Grieg P, Daley P, Francombe WH, Butany J: Successful combined cardiac and liver transplantation in an adult with homozygous beta-thalassemia. *N Engl J Med* 330:1125, 1994
 161. Pippard MJ: Measurement of iron status. *Prog Clin Biol Res* 309:85, 1989
 162. Finch CA, Bellotti V, Stray SEA: Plasma ferritin determination as a diagnostic tool. *West J Med* 145:657, 1986
 163. Brittenham GM, Danish EH, Harris JW: Assessment of bone marrow and body iron stores. *Semin Hematol* 18:194, 1981
 164. Borgna-Pignatti C, Castriota-Scanderbeg A: Methods of evaluating iron stores and efficacy of chelation in transfusional hemosiderosis. *Haematologica* 76:409, 1991
 165. Brittenham GM, Cohen AR, McLaren CE, Martin MB, Griffith PM, Niehuis AW, Young NS, Allen CJ, Farrell DE, Harris JW: Hepatic iron stores and plasma ferritin concentration in patients with sickle cell anemia and thalassemia major. *Am J Hematol* 42:81, 1993
 166. Finch C: Regulators of iron balance in humans. *Blood* 84:1697, 1994
 167. Worwood M, Cragg SJ, McLaren C, Ricketts C, Economidou J: Binding of serum ferritin to concanavalin A: Patients with homozygous β thalassaemia and transfusional iron overload. *Br J Haematol* 46:409, 1980
 168. Roeser HP, Halliday JW, Sizemore DEA: Serum ferritin in ascorbic acid deficiency. *Br J Haematol* 45:457, 1980
 169. Baynes R, Bezwoda W, Bothwell T, Khan Q, Mansoor N: The non-immune inflammatory response: Serial changes in plasma iron, iron-binding capacity, lactoferrin, ferritin and C-reactive protein. *Scand J Clin Lab Invest* 46:695, 1986
 170. Mitnick JS, Basniak MA, Megibow AJ, Karpatkin M, Feiner HD: CT in beta-thalassemia: Iron deposition in the liver, spleen, and lymph nodes. *AJR* 136:1191, 1981
 171. Long JAJ, Doppman JL, Nienbuis AW, Mills SR: Computed tomographic analysis of beta-thalassemic syndromes with hemochromatosis: Pathologic findings with clinical and laboratory correlations. *J Comput Assist Tomogr* 4:159, 1980
 172. Guyader D, Gandon Y, Deugnier Y, Jouanolle H, Loreal O, Simon M, Bourel M, Carsin M, Brissol P: Evaluation of computed tomography in the assessment of liver iron overload. A study of 46 cases of idiopathic hemochromatosis. *Gastroenterology* 97:737, 1989
 173. Houang MTW, Arozana X, Skalicka A, Huehns ER, Shaw DG: Correlation between computed tomographic values and liver iron content in thalassaemia major with iron overload. *Lancet* 1:1322, 1979
 174. Olivieri NF, Grisaru D, Daneman A, Martin DJ, Rose V, Freedman MH: Computed tomography scanning of the liver to determine efficacy of iron chelation therapy in thalassemia major. *J Pediatr* 114:427, 1989
 175. Wielopolski L, Zaino EC: Noninvasive in-vivo measurement of hepatic and cardiac iron. *J Nucl Med* 33:1278, 1992
 176. Stark DD, Moseley ME, Bacon BR, Moss AA: Magnetic resonance imaging and spectroscopy of hepatic iron overload. *Radiology* 154:137, 1985
 177. Krockner RM, McVeigh ER, Hardy P, Bronskill MJ, Henkelman RM: In-vivo measurement of NMR relaxation times. *Magn Reson Med* 2:1, 1985
 178. Kessing P, Falke T, Steiner R, Bloem H, Peters A: Magnetic resonance imaging in hemosiderosis. *Diagn Imaging Clin Med* 54:7, 1985
 179. Gomori JM, Grossman RI, Drott HR: MR relaxation times and iron content of thalassemic spleens: An in vitro study. *AJR* 150:567, 1988
 180. Hernandez RJ, Sarnaik SA, Lande I, Aisen AM, Glazer GM, Chenevert T, Martel W: MR evaluation of liver iron overload. *J Comput Assist Tomogr* 12:91, 1988
 181. Hardy P, Henkelman RM: Transverse relaxation rate enhancement caused by magnetic particles. *Magn Reson Imaging* 7:265, 1989
 182. Johnston DL, Rice L, Vick GW, Hedrick TD, Rokey R: Assessment of tissue iron overload by nuclear magnetic resonance imaging. *Am J Med* 87:40, 1989
 183. Kaltwasser JP, Gottschalk R, Schalk KP, Hartl W: Non-invasive quantitation of liver iron-overload by magnetic resonance imaging. *Br J Haematol* 74:360, 1990
 184. Bonkovsky HL, Slaker DP, Bills EB, Wolf DC: Usefulness and limitations of laboratory and hepatic imaging studies in iron-storage disease. *Gastroenterology* 99:1079, 1990
 185. Chezmar JL, Nelson RC, Malko JA, Bernadino ME: Hepatic iron overload: Diagnosis and quantification by noninvasive imaging. *Gastrointestinal Radiology* 15:27, 1990
 186. Gomori JM, Horev G, Tamary H, Zandback J, Korneich L, Zaizov R, Freud E, Krief O, Ben-Meir J, Rotem H, Kuspet M, Rosen P, Rachmilewitz EA, Leewenthal E, Gorodetsky R: Hepatic iron overload: Quantitative MR imaging. *Radiology* 179:367, 1991
 187. Chan PCK, Lie P, Cronin C, Heathcote J, Uldall R: The use of nuclear magnetic resonance imaging in monitoring total body iron in hemodialysis patients with hemosiderosis treated with erythropoietin and phlebotomy. *Am J Kidney Dis* 19:484, 1992
 188. Villari N, Caramella D, Lippi A, Guazelli C: Assessment of liver iron overload in thalassemic patients by MR imaging. *Acta Radiol* 4:347, 1992
 189. Liu P, Olivieri N, Sullivan H, Henkelman M: Magnetic resonance imaging in beta-thalassemia: Detection of iron content and association with cardiac complications. *J Am Coll Cardiol* 21:491, 1993 (abstr)
 190. Jensen PD, Jensen FT, Christensen T, Ellegaard J: Non-invasive assessment of tissue iron overload in the liver by magnetic resonance imaging. *Br J Haematol* 87:171, 1993
 191. Jensen PD, Jensen FT, Christensen T, Ellegaard J: Evaluation of transfusional iron overload before and during iron chelation by magnetic resonance imaging of the liver and determination of serum ferritin in adult non-thalassaemic patients. *Br J Haematol* 89:880, 1995
 192. Olivieri NF, Koren G, Matsui D, Liu PP, Blendis L, Cameron R, McClelland RA, Templeton DM: Reduction of tissue iron stores and normalization of serum ferritin during treatment with the oral iron chelator L1 in thalassemia intermedia. *Blood* 79:2741, 1992
 193. Liu P, Henkelman M, Joshi J, Hardy P, Butany J, Iwanochko M, Clauberg M, Dhar M, Mai D, Waien S, Olivieri NF: Quantitation of cardiac and tissue iron by nuclear magnetic resonance in a novel murine thalassemia-cardiac iron overload model. *Can J Cardiol* 12:155, 1996
 194. Olson LJ, Edwards WD, McCall JT, Ilstrup DM, Gersh BJ: Cardiac iron deposition in idiopathic hemochromatosis: Histologic and analytic assessment of 14 hearts from autopsy. *J Am Coll Cardiol* 10:1239, 1987
 195. Fitchett DH, Coltart DJ, Littler WA, Leyland MJ, Trueman T, Gozzard DI, Peters TJ: Cardiac involvement in secondary haemochromatosis: A catheter biopsy study and analysis of myocardium. *Cardiovasc Res* 14:719, 1980
 196. Fujisawa I, Asato R, Nishimura K, Togashi K, Itoh K, Nakano Y, Itoh H, Hashimoto N, Takeuchi J, Torizuka K: Anterior

and posterior lobes of the pituitary gland: assessment by 1.5 T MR imaging. *J Comput Assist Tomogr* 11:214, 1987

197. Fujisawa I, Morikawa M, Nakano Y, Konishi J: Hemochromatosis of the pituitary gland: MR imaging. *Radiology* 168:213, 1988
198. Berkovitch M, Milone S, Kucharzyk W, Liu P, Papadouris D, Collins AF, Olivieri NF: Differential iron deposition in the anterior pituitary and liver in homozygous beta-thalassemia: Prediction of gonadal failure by magnetic resonance imaging. *Blood* 82:359a, 1993 (abstr, suppl 1)
199. Cecchetti G, Binda A, Piperno A, Nador F, Fargion S, Fiorelli G: Cardiac alterations in 36 consecutive patients with idiopathic haemochromatosis: Polygraphic and echocardiographic evaluation. *Eur Heart J* 12:224, 1991
200. Valdes-Cruz L, Reinken C, Rutkowski M, Dudell GG, Goldberg SJ, Allen HD, Sahn DJ, Piomelli S: Preclinical abnormal segmental cardiac manifestations of thalassemia major in children on transfusion-chelation therapy: Echographic alteration of left ventricular posterior wall contraction and relaxation patterns. *Am Heart J* 103:505, 1982
201. Olson LJ, Baldus WP, Tajik AJ: Echocardiographic features of idiopathic hemochromatosis. *Am J Cardiol* 60:885, 1987
202. Benson L, Liu P, Olivieri N, Rose V, Freedom R: Left ventricular function in young adults with thalassemia. *Circulation* 80:274, 1989 (abstr)
203. Leon MB, Borer JS, Bacharach SL, Green MV, Benz EJ Jr, Griffith P, Nienhuis AW: Detection of early cardiac dysfunction in patients with severe beta-thalassemia and chronic iron overload. *N Engl J Med* 301:1143, 1979
204. Spirito P, Lupi G, Melevendi C, Vecchio C: Restrictive diastolic abnormalities identified by Doppler echocardiography in patients with thalassemia major. *Circulation* 82:88, 1990
205. Liu P, Olivieri N: Iron overload cardiomyopathies: New insights into an old disease. *Cardiovasc Drugs Ther* 8:101, 1994
206. Hou JW, Wu MH, Lin KH, Lue HC: Prognostic significance of left ventricular diastolic indexes in β -thalassaemia major. *Arch Pediatr Adolesc Med* 148:862, 1994
207. Lan KC, Li AMC, Hui PW, Yeung CY: Left ventricular function in β -thalassaemia major. *Arch Dis Child* 64:1046, 1989
208. Overtmeyer BA, McLaren CE, Brittenham GM: Uniformity of liver density and nonheme (storage) iron distribution. *Arch Pathol Lab Med* 111:549, 1987
209. Brittenham GM, Farrell DE, Harris JW, Feldman ES, Danish EH: Magnetic-susceptibility measurement of human iron stores. *N Engl J Med* 307:1671, 1982
210. Brittenham GM: Noninvasive methods for the early detection of hereditary hemochromatosis. *Ann NY Acad Sci* 526:199, 1988
211. Pootrakul P, Kitcharoen K, Yansukon P, Wasi P, Fucharoen S, Charoenlarp P, Brittenham G, Pippard MJ, Finch CA: The effect of erythroid hyperplasia on iron balance. *Blood* 71:1124, 1988
212. Nielsen P, Fischer R, Engelhardt R, Tondüry P, Gabbe EE, Janka GE: Liver iron stores in patients with secondary haemosiderosis under iron chelation therapy with deferoxamine or deferiprone. *Br J Haematol* 91:827, 1995
213. Feder JN, Gnirke A, Thomas W, Tsuchihashi Z, Ruddy DA, Basava A, Dormishian F, Domingo Jr. R, Ellis MC, Fullan A, Hinton LM, Jones NL, Kimmel BE, Kronmal GS, Lauer P, Lee VK, Loeb DB, Mapa FA, McClelland E, Meyer NC, Mintier GA, Moeller N, Moore T, Morikang E, Prass CE, Quintana L, Starnes SM, Schatzman RC, Brunke KJ, Drayna DT, Risch NJ, Bacon BR, Wolff R: A novel MHC class I-like gene is mutated in patients with hereditary hemochromatosis. *Nat Genet* 13:399, 1996
214. Cartwright GE, Edwards CQ, Kravitz K, Skolnick M, Amos DB, Johnson A, Buskjaer L: Hereditary hemochromatosis: Phenotypic expression of the disease. *N Engl J Med* 301:175, 1979
215. Niederau C, Fischer R, Sonnenberg A, Stremmel W, Trampisch HJ, Strohmeyer G: Survival and causes of death in cirrhotic and in noncirrhotic patients with primary hemochromatosis. *N Engl J Med* 313:1256, 1985
216. Bassett ML, Halliday JW, Powell LW: Value of hepatic iron measurements in early hemochromatosis and determination of the critical iron level associated with fibrosis. *Hepatology* 6:24, 1986
217. Niederau C, Fischer R, Purschel A, Stremmel W, Haussinger D, Strohmeyer G: Long-term survival in patients with hereditary hemochromatosis. *Gastroenterology* 110:1107, 1996
218. Loreal O, Deugnier Y, Moirand R, Lauvin L, Guyader D, Jouanolle H, Turlin B, Lescoat G, Brissot P: Liver fibrosis in genetic hemochromatosis. Respective roles of iron and non-iron related factors in 127 homozygous patients. *J Hepatol* 16:122, 1992
219. Olivieri NF, Berriman AM, Davis SA, Tyler BJ, Ingram J, Francombe WH: Continuous intravenous administration of deferoxamine in adults with severe iron overload. *Am J Hematol* 41:61, 1992
220. Lai E, Belluzzo N, Muraca MF, Daneman R, Cao A, De Virgiliis S, Lisci V, Galanello R, Olivieri NF: The prognosis for adults with thalassemia major: Sardinia, 1995. *Blood* 86:251a, 1995 (abstr, suppl 1)
221. Angelucci E, Baronciani D, Lucarelli G, Baldassarri M, Galimberti M, Giardini C, Martinelli F, Polchi P, Posizzi V, Ripalti M, Nuretto P: Needle liver biopsy in thalassaemia: Analyses of diagnostic accuracy and safety in 1184 consecutive biopsies. *Br J Haematol* 89:757, 1994
222. Berkovitch M, Collins AF, Papadouris D, Wesson D, Sirna JB, Brittenham GB, Olivieri NF: Need for early, low-dose chelation therapy in young children with transfused homozygous β thalassemia. *Blood* 82:359a, 1993 (abstr, suppl 1)
223. DeVirgiliis S: Personal communication. Sardinia, July 1995
224. Porter J, Huehns E: The toxic effects of desferrioxamine. *Bailliere's Clin Hematol* 2:459, 1989
225. Olivieri NF, Buncic R, Chew E, Gallant T, Harrison RV, Keenan N, Logan W, Mitchell D, Ricci G, Skarf B, Taylor M, Freedman MH: Visual and auditory neurotoxicity in patients receiving subcutaneous deferoxamine infusions. *N Engl J Med* 314:869, 1986
226. Porter JB, Jaswon MS, Huehns ER, East CA, Hazell JWP: Desferrioxamine ototoxicity: Evaluation of risk factors in thalassaemic patients and guidelines for safe dosage. *Br J Haematol* 73:403, 1989
227. Bloomfield SE, Markenson AI, Miller DR, Peterson CM: Lens opacities in thalassemia. *J Pediatr Ophthalmol Strab* 15:154, 1978
- 227a. Marsh M, Holbrook I, Clark C, Shaffer J: Tinnitus in a patient with beta thalassaemia intermedia on long term treatment with desferrioxamine. *Postgrad Med J* 57:582, 1981
228. Porter J, Huehns E: The toxic effects of desferrioxamine. *Bailliere's Clin Hematol* 2:459, 1989
229. Davies SC, Hungerford JL, Arden GB, Marcus RE, Miller MH, Huehns ER: Ocular toxicity of high-dose intravenous desferrioxamine. *Lancet* 2:181, 1983
230. Borgna-Pignatti C, De Stefano P, Broglia AM: Visual loss in a patient on high-dose subcutaneous desferrioxamine. *Lancet* 1:681, 1984
231. Orton R, Veber L, Sulh II: Ocular and auditory toxicity of high dose subcutaneous deferoxamine therapy. *Can J Ophthalmol* 20:153, 1985
232. Rahi AHS, Hungerford JL, Ahmed A: Ocular toxicity of desferrioxamine: Light microscopic, histochemical and ultrastructural findings. *Br J Ophthalmol* 70:373, 1986
233. Dickerhoff R: Acute aphasia and loss of vision with desferrioxamine overdose. *Am J Ped Hematol Oncol* 9:287, 1987
234. De Virgiliis S, Turco MP, Frau F, Dessi C, Argioli F, Sorcinelli R, Sitzia A, Cao A: Depletion of trace elements and acute

- ocular toxicity induced by desferrioxamine in patients with thalassaemia. *Arch Dis Child* 63:250, 1988
235. Pall H, Blake D, Winyard P, Lunee J, Williams A, Good P, Kritzing E, Lornish A, Hider R: Ocular toxicity of desferrioxamine: An example of copper promoted auto-oxidative damage. *Br J Ophthalmol* 73:42, 1989
236. Giardina PJ, Nealon N, McQueen M, Martin M, Schotland D, Cohen A: Sensorimotor neuropathy associated with high dose desferrioxamine. *Blood* 78:199a, 1993 (abstr, suppl 1)
237. Koren G, Bentur Y, Strong D, Harvey E, Klein J, Bauml R, Spielberg SP, Freedman MH: Acute changes in renal function associated with deferoxamine therapy. *Am J Dis Child* 143:1077, 1989
238. Koren G, Kochavi-Atiya Y, Bentur Y, Olivieri NF: The effects of subcutaneous deferoxamine administration on renal function in thalassaemia major. *Int J Haematol* 54:371, 1992
239. Freedman MH, Olivieri NF, Grisaru D, Mccluskey I, Thorner P: Pulmonary syndrome in patients receiving intravenous deferoxamine infusions. *Am J Dis Child* 144:565, 1990
240. Tenenbein M, Kowalski S, Sienko A, Bowden DH, Adamson IYR: Pulmonary toxic effects of continuous desferrioxamine administration in acute iron poisoning. *Lancet* 339:699, 1992
241. Brill PW, Winchester P, Giardina PJ, Cunningham-Rundles S: Desferrioxamine-induced bone dysplasia in patients with thalassaemia major. *Am J Roentgenol* 156:561, 1991
242. Orxincolo C, Scutellari PN, Castaldi G: Growth plate injury of the long bones in treated β -thalassaemia. *Skeletal Radiol* 21:39, 1992
243. Sher GD, Belluzzo N, Babyn P, Collins AF, Bailey JD, Olivieri NF: Improvement in deferoxamine-induced bony abnormalities in transfusion-dependent patients following withdrawal or reduction of deferoxamine and initiation of the oral chelator LI. *Blood* 82:360a, 1993 (abstr, suppl 1)
244. Hartkamp MJ, Babyn PS, Olivieri NF: Spinal deformities in deferoxamine-treated beta-thalassaemia major patients. *Ped Radiol* 23:525, 1993
245. Hatori M, Sparkman J, Teixeira CC, Grynypas M, Nervina J, Olivieri N, Shapiro IM: Effects of deferoxamine on chondrocyte alkaline phosphatase activity: pro-oxidant role of deferoxamine in thalassaemia. *Calcif Tissue Int* 57:229, 1995
246. Olivieri NF, Basran RK, Talbot AL, Babyn P, Bailey JD: Abnormal growth in thalassaemia major associated with deferoxamine-induced destruction of spinal cartilage and compromise of sitting height. *Blood* 86:482a, 1995 (abstr, suppl 1)
247. De Sanctis V, Pinamonti A, Di Palma A, Sprocati M, Atti G, Ganberini MR, Vullo C: Growth and development in thalassaemia major patients with severe bone lesions due to desferrioxamine. *Eur J Pediatr* 1996 (in press)
248. O'Brien RT: Ascorbic acid enhancement of desferrioxamine-induced urinary iron excretion in thalassaemia major. *Ann NY Acad Sci* 232:221, 1974
249. Cohen A, Cohen IJ, Schwartz E: Scurvy and altered iron stores in thalassaemia major. *N Engl J Med* 304:158, 1981
250. Chapman RWG, Hussein MAM, Gorman A, Laulich M, Politis D, Flynn DM, Sherlock S, Hoffbrand AV: Effect of ascorbic acid deficiency on serum ferritin concentrations in patients with β -thalassaemia major and iron overload. *J Clin Pathol* 35:487, 1982
251. Hussain MAM, Flynn DM, Green N, Hoffbrand AV: Effect of dose, time, and ascorbate on iron excretion after subcutaneous desferrioxamine. *Lancet* 1:977, 1977
252. Bothwell TH, Bradlow BA, Jacobs P, Keeley K, Kramer S, Seftel H, Zail S: Iron metabolism in scurvy with special reference to erythropoiesis. *Br J Haematol* 10:50, 1964
253. Bridges KR, Hoffman KE: The effects of ascorbic acid on the intracellular metabolism of iron and ferritin. *J Biol Chem* 261:14273, 1986
254. Henry W: Echocardiographic evaluation of the heart in thalassaemia major. *Ann Intern Med* 91:892, 1979
255. Nienhuis AW: Vitamin C and iron. *N Engl J Med* 304:170, 1981
256. McClaren CJ, Bett JHN, Nye JA, Halliday JW: Congestive cardiomyopathy and hemochromatosis—Rapid progression possibly accelerated by excessive ingestion of ascorbic acid. *Aust NZ J Med* 12:187, 1982
257. Rowbotham B, Roeser HP: Iron overload associated with congenital pyruvate kinase deficiency and high dose ascorbic acid ingestion. *Aust NZ J Med* 14:667, 1984
258. Olivieri NF, Brittenham GM, Armstrong SAM, Basran RK, Daneman R, Daneman N, Iwanchko RM, Talbot AL, Koren G: First prospective randomized trial of the iron chelators deferiprone and deferoxamine. *Blood* 86:249a, 1995 (abstr, suppl 1)
259. Piga A, Magliano M, Bianco L, Capalbo P, Baccaccini R, Gabutti V: Compliance with chelation therapy in Torino, in Sirchia G, Zanella A (eds): *Thalassaemia Today: Second Mediterranean Meeting on Thalassaemia: Milano, Italy, Policlinico di Milano, 1987*, p 141
260. Zani B, Di Palma A, Vullo C: Psychosocial aspects of chronic illness in adolescents with thalassaemia major. *J Adolescence* 18:387, 1995
261. Borgna-Pignatti C, Cohen AR: An alternative method of subcutaneous deferoxamine administration. *Blood* 86:483a, 1995 (abstr, suppl 1)
262. Hallaway PE, Eaton JW, Panter SS, Hedlund BE: Modulation of deferoxamine toxicity and clearance by covalent attachment to biocompatible polymers. *Proc Natl Acad Sci USA* 86:10108, 1989
263. Mahoney JR, Hallaway PE, Hedlund BE, Eaton JW: Acute iron poisoning. Rescue with macromolecular chelators. *J Clin Invest* 84:1362, 1989
264. Hedlund B: Personal communication, Seattle, WA, December 1995
265. Olivieri NF, Nisbet-Brown E, Srichairatanakool S, Dragsten P, Hallaway P, Hedlund B, Porter JB: Studies of iron excretion and non-transferrin-bound plasma iron following a single infusion of hydroxyethyl starch-deferoxamine: A new approach to iron chelation therapy. *Blood* 88:310a, 1996 (abstr, suppl 1)
266. Cossu P, Toccafondi C, Vardeu F, Sanna G, Frau F, Lobrano R, Cornacchia G, Nucaro A, Bertolino F, Loi A, DeVergillis S, Cao A: Iron overload and desferrioxamine chelation therapy in beta thalassaemia intermedia. *Eur J Pediatr* 137:267, 1981
267. Pippard MJ, Callender ST, Warner GT, Weatherall DJ: Iron absorption and loading in beta-thalassaemia intermedia. *Lancet* 2:819, 1979
268. Galanello R: Personal communication, Cagliari, Sardinia, January 1996
269. Lucarelli G, Galimberti M, Polchi P, Angelucci E, Baronciani D, Giardini C, Andreani M, Agostinelli F, Albertini F, Clift RA: Marrow transplantation in patients with thalassaemia responsive to iron chelation therapy. *N Engl J Med* 329:840, 1993
270. Muretto P, Del Fiasco S, Angelucci E, De Rosa F, Lucarelli G: Bone marrow transplantation in thalassaemia: Modifications of hepatic iron overload and associated lesions after long-term engrafting. *Liver* 14:14, 1994
271. Giardini C, Galimberti M, Lucarelli G, Polchi P, Angelucci E, Baronciani D, Gaziev D, Erer B, La Nasa G, Barbanti I, Muretto P: Desferrioxamine therapy accelerates clearance of iron deposits after bone marrow transplantation for thalassaemia. *Br J Haematol* 89:868, 1995
272. Brittenham GM: Pyridoxal isonicotinoyl hydrazone: Effective iron chelation after oral administration. *Ann NY Acad Sci* 612:315, 1990
273. Porter JB, Singh S, Epemolu RO, Ackerman R, Huehns ER, Hider RC: Oral efficacy and metabolism of 1,2-diethyl-3-hydroxypyridin-4-one in thalassaemia major. *Blood* 78:207a, 1991 (abstr, suppl 1)
274. Grady RW, Giardina PJ, Salbe AD, Hilgartner MW: A clinical

- cal trial of HBED: An orally effective iron chelator. *Blood* 82:359a, 1993 (abstr, suppl 1)
275. Hider RC, Kontoghiorghes GJ, Silver J: U.K. Patent: GB-2118176, 1982
276. Kontoghiorghes GJ: The study of iron mobilization from transferrin using α -keto-hydroxy heteroaromatic chelators. *Biochem Biophys Acta* 869:141, 1986
277. Kontoghiorghes GJ: Iron mobilization from ferritin using oxohydroxy heteroaromatic chelators. *Biochem J* 233:299, 1986
278. Porter JB, Morgan J, Hoyes KP, Burke LC, Huehns ER, Hider RC: Relative oral efficacy and acute toxicity of hydroxypyridin-4-one iron chelators in mice. *Blood* 76:2389, 1990
279. Kontoghiorghes GJ: New orally active iron chelators. *Lancet* 1:817, 1985
280. Kontoghiorghes GJ, Hoffbrand AV: Orally active α -keto-hydroxypyridine iron chelators intended for clinical use: In vivo studies in rabbits. *Br J Haematol* 62:607, 1986
281. Venkataram S, Rahman YE: Studies of an oral iron chelator: 1,2-dimethyl-3-hydroxypyrid-4-one. I. Iron excretion in rats: Development of a new rapid microwave method for iron analysis in faeces. *Br J Haematol* 75:274, 1990
282. Hershko C, Link G, Pinson A, Avramovici-Grisaru S, Sarel S, Peter HH, Hider RC, Grady RW: New orally effective iron chelators: animal studies. *Ann NY Acad Sci* 612:351, 1990
283. Porter JB, Hoyes KP, Abeysinghe RD, Brooks PN, Huehns ER, Hider RC: Comparison of the subacute toxicity and efficacy of 3-hydroxypyridin-4-one iron chelators in iron overloaded and nonoverloaded mice. *Blood* 78:2727, 1991
284. Zevin S, Link G, Grady RW, Hider RC, Peter HH, Hershko C: Origin and fate of iron mobilized by the 3-hydroxypyridin-4-one oral iron chelators: Studies in hypertransfused rats by selective radioiron probes of reticuloendothelial and hepatocellular iron stores. *Blood* 79:248, 1992
285. Bergeron RJ, Streiff RR, Weigand J, Luchetta G, Creary EA, Peter HH: A comparison of the iron-clearing properties of 1,2-dimethyl-3-hydroxypyrid-4-one, 1,2-diethyl-3-hydroxypyrid-4-one, and deferoxamine. *Blood* 79:1882, 1992
286. Olivieri NF, Koren G, Hermann C, Bentur Y, Chung D, Klein J, St Louis P, Freedman MH, McClelland RA, Templeton DM: Comparison of oral iron chelator L1 and desferrioxamine in iron-loaded patients. *Lancet* 336:1275, 1990
287. Kontoghiorghes GJ, Aldouri MA, Sheppard LN, Hoffbrand AV: 1,2-dimethyl-3-hydroxypyrid-4-one, an orally active chelator for treatment of iron overload. *Lancet* 1:1294, 1987
288. Brittenham GM: Development of iron-chelating agents for clinical use. *Blood* 80:569, 1992
289. Collins AF, Fassos FF, Stobie SS, Lewis N, Shaw D, Fernandes D, Fry M, Templeton DM, Koren G, Olivieri NF: Iron balance and dose response studies of the oral iron chelator 1,2-dimethyl-3-hydroxypyrid-4-one (L1) in iron-loaded patients with sickle cell disease. *Blood* 83:2329, 1994
290. Kontoghiorghes GJ: Effective chelation of iron in β thalassaemia with the oral chelator 1,2-dimethyl-3-hydroxypyrid-4-one. *Br J Med* 295:1509, 1987
291. Tondury P, Kontoghiorghes GJ, Ridolfi-Luthy AR, Hirt A, Hoffbrand AV, Lottenbach AM, Sonderegger T, Wagner HP: L1(1,2-dimethyl-3-hydroxypyrid-4-one) for oral iron chelation in patients with beta-thalassaemia major. *Br J Haematol* 76:550, 1990
292. Agarwal MB, Viswanathan C, Ramanathan J, Massil DE, Shah S, Supte SS, Vasandani D, Puniyani RR: Oral iron chelation with L1. *Lancet* 335:601, 1990
293. Kontoghiorghes GJ, Bartlett AN, Hoffbrand AV, Goddard JG, Sheppard L, Barr J, Nortey P: Long-term trial with the oral iron chelator 1,2-dimethyl-3-hydroxypyrid-4-one (L1). *Br J Haematol* 76:295, 1990
294. Al-Refaie FN, Wonke B, Hoffbrand AV, Wickens DG, Nortey P, Kontoghiorghes GJ: Efficacy and possible adverse effects of the oral iron chelator 1,2-dimethyl-3-hydroxypyrid-4-one (L1) in thalassaemia major. *Blood* 80:592, 1992
295. Agarwal MB, Gupte SS, Viswanathan C, Vasandani D, Ramanathan J, Desai N, Puniyani RR, Chhablani AT: Long-term assessment of efficacy and safety of L1, an oral iron chelator, in transfusion-dependent thalassaemia: Indian trial. *Br J Haematol* 82:460, 1992
296. Kontoghiorghes GJ: Design, properties, and effective use of the oral chelator L1 and other α -keto-hydroxypyridines in the treatment of transfusional iron overload in thalassaemia. *Ann NY Acad Sci* 612:339, 1990
297. Porter JB, Hoyes KP, Abeysinghe R, Huehns ER, Hider RC: Animal toxicology of iron chelator L1 [letter]. *Lancet* 2:156, 1989
298. Biesemeier JA, Laveglia J: 14-day oral toxicity study in dogs with 1,2-dimethyl-3-hydroxypyrid-4-one (DMHP, L1). Food and Drug Research Laboratories, Waverly, NY, Contract No NO1-DK-4-2255, NIDDK, NIH, USA, 1991
299. Berkoukas VA, Bentley P, Frost H, Schnebli HP: Toxicity of oral iron chelator L1 [letter]. *Lancet* 341:1088, 1993
300. Berkovitch M, Laxer RM, Inman R, Koren G, Pritzker KP, Fritzer MJ, Olivieri NF: Arthropathy in thalassaemia patients receiving deferiprone. *Lancet* 343:1471, 1994
301. Hoffbrand AV, Bartlett AN, Veys PP, O'Connor NTJ, Kontoghiorghes GJ: Agranulocytosis and thrombocytopenia in patient with Blackfan-Diamond anaemia during oral chelator trial [letter]. *Lancet* 2:457, 1989
302. Goudsmit R, Kersten MJ: Long term treatment of transfusion hemosiderosis with the oral chelator L1. *Drugs of Today* 28:133, 1992 (suppl A)
303. Agarwal MB, Gupte SS, Viswanathan C, Vasandani D, Desai N, Chhablani AT: Long term efficacy and toxicity of L1-oral chelator in transfusion dependent thalassaemics over the last three years. Abstracts of the Fifth International Conference on Thalassaemias and Haemoglobinopathies, Nicosia, Cyprus, 1993, p 192
304. al-Refaie FN, Wonke B, Hoffbrand AV: Deferiprone-associated myelotoxicity. *Eur J Haematol* 53:298, 1994
305. Hoffbrand AV: Oral iron chelators. *Semin Hematol* 33:1, 1996
306. Mehta J, Singhal S, Chhablani A, Revankar R, Walvalkar A: L1-induced systemic lupus erythematosus. *Indian J Hematol Blood Transf* 9:33, 1991
307. Mehta J, Singhal S, Revankar R, Walvalkar A, Chhablani A, Mehta BC: Fatal systemic lupus erythematosus in patient taking oral iron chelator L1 [letter]. *Lancet* 337:298, 1991
308. Pattanapanyasat K, Webster HK, Tongtawa P, Kongcharoen P, Hider RC: Effect of orally active hydroxypyridinone iron chelators on human lymphocyte function. *Br J Haematol* 82:431, 1992
309. Mehta J, Singhal S, Mehta BC: Deaths in patients receiving oral iron chelator L1 [letter]. *Br J Haematol* 85:430, 1993
310. Agarwal MB, Gupte SS, Viswanathan C, Vasandani D, Ramanathan J, Desai N, Puniyani RR, Chhablani AT: Deaths in patients receiving oral iron chelator L1 [letter]. *Br J Haematol* 85:430, 1993
311. al-Refaie FN, Wonke B, Wickens DG, Aydinok Y, Fielding A, Hoffbrand A: Zinc concentration in patients with iron overload receiving oral iron chelator 1,2-dimethyl-3-hydroxypyrid-4-one or desferrioxamine. *J Clin Pathol* 47:657, 1994
312. al-Refaie FN, Hershko C, Hoffbrand AV, Kosaryan M, Olivieri NF, Tondury P, Wonke B: Results of long-term deferiprone (L1) therapy. A report by the International Study Group on Oral Iron Chelators. *Br J Haematol* 91:224, 1995
313. Olivieri NF for the Toronto Iron Chelation Group: Long-term followup of body iron in patients with thalassaemia major during therapy with the orally active iron chelator deferiprone (L1). *Blood* 88:310a, 1996 (abstr, suppl 1)
314. Olivieri NF for the Toronto Iron Chelation Group: Randomized trial of deferiprone (L1) and deferoxamine in thalassaemia major. *Blood* 88:651a, 1996 (abstr, suppl 1)