

The Use of Leukocyte- and Platelet-Rich Fibrin During Immediate Postextractive Implantation and Loading for the Esthetic Replacement of a Fractured Maxillary Central Incisor

Marco Del Corso, DDS¹

Ziv Mazor, DDS²

James L. Rutkowski, DMD, PhD³

David M. Dohan Ehrenfest, DDS, PhD^{4*}

INTRODUCTION

Implant-supported restoration of the maxillary anterior segment that is biologically, functionally, and esthetically acceptable following traumatic injuries in the maxillary anterior segment is always complex.¹ Careful extraction² of the fractured root, residual labial bone preservation, proper flap design, ideal positioning of the implant, appropriate soft-tissue contour, and the crown emergence are all important steps necessary to achieve a predictable, stable, functional, and esthetic success. However, healing of the tissues is always difficult to control and the development of new techniques and materials to improve these treatments is still necessary.

The use of platelet concentrates is an interesting approach.

Platelet concentrates for surgical use are widely used and continuously investigated in oral and maxillofacial surgery.³ The objective is to gather platelet growth factors and to inject them on a surgical site to stimulate the healing process. A significant percentage of the literature is focused on the platelet-rich plasma (PRP) families. PRP⁴⁻⁷ is a liquid platelet suspension often activated into a platelet-rich gel (like fibrin glues).

Another technology called leukocyte- and platelet-rich fibrin (L-PRF) allows for the preparation of strong fibrin membranes enriched with cells (activated platelets, leukocytes, circulating cells)⁸ and platelet growth factors.⁹ This autologous healing biomaterial is free of additives (no anticoagulant during blood harvest, no chemicals for activation), simple, inexpensive, and quick to prepare (15 minutes for all steps). This technique is specifically adapted to the practical needs in daily implant dentistry. Several articles have reported the use of these L-PRF membranes for the stimulation of bone and

¹ Private practice, Turin, Italy.

² Private practice, Ra'anana, Israel.

³ Clarion Research Group, Clarion, Penn. Department of Restorative Dentistry, State University of New York at Buffalo, Buffalo, NY.

⁴ LoB5 Unit, Research Center for Biomineralization Disorders, School of Dentistry, Chonnam National University, Gwangju, South Korea. Department of Stomatology, Oral Surgery, and Dental and Maxillo-Facial Radiology, School of Dental Medicine, University of Geneva, Geneva, Switzerland.

* Corresponding author, e-mail: LoB5@mac.com

DOI: 10.1563/AAID-JOI-D-12-CL.3802



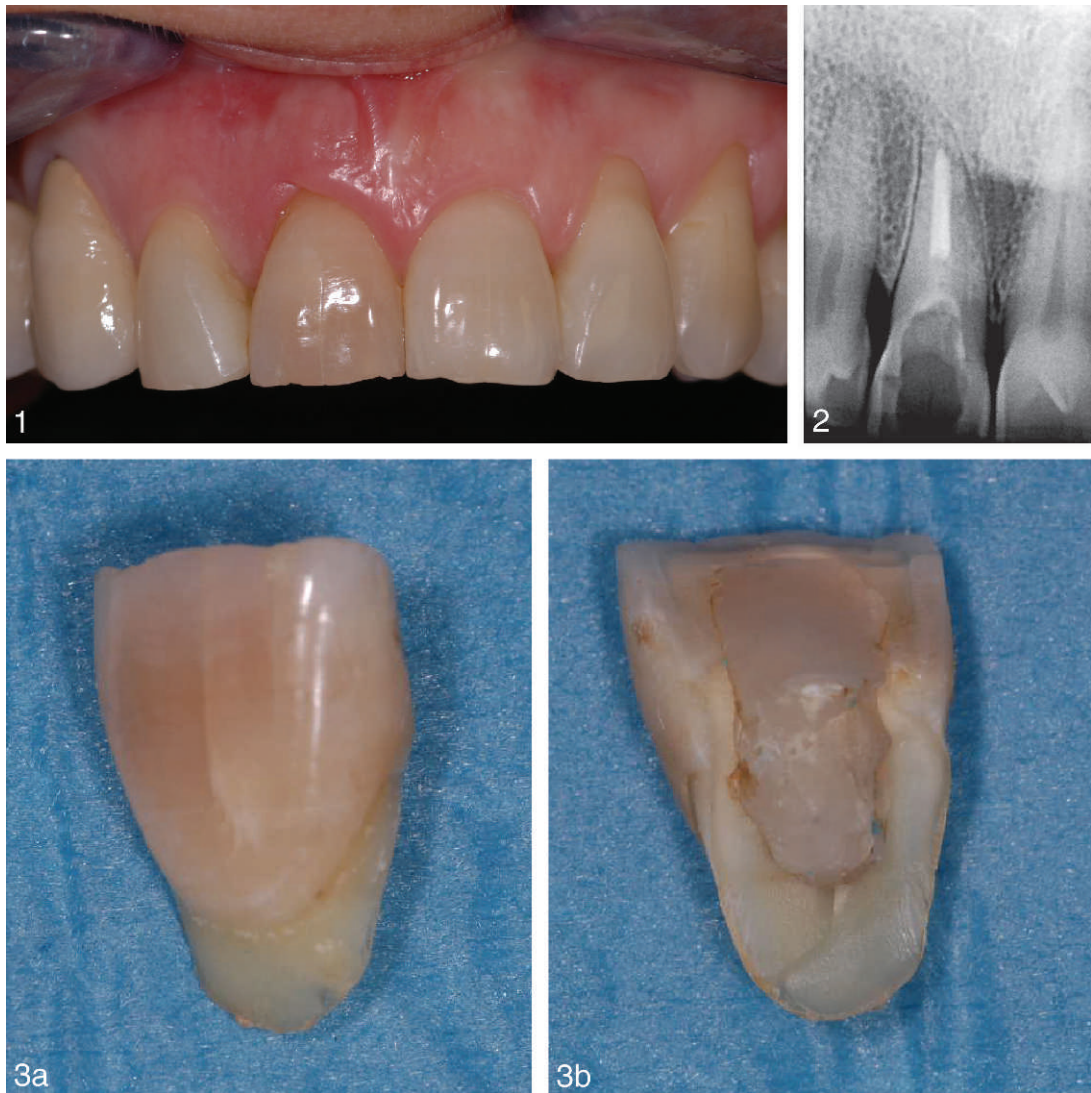

FIGURES 1–3. **FIGURE 1.** Clinical aspect of the fractured tooth. **FIGURE 2.** Radiographic aspect of the tooth before crown removal. **FIGURE 3a AND b.** The fracture of the crown involved the buccal surface of the tooth at an infrabony depth of 3 mm.

gingival healing during subantral sinus augmentations¹⁰ and global rehabilitations using dental implants.^{11,12} The effect of these membranes on soft tissue healing and maturation is particularly significant.¹³

In this case letter, the replacement of a fractured central incisor with immediate postextraction implant and crown placement is presented step by step with the use of L-PRF.

CASE REPORT

A 45-year-old woman presented with an endodontically treated maxillary right cen-

tral incisor that was fractured during a recent sport-related accident (Figure 1). The tooth presented with a Class 2 crown mobility suggesting a longitudinal fracture of the crown corresponding to a deep infrabony pocket on the labial surface. Probing pocket depths and mobility of adjacent teeth were within normal limits. Radiographic examination of the tooth demonstrated an incomplete endodontic treatment but without periapical radiolucency (Figure 2).

Following removal of the crown (Figure 3a and 3b), a vertical bony defect was observed on the labial surface of the tooth,



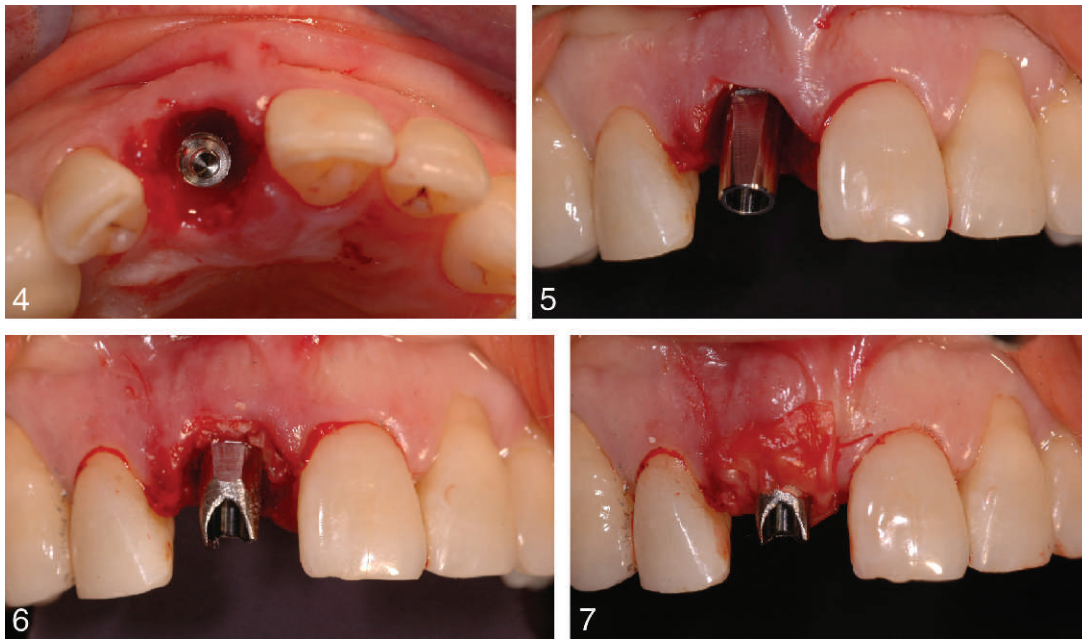

FIGURES 4–7. **FIGURE 4.** The Ossean Intra-Lock tapered implant was inserted in the palatal alveolar crest. **FIGURE 5.** A straight titanium abutment was screwed into the fixture. **FIGURE 6.** The space between the implant and the labial bone was filled with granules of Gen-Os mixed with leukocyte- and platelet-rich fibrin (L-PRF). **FIGURE 7.** The bio-implant graft was protected by a L-PRF membrane punched onto the abutment post.

what may lead to a lack of support for the soft tissue volume and an unesthetic implant restoration profile emergence. The fractured root was carefully removed and a thorough curettage of the remaining alveolus was performed to eliminate any residual infective tissue in the avulsion socket that could compromise the osseointegration of an immediately placed implant.

A tapered 4.3 mm collar diameter and 11.5 mm length implant (Ossean, Intra-Lock, Boca Raton, Fla) was placed (Figure 4), reaching 60 Ncm primary stability. The final decision on immediate loading was made after implant placement using insertion torque and resonance frequency analysis as acceptance criteria. A straight titanium abutment was screwed into the implant at 35 Ncm and adapted to the incisal emergence profile (Figures 5 and 6).

L-PRF was produced following the standard procedure (Process protocol, Nice, France).⁹ To fill the space between the labial surface of the implant and the residual labial bone wall, a mix of L-PRF

and cortico-cancellous porcine bone (Gen-Os, TecnoSS, Turin, Italy) was placed. The bio-implant graft was covered and protected with a L-PRF membrane (Figure 7), and no suture was used.

A provisional crown was then prepared and cemented with the provisional bonding cement, TempBond (Kerr, Orange, Calif) (Figures 8a and b). To reduce lateral forces, the provisional crown had no occlusal contact with the opposing arch. Some excess of L-PRF membrane was cut away on the labial and palatal sides. The patient was instructed to eat a soft diet and avoid placing food in the area of the provisional crown during the first 6 weeks.

Two days following the surgery, the tissues presented a positive healing characteristic (Figure 9), and at 7 days postop the gingival esthetic profile was well defined (Figure 10). At this time, an esthetic adaptation of the collar was done by relining the crown with resin relining material. Regular clinical and radiographic controls were subsequently performed and no technical complications such as screw



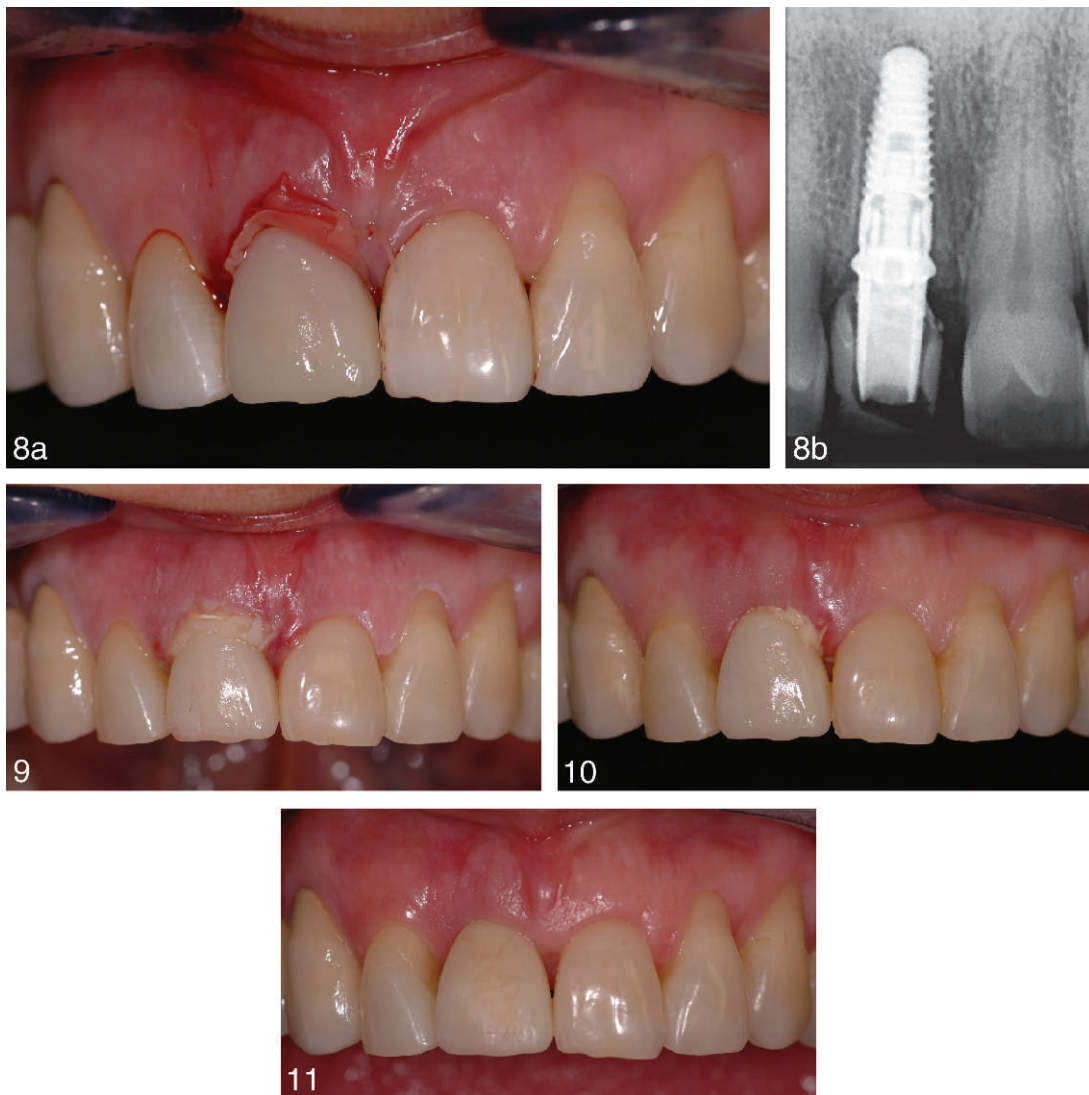

FIGURES 8–11. **FIGURE 8a AND b.** A provisional crown was prepared and cemented on the abutment, adapting and compressing the leukocyte- and platelet-rich fibrin membrane. **FIGURE 9.** Clinical aspects of the cicatrization after 48 hr. **FIGURE 10.** Gingival maturation at 7 days. **FIGURE 11.** Tissue maturation after 3 months.

loosening, resin fracture or pain upon chewing were noted during the 3 month postsurgical osseointegration time period.

After 3 months (Figure 11), a zirconia straight abutment was prepared and a full-ceramic crown was constructed with CEREC (Sirona, Bensheim, Germany) CAD/CAM technology (Figure 12a and b). The matured gingival tissue guided the emerging profile of the tooth. After 6 months, the final result appears to be satisfactory (Figure 13). Two years later (Figure 14), the restoration is stable and esthetic. The gingival tissue has continued to mature, as observed that the

gingival collar has an improved contour and thicker biotype than in the initial months following surgery.

DISCUSSION

Immediate postextraction implants in the maxillary esthetic area are currently used frequently and are subtle, exacting treatments. The use of healing materials such as L-PRF are well suited to these applications because this material has a robust stimulating effect on the healing of soft and osseous tissues.¹⁴ Moreover, as a



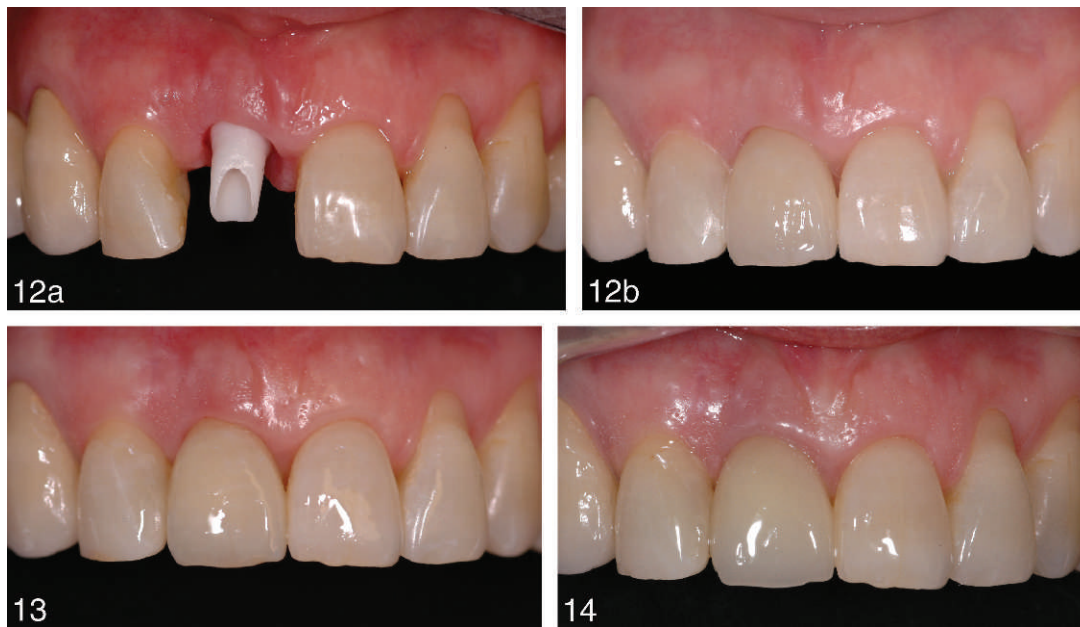

FIGURES 12–14. **FIGURE 12a AND b.** A zirconia abutment replaced the provisional titanium abutment and a full ceramic crown was prepared. **FIGURE 13.** Tissue maturation after 6 months. **FIGURE 14.** Two years posttreatment, the restoration presents as stable and esthetic. The gingival collar has improved positioning, contour and thickness, representing continual maturation.

strong solid fibrin membrane, it is particularly easy to use in implant dentistry and periodontology. It additionally offers a protective effect (both mechanical and biological) to the grafted area.^{11,12}

The immediate implant and bone graft allows for the maintenance and regeneration of the damaged labial bone wall. The dental implant serves as a support for three dimensional reconstruction (vertical, horizontal, and labial/lingual thickness).¹⁵ Without the immediate placement of the implant and graft material, the alveolar ridge after extraction would resorb significantly, resulting in the absence of adequate bone volume for ideal implant positioning. This is particularly true for patients with a thin alveolar ridge and gingival tissue. However immediate implant placement and bone grafts are always sensitive to the gingival quality, as the gingival tissue has to cover and protect the site. If the gingival tissue is weak or damaged, dehiscence can appear in the covering tissue leading to the contamination of the grafted site. For this reason, some authors recommend the use of

connective tissue grafts to reinforce the peri-implant tissues.¹⁶ The L-PRF is therefore especially indicated in this application. The fibrin membrane of L-PRF acts as a bio-barrier, protecting the implant and the graft from the oral environment. Moreover, by providing growth factors, leukocytes, and a permeable fibrin matrix for the growth of endothelial and epithelial cells, this healing material stimulates neoangiogenesis and accelerates gingival healing and maturation.

Many authors have shown the positive impact of immediate loading on the protection of peri-implant bone levels and osseointegration.^{17,18} This technique offers advantages for patient comfort and the healing process. It also facilitates a natural healing and maturation of the peri-implant bone and soft tissues around the crown, therefore to achieve a more esthetic and predictable emergence profile for the prosthetic restoration.¹⁹ Combined with L-PRF, this immediate crown offers the possibility to secure the L-PRF membrane in a stable position without suture, and also to use it as a transitory supporting

material for the regeneration of the gingival tissue. Additionally, the temporary crown shapes the ideal profile emergence.

In this type of treatment, the quality and design of the implant are similarly important. The macrodesign of the implant²⁰ and its surface²¹ are aspects of the technologies that permit the clinician to have greater control and improve the treatment outcome.²² In this case, the use of a tapered implant was adapted to the shape of the alveolus, preserving the osseous structure surrounding the socket during immediate implant placement. The implant also presents a recent specific microrough nanorough chemically-enhanced surface (Ossean)^{23,24} which may also be an element of the success.

Finally from a practical standpoint, the L-PRF is easy to use on the surgical site. The elastic consistency of the L-PRF membrane allows the clinician to punch it around a prosthetic pillar (abutment). The antihemorrhagic properties of L-PRF are also advantageous and convenient for this type of surgery.²⁵ In this protocol, a flapless approach is used to avoid flaps and incisions that could significantly reduce micro-vascularization in critical areas like the interincisal papillae that would interfere with the cicatrization and the final esthetic result. Because of its texture and healing properties, the L-PRF membranes allowed for the use of a micro-surgical approach without incisions and sutures, leading to an optimal tissue healing.

NOTE

The authors have no conflict of interest to report.

ABBREVIATIONS

L-PRF: leukocyte- and platelet-rich fibrin
PRP: platelet-rich plasma

ACKNOWLEDGMENT

This work for the development of regenerative implantable materials is supported

by a grant from the National Research Foundation of Korea (NRF) funded by the Korean government-MEST (No. 2011-0030121).

REFERENCES

1. Amet EM. Management of unscheduled anterior tooth or prosthesis loss with extraction and immediate implant placement: a clinical report. *J Oral Implantol.* 2010;36:209–218.
2. Dohan Ehrenfest DM, Vazquez L. Pulling out, extraction or avulsion? *Implant Dent.* 2008;17:4.
3. Dohan Ehrenfest DM, Rasmusson L, Albrektsson T. Classification of platelet concentrates: from pure platelet-rich plasma (P-PRP) to leukocyte- and platelet-rich fibrin (L-PRF). *Trends Biotechnol.* 2009;27:158–167.
4. Rutkowski JL, Johnson DA, Radio NM, Fennell JW. Platelet rich plasma to facilitate wound healing following tooth extraction. *J Oral Implantol.* 2010;36:11–23.
5. Trindade-Suedam IK, de Moraes J, Faeda RS, et al. Bioglass associated with leukocyte-poor platelet-rich plasma in the rabbit maxillary sinus: histomorphometric, densitometric, and fractal analysis. *J Oral Implantol.* 2010;36:333–344.
6. Garcia RV, Gabrielli MAC, Hochuli-Vieira E, et al. Effect of platelet-rich plasma on peri-implant bone repair: a histologic study in dogs. *J Oral Implantol.* 2010;36:281–290.
7. Rocha FS, Ramos LMA, Batista JD, Zanetta-Barbosa D, Ferro EAV, Dechichi P. Bovine anorganic bone graft associated with platelet-rich plasma: histologic analysis in rabbit calvaria. *J Oral Implantol.* 2011;37:511–518.
8. Dohan Ehrenfest DM, Del Corso M, Diss A, Mouhyi J, Charrier JB. Three-dimensional architecture and cell composition of a Choukroun's platelet-rich fibrin clot and membrane. *J Periodontol.* 2010;81:546–555.
9. Dohan Ehrenfest DM. How to optimize the preparation of leukocyte- and platelet-rich fibrin (L-PRF, Choukroun's technique) clots and membranes: introducing the PRF Box. *Oral Surg Oral Med Oral Pathol Oral Radiol Endod.* 2010;110:275–278 ; author reply 278–280.
10. Mazor Z, Horowitz RA, Del Corso M, Prasad HS, Rohrer MD, Dohan Ehrenfest DM. Sinus floor augmentation with simultaneous implant placement using Choukroun's platelet-rich fibrin as the sole grafting material: a radiologic and histologic study at 6 months. *J Periodontol.* 2009;80:2056–2064.
11. Simonpieri A, Del Corso M, Sammartino G, Dohan Ehrenfest DM. The relevance of Choukroun's platelet-rich fibrin and metronidazole during complex maxillary rehabilitations using bone allograft. Part I: a new grafting protocol. *Implant Dent.* 2009;18:102–111.
12. Simonpieri A, Del Corso M, Sammartino G, Dohan Ehrenfest DM. The relevance of Choukroun's Platelet-Rich Fibrin (PRF) and metronidazole during complex maxillary rehabilitations using bone allograft. Part II: implant surgery, prosthodontics and survival. *Implant Dent.* 2009;18:220–229.
13. Del Corso M, Sammartino G, Dohan Ehrenfest DM. Re: "Clinical evaluation of a modified coronally

- advanced flap alone or in combination with a platelet-rich fibrin membrane for the treatment of adjacent multiple gingival recessions: a 6-month study". *J Periodontol.* 2009;80:1694–1697; author reply 1697–1699.
14. Dohan Ehrenfest DM, Diss A, Odin G, Doglioli P, Hippolyte MP, Charrier JB. In vitro effects of Choukroun's PRF (Platelet-Rich Fibrin) on human gingival fibroblasts, dermal prekeratinocytes, preadipocytes and maxillofacial osteoblasts in primary cultures. *Oral Surg Oral Med Oral Pathol Oral Radiol Endod.* 2009;108:341–352.
15. Park JB. Immediate placement of dental implants into fresh extraction socket in the maxillary anterior region: a case report. *J Oral Implantol.* 2010;36:153–157.
16. Chung S, Rungcharassaeng K, Kan JYK, Roe P, Lozada JL. Immediate single tooth replacement with subepithelial connective tissue graft using platform switching implants: a case series. *J Oral Implantology.* 2011;37:559–569.
17. Bilhan H, Mumcu E, Arat S. The role of timing of loading on later marginal bone loss around dental implants: a retrospective clinical study. *J Oral Implantol.* 2010;36:363–376.
18. Romanos G, Froum S, Hery C, Cho SC, Tarnow D. Survival rate of immediately vs delayed loaded implants: analysis of the current literature. *J Oral Implantol.* 2010;36:315–324.
19. Tsai BY. A method for obtaining peri-implant soft-tissue contours by using screw-retained provisional restorations as impression copings: a clinical report. *J Oral Implantol.* 2011;37:605–609.
20. Park YS, Lee SP, Han CH, Kwon JH, Jung YC. The microtomographic evaluation of marginal bone resorption of immediately loaded scalloped design implant with various microthread configurations in canine mandible: pilot study. *J Oral Implantol.* 2010;36:357–362.
21. Ota-Tsuzuki C, Datte CE, Nomura KA, Cardoso LAG, Shibli JA. Influence of titanium surface treatments on formation of the blood clot extension. *J Oral Implantol.* 2011;37:641–647.
22. Dohan Ehrenfest DM, Coelho PG, Kang BS, Sul YT, Albrektsson T. Classification of osseointegrated implant surfaces: materials, chemistry and topography. *Trends Biotechnol.* 2010;28:198–206.
23. Dohan Ehrenfest DM. Fractal patterns applied to implant surface: definitions and perspectives. *J Oral Implantol.* 2011;37:506–509.
24. Dohan Ehrenfest DM, Vazquez L, Park YJ, Sammartino G, Bernard JP. Identification card and codification of the chemical and morphological characteristics of 14 dental implant surfaces. *J Oral Implantol.* 2011;37:525–542.
25. Sammartino G, Dohan Ehrenfest DM, Carile F, Tia M, Bucci P. Prevention of hemorrhagic complications after dental extractions into open heart surgery patients under anticoagulant therapy: the use of leukocyte- and platelet-rich fibrin. *J Oral Implantol.* 2011;37:681–690.