

Success Rate and Safety of Dental Implantology in Patients Treated With Antiresorptive Medication: A Systematic Review

Ioannis Papadakis, DDS*
Alexandra Spanou, DDS, PhD
Demos Kalyvas, DDS, PhD

There is no agreement of data on the subject of implant failure and the development of osteonecrosis in patients receiving antiresorptive agents. The purpose of this systematic review is to evaluate whether dental implants placed in patients on antiresorptive medication have an increased failure rate and whether the implant placement or the implant existence are risk factors for developing medication-related osteonecrosis of the jaw (MRONJ). An electronic search was conducted in PubMed/Medline, and all publications fulfilling the inclusion criteria were included. The search was completed by a hand research of the references cited in all electronic identified publications, resulting in 411 articles. Based on the inclusion criteria, 32 studies were included, with a total of 5221 patients, 12 751 implants, 618 cases of implants loss, and 136 cases of MRONJ analyzed. Because of the small number of studies, most of which were characterized by a low level of quality, it cannot be established that the use of antiresorptive medication affects dental implant survival rates. The risk of MRONJ as an early or late complication is also not well established. Therefore, successful dental implant procedures in patients receiving antiresorptive medication might be possible, but more studies need to be carried out in the future to verify this topic. Apart from intravenous antiresorptive drugs, which remain an absolute contraindication, the use of antiresorptive medication is not a contraindication to dental implantology, but it must be accompanied by careful treatment planning, informing patients about possible complications, and essential long follow-up periods.

Key Words: antiresorptive medication, dental implant success, medication-related osteonecrosis of the jaw, systematic review

INTRODUCTION

There is a wide range of diseases in which the balance of bone resorption and bone formation is disturbed, such as osteoporosis, Paget disease, metastatic bone disease, multiple myeloma, and rheumatoid arthritis. The quality of life of the population affected by these conditions can be low, and therefore antiresorptive drugs have been developed to reduce pain and bone loss associated with these diseases.¹ The most common antiresorptive drugs are bisphosphonates (BPs) and denosumab.

Bisphosphonates are pyrophosphate analogues.² They are very strong inhibitors of osteoclastic activity, suppress bone turnover, and have antiangiogenic properties.³ Their pharmacologic effects on the bone assign them a significant role on skeletal disorders, characterized by bone-remodeling rates out of balance. The route of administration is either oral or intravenous (IV), which affects the skeletal uptake of the medication. Oral BPs are absorbed by the intestine, with less than 1% bioavailability because of their hydrophilicity, whereas

IV BPs are entirely bioavailable.⁴ The IV BPs are used to manage cancer-related conditions, such as hypercalcemia of malignancy; to treat skeletal-related events associated with bone metastases in the context of solid tumors such as breast, prostate, and lung cancer; and to manage lytic lesions in the setting of multiple myeloma.⁵ Oral BPs are most commonly used for osteopenia and osteoporosis.⁶ They are also used in rarer conditions such as Paget disease and osteogenesis imperfecta.^{7,8} Because of their high affinity for Ca^{2+} ions, BPs create a strong bond to the bone hydroxyapatite. They accumulate in areas with exposed hydroxyapatite, where bone is formed and resorbed, such as in the jawbones, which have a very high bone-remodeling rate. These are areas with high osteoclastic activity. Because of the bone resorption process promoted by osteoclasts in these areas, BPs dissociate from the bone surface and enter into osteoclasts by fluid phase endocytosis.⁹⁻¹² Two groups of BPs are available, with different mechanisms of action once inside osteoclasts. First-generation non-nitrogen-containing BPs such as clodronate, etidronate, and tiludronate bind to molecules of newly formed adenosine triphosphate (ATP). They inhibit multiple ATP-dependent cellular processes, leading to osteoclast apoptosis. Second- and third-generation BPs, such as alendronate, risedronate, pamidronate, ibandronate, and zoledronic acid, contain nitrogen in their side chains and adhere tighter to hydroxyapatite.

Department of Oral and Maxillofacial Surgery, National and Kapodistrian University of Athens, Athens, Greece.

* Corresponding author, e-mail: petrolakos7@gmail.com
<https://doi.org/10.1563/aaid-joi-D-19-00088>

They bind to farnesyl pyrophosphate synthase, a key regulatory enzyme in the mevalonic acid pathway important for the production of cholesterol; other sterols; and isoprenoid lipids, inhibiting their activity and eventually leading to osteoclast apoptosis.¹³ The relatively long skeletal half-life of BPs is responsible for their prolonged presence in mineralized bone, in which they remain buried for years.^{14,15} This is an important fact to consider, as there are studies associating prolonged BP exposure with an increased risk of atypical femur fractures, but so far, the reduction of typical osteoporotic fractures in patients with high fracture risk due to BP medication outweighs this risk.^{16,17} Because of their hydrophilicity, oral BPs have been linked to esophageal irritation and esophageal ulceration, as they bind to the gastrointestinal mucosa and replace hydrophobic and acid-resistant phospholipids involved in the mucosal barrier mechanism,^{18,19} especially if they are administered concomitantly with antithrombotic agents and non-steroidal anti-inflammatory drugs.²⁰

Denosumab is a fully humanized antibody that inhibits osteoclast function, reduces bone resorption, and increases bone density. More precisely, its mechanism of action causes the inhibition of receptor activator of nuclear factor-kappa B ligand.^{21–23} Denosumab is widely used for the prevention of fractures in postmenopausal women with osteoporosis and for the treatment of bone metastases^{24,25} and is administered subcutaneously. In contrast to BPs, denosumab does not bind to the bone and is thought to be cleared from the bloodstream through the reticuloendothelial system with a half-life time of approximately 26 days.²⁶ Osteoclastic activity is suppressed while denosumab is in the circulation, but the effect is reversed when the drug is cleared from it.²⁷ Denosumab has been shown to have equal or greater capacity to suppress bone turnover than BPs.^{28,29} However, discontinuation of denosumab has been linked to an increased risk of multiple vertebral fractures.^{30–32} Its discontinuation may result in a rebound response of bone turnover markers, and although strong evidence for such an effect is lacking, a treatment break of denosumab should not be advised without considering follow-up treatment with an alternative antiresorptive medication, in order to prevent this complication.^{33,34}

A therapy option for perversion of osteoporosis is hormone therapy with estrogen, as estrogen deficiency is the major cause in the pathogenesis of osteoporosis.³⁵ Hormone therapy has shown to be effective in reducing fractures in postmenopausal women,³⁶ with efficacy similar to that of BPs.^{37,38} However, the American College of Physicians (ACP) does not support this therapy, stating that it may be associated with an increased risk of venous thromboembolic cerebrovascular events and invasive breast cancer.³⁹ Selective estrogen receptor modulators, a class of nonsteroidal compounds that interact with estrogen receptors, are antiresorptive agents with a moderate effect on bone mineral density, but the risk of thromboembolic events remains a concern for most of them and they are therefore not widely used.^{40,41} Strontium ranelate, a drug that both increases bone formation and reduces bone resorption,^{42,43} has a very limited use because of an increased risk of cardiac events, including myocardial infarction.⁴⁴ Calcitonin, a calcitropic hormone that primarily inhibits bone resorption by decreasing the number and activity of osteo-

clasts, is no longer widely used for osteoporosis treatment either.^{39,45}

A well-known and one of the most serious local side effects of BPs is BP-related osteonecrosis of the jaw (BRONJ), first mentioned in 2003.⁴⁶ However, the number of osteonecrosis cases in patients associated with other antiresorptive and antiangiogenic therapies, such as denosumab, bevacizumab, and sunitinib has grown quickly.^{25,47–50} In 2014, the term *medication-related osteonecrosis of the jaw* (MRONJ) was introduced by the American Association of Oral and Maxillofacial Surgeons (AAOMS). The condition is characterized by exposed bone or bone that can be probed through an intraoral or extraoral fistula in the maxillofacial region that has persisted for more than 8 weeks, current or previous treatment with antiresorptive or antiangiogenic agents, and no history of radiation therapy to the jaws or metastatic disease to the jaws.⁵ The first cases of BRONJ were associated with tooth extraction and other conditions that increase the demand for bone turnover.⁴⁶ Dentoalveolar surgical procedures and especially tooth extraction are a major risk factor for developing MRONJ.⁵ There are studies showing that tooth extraction was the predisposing event for 52%–61% of patients with developed osteonecrosis.^{51–53} Mavrokki et al⁵⁴ found that tooth extraction was the predisposing event in 73% of the cases included in their study, and Badros et al⁵⁵ found that 47% of the patients with established osteonecrosis had a dental extraction beforehand.

There is no agreement of data on the subject of implant failure and the development of osteonecrosis in patients receiving antiresorptive agents, and because of that, the American Association of Oral and Maxillofacial Surgeons (AAOMS) considers the risk of developing osteonecrosis after dental implant placement to be similar to that of the risk after tooth extraction. Implant therapy is considered a contraindication in patients with oncologic doses of IV antiresorptive drugs, because of the high rate of developing MRONJ, and oral BPs are considered safer.⁵ However, there are documented cases of BRONJ in osteoporotic patients.^{56,57} The success rates of implant placement, even in patients with oral BPs, report opposing results.^{58–61} Furthermore, there are studies that associate the existence of already osseointegrated dental implants with MRONJ, suggesting that, not only is the implant placement a surgical act but also other peri-implant factors could be linked to osteonecrosis, such as micro-cracks or peri-implantitis and could lead to later implant failure.^{62–66}

The aim of this study is to conduct a systematic review to evaluate the success rate of dental implants in patients on antiresorptive therapy, the risk of developing MRONJ, and the possibility that already osseointegrated implants could be affected by antiresorptive therapy.

MATERIALS AND METHODS

Search strategies

The PubMed (Medline) database of the United States National Library of Medicine was used for a literature search of articles, and no limitation on the publication date was imposed. The term “dental implant” was used in combination with the

following search terms: “bisphosphonates,” “denosumab,” “antiresorptive agents,” “antiresorptive therapy,” “antiresorptive drugs,” “antiresorptive medication,” “osteonecrosis of the jaw,” “bisphosphonate related osteonecrosis of the jaw,” and “medication related osteonecrosis of the jaw.” The search was completed with a review of the references of the selected articles to identify additional studies not found in the initial search.

Inclusion criteria

The inclusion criteria were as follows:

- Studies including patients with a history of medication with antiresorptive agents and at least 1 dental implant before, during, or after their treatment
- Prospective studies (randomized controlled, nonrandomized controlled, cohort)
- Retrospective studies (controlled, case control, single cohort)
- Case series with more than 5 cases

Exclusion criteria

The following were the exclusion criteria:

- Articles published in a language other than English
- In vitro or animal studies
- Systematic reviews and literature reviews
- Case series with fewer than 5 patients and case reports
- Studies with subjects who had osteonecrosis of the jaw secondary to radiation therapy
- Studies including patients receiving dental implants while under menopausal hormone therapy for the treatment of osteoporosis
- Studies referring to the topical administration of BPs
- Letters to the editor and commentaries

Studies that evaluated dental implant outcomes in patients under hormone therapy were excluded. The American Association of Clinical Endocrinologists and American College of Endocrinology,⁶⁷ North American Menopause Society,⁶⁸ Endocrine Society,⁶⁹ and American College of Rheumatology⁷⁰ provide popular clinical guidelines for the treatment of osteoporosis, and none of them considers hormone therapy as a front-line therapy for osteoporosis, whereas the ACP³⁹ specifically recommends against its use. Therefore, clinical interest in dental implantology outcomes in patients under antiresorptive medication with hormone therapy being the treatment of choice is rather low, and it may be even lower in the future.

Topical administration of BPs around the implant surface leads to a high concentration of the drug in the interested site, a state that is much harder to obtain with systemic administration. This fact appears to favor new bone formation in alveolar defects and to increase bone density around the implants. In topical administration, the BPs act on the early phases of bone healing, are mainly absorbed by the adjacent bone, and only a small part of the total amount is released into circulation.^{71,72} However, this application is different from systemic administration, and it is not considered an antiresorptive medication for diseases in which bone resorption

and bone formation are disturbed, such as osteoporosis or metastatic bone disease, but rather as a strategy to benefit early dental implant survival. Therefore, studies evaluating topical administration of BPs were excluded.

Study selection

The search results were evaluated initially by reading each abstract. The criteria listed above dictated which articles were included in the review. Any study that did not meet the inclusion criteria was excluded. For studies appearing to meet the inclusion criteria, full texts were evaluated. Studies with a title and abstract that did not allow for making a clear decision were evaluated by reading the full report.

Quality assessment

The quality of the studies was evaluated by applying Newcastle-Ottawa Scale (NOS), a representative tool developed to assess the quality of nonrandomized and observational studies to be used in a systematic review.⁷³ The NOS calculates the study quality by covering 3 dimensions—selection, comparability, and outcome/exposure—and by assigning points for each dimension. A maximum of 4, 2, and 3 points can be awarded for selection, comparability, and outcome, respectively. The full score is 9 points, and a score less than 6 indicates low quality, whereas a study that scores 6 or more points is considered a study of high quality. The NOS score was assessed independently by 2 reviewers, and disagreements about final scores were resolved through discussion.

RESULTS

Literature search

The initial search resulted in a list of 411 articles. The titles were analyzed, and based on the aforementioned criteria, 248 abstracts were selected. After reading these abstracts, 210 articles were excluded. The full manuscripts of the remaining 38 articles were read. Of the remaining 38 articles, 6 studies were excluded, because their content was, eventually, irrelevant with the aim of this review. Therefore, 32 articles fulfilled the inclusion criteria (Figure). The 32 studies were divided into 2 groups. The first group of studies ($n = 22$) evaluated the success rate of dental implant placement in patients with a medical history of antiresorptive medication from the aspect of implant osseointegration and absence of MRONJ. The details of this group of studies are summarized in Table 1. The second group ($n = 10$) includes studies that describe MRONJ cases in patients with dental implants and history of antiresorptive medication. The details of this group of studies are summarized in Table 2. Both tables present the type of study, number and age of patients, type and duration of the antiresorptive medication used, number of implants placed, implant failures and loss of implants, follow-up period, number of MRONJ cases, and their location.

Description of the studies

Four studies were prospective,^{60,74–76} 7 were case series,^{57,77–82} and 21 were retrospective.^{58,59,61–63,65,66,83–96} This systematic

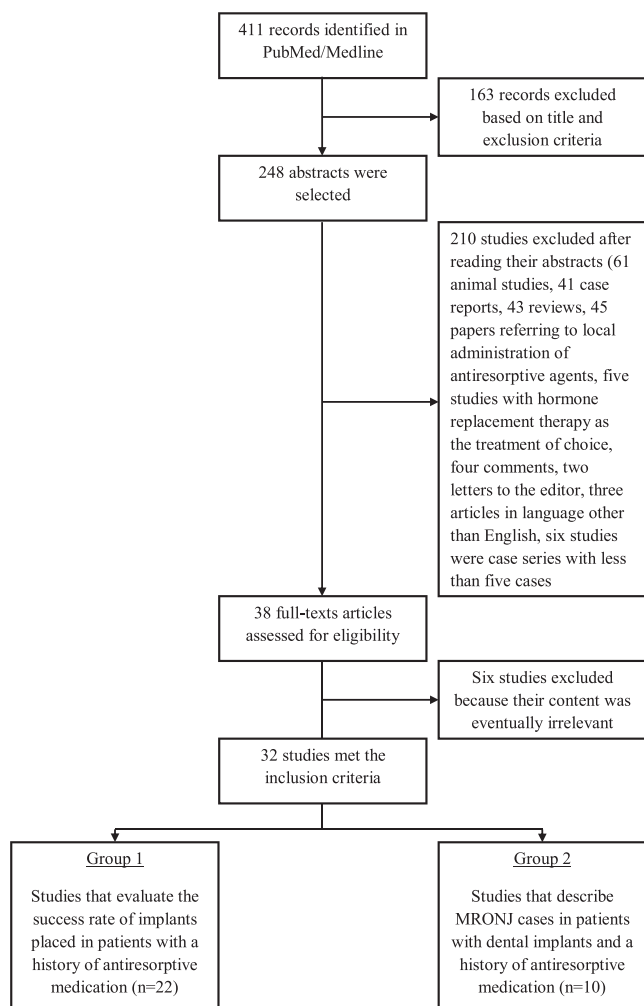

FIGURE. Flow diagram of literature search and selection.

review analyzed 5221 patients in total (1684 patients with a history of antiresorptive medication and 3537 patients without history of antiresorptive medication). The total number of implants placed was 12 751 (3583 in patients on antiresorptive agents and 9168 in control patients), and there were 618 cases of implant loss and 141 MRONJ cases (101 in the mandible and 40 in the maxilla). In some studies, the exact location of the MRONJ lesions was also reported.^{57,63,66,77,79,82} In these studies, most MRONJ lesions were in the posterior areas (63 in posterior areas versus 15 in anterior areas). The most common antiresorptive agent was alendronate, which was included in all but 4 studies. One study included patients who had been treated with zoledronic acid,⁷⁶ and 3 other studies did not mention the type of the antiresorptive drug.^{83,85,95} The other antiresorptive drugs were risedronate, pamidronate, zoledronic acid, ibandronate, and pamidronate. Two studies included clodronate,^{65,78} one study included etidronate,⁶⁵ and 2 studies included denosumab.^{65,81} The patients' ages ranged from 12–90 years, and most of them were females. The follow-up period ranged from 1 to 132 months. There were no studies that matched the inclusion criteria with patients in antiresorptive therapy with selective estrogen receptors modulators, strontium ranelate, or calcitonin.

Quality assessment

Because of the nature of this systematic review and the existence of 2 groups of studies, each establishing a different question, the NOS scale was used individually for the 2 groups. Each dimension has individual components, and they are all presented in Tables 3 and 4. For the component of the outcome “follow-up long enough,” 5 years of follow-up were considered to be enough for the outcome “implant failure” to occur. Six studies were of high quality, while 26 studies scored less than 6 points, which is considered an indication of low quality.

DISCUSSION

The purpose of this study was to evaluate the success rate of dental implants in patients on antiresorptive therapy, the risk of developing MRONJ, and the possibility that already osseointegrated implants could be affected by antiresorptive therapy. The use of antiresorptive drugs is widespread, and this fact combined with the increasing placement of dental implants nowadays and the growing number of MRONJ cases in patients receiving antiresorptive medication leads to a necessity to evaluate the success and the safety of dental procedures in these patients.

The success rate of dental implants in patients on antiresorptive therapy could not be adequately estimated with the available evidence, which is presented in Table 1. Most of the included studies showed very low implant failure rates. All but 4 studies supported that dental implant success rates are not affected by antiresorptive medication, and their success criteria comprise osseointegration and the absence of MRONJ. Zahid et al⁹⁴ examined whether patients who receive oral BPs are at greater risk of implant failure than patients not taking these drugs. Although a connection between BPs and implant failure was not found, their data suggested that dental implants placed in patients receiving BPs may be at greater risk of peri-implant bone loss, with 13 implants exhibiting thread exposure among the 51 implants placed. Kasai et al⁵⁸ retrospectively compared 35 dental implants placed in 11 patients receiving BPs for more than 3 years, with 161 dental implants in 40 patients with no history of BP administration, and the failure rates were 14.29% and 4.35%, respectively. Although their results showed no cases of MRONJ, these authors concluded that oral BPs may decrease the integration of dental implants and therefore increase their failure rate. The retrospective study by Yip et al⁶¹ also indicates that women with implant failure had increased odds of reporting a history of oral BP use as compared with those without implant failure and highlights the increased risk of implant failure in these patients. The study by Martin et al,⁸⁰ although meeting the inclusion criteria, focused on patients who reported dental implant complications and not directly on the survival of dental implants. Their study suggests that implant failure patterns and late dental implant failures in BP users require further examination.

The remaining studies of group 1 reported no MRONJ cases and present very low dental implant failure rates, but there is an evident lack of quality for most of them. Some of the studies included control groups,^{61,74,76,83–86,88,90,91,93–95} but the differ-

ence in dental implant failure rates between patient groups and control groups was not statistically significant in any of them, with the exception of the study by Yip et al.⁶¹ Therefore, the dental implant success rate could not be fully evaluated. In addition, the quality of some studies was low. For instance, the retrospective analysis by Grant et al⁸⁸ did not report cases of MRONJ, but of the 115 patients in the case group, only 72 were seen for a follow-up clinical and radiographic examination. The remaining 43 patients answered a questionnaire to detect MRONJ. The question was, "Are you experiencing pain, swelling, or exposed bone around any of your implants?" Although MRONJ is known to present severe symptoms, it can also appear as exposed and necrotic bone or fistulas that probe to bone in patients who are asymptomatic and have no evidence of an infection.⁵ Bone exposure when asymptomatic and, in areas of difficult access, could go undetected by the patients. A MRONJ diagnosis is not possible without clinical and radiographical examination; therefore, it cannot be concluded from this study that the placement of dental implants is safe, and possible late dental implant failures could not be evaluated.

Khoury and Hidajat⁷⁸ in their case series including 15 patients under BP therapy, performed 61 bone-grafting procedures and placed 71 dental implants, with only 1 failure. The authors concluded that bone augmentation and implantation in patients under low doses of BP treatment can be successfully performed. In the retrospective study by Mozziati et al⁹⁶ in 2015, the authors evaluated 235 patients under BP therapy with a total of 1267 dental implants placed, while 54 of the cases required sinus lift procedures. Only 16 dental implants failed, leading to the conclusion that neither oral BP therapy nor osteoporosis seem to affect dental implant survival. The authors claimed that procedures that could enhance and support healing, such as the application of plasma rich in growth factor, should be recommended in these cases. In the study by Suvarna et al,⁹² bone grafting prior to implant placement was carried out in 82 occasions in 55 patients receiving antiresorptive agents, with no postoperative complication. These last 3 studies present optimistic results and show that surgical procedures are not unsafe in patients receiving antiresorptive drugs.

Although most of the studies in the first group present very low dental implant failure rates and nearly no cases of MRONJ, they have many limitations. First, most of the included studies were retrospective analyses, and the nature of a retrospective analysis often results in defects because of lack of information, incomplete results, and data, which may have not been included in the initial examination and which patients cannot provide, such as the duration of the antiresorptive medication. In some studies, patients received BPs for less than 3 years before implant placement, which is a short period of time,^{59,75,76} while in other studies, this information is not provided at all or is partially absent.^{61,85,90,92-95} This is a very important factor to examine, as BPs have a prolonged presence in the mineralized bone, in which they remain buried for years.^{14,15} Without this information, the effect of the duration on BP treatment on the implant failure rate and on the risk of developing MRONJ cannot be analyzed. Other studies in group 1 had no control group.^{59,60,75,78,80,87,92,96} Moreover, many of

the studies had limited patient samples and short follow-up periods. Not only can longer follow-ups lead to an increased failure rate, but MRONJ, according to some studies, can also appear much later after the surgical procedure.^{62,63,65,66,81} This is something that also affects the implant survival rates and the safety of dental implantology procedures on these patients. The main focus of some studies was not the dental implant success rate on patients under antiresorptive medication.^{85,93,95} In addition, most of the studies included patients using oral BPs, and none of the studies in group 1 involved denosumab as the antiresorptive medication. The route of administration is very important, as IV BPs accumulate in bone at a rate 142 times higher than oral BPs.⁹⁷ To evaluate the effect of antiresorptive medication on the dental implant survival rate, more studies need to be carried out in the future, with larger numbers of patients and longer follow-up periods.

The second part of this review evaluates the risk of the development of MRONJ in patients under antiresorptive medication and the possibility that already osseointegrated implants could be affected by antiresorptive therapy.

Studies in group 2 examined MRONJ cases associated with dental implants to evaluate dental implantology procedures as a risk factor for MRONJ in patients under antiresorptive therapy. Many studies have examined the possibility that MRONJ is a late complication that occurred around already osseointegrated dental implants. Most of the studies in the second group are case series, with a few retrospective studies of low quality. It cannot be accurately concluded from the analysis of these studies whether dental implantology is safe or unsafe in patients taking antiresorptive drugs or whether dental implants can be affected, after their successful osseointegration, by antiresorptive medication. The patient samples in all studies were low, ranging from 6 patients, as in the study by Tam et al,⁸² to 27 patients, as in the study by Lazarovici et al.⁷⁹

Three of the studies could not come to a clear conclusion as to whether MRONJ is associated with dental implantology, and the need for more studies assessing this matter was highlighted by the authors.^{57,82,89} Six studies concluded that MRONJ can occur as a late complication around dental implants and that the presence of an osseointegrated dental implant itself can be a risk factor for developing MRONJ.^{62,63,65,66,79,81} Giovannacci et al⁶² in 2016 concluded that not only is the surgical insertion of dental implants a potential risk factor for MRONJ development but the presence of an implant itself could also function as a risk factor, as 9 patients developed MRONJ years after the surgical procedure and the successful osseointegration of dental implants. In the study by Lazarovici et al,⁷⁹ MRONJ was usually not related to the surgical procedure of dental implant placement, as 77.8% of the MRONJ cases developed after an average of 11 months following the implant placement. There were also 4 cases of MRONJ associated with dental implants that were placed a few years before BP treatment was started. Pogrel and Ruggiero⁸¹ also agreed with these conclusions, claiming that implant failure can occur when patients with osseointegrated implants start antiresorptive therapy. Kwon et al⁶³ also concluded that already osseointegrated dental implants can cause osteonecrosis around them after BP administration, as 9 of their patients developed MRONJ after their dental implants were successfully osseointegrated for an

TABLE 1

Studies evaluating the success rate of dental implants in patients with history of antiresorptive medication*

Author	Year	Study Type	Patients Cases/Controls	Age Range, y	Number of Implants, Cases/Controls	Failed Implants, Cases/Controls
Jeffcoat ⁷⁴	2006	PS	25/25	30–79	102/108	0/0
Wagenberg and Froum ⁹³	2006	RA	24/867	14–94 (mean 58)	75/1850	2/75
Fugazzotto et al ⁸⁷	2007	RA	61/0	51–83	169/—	0/—
Bell and Bell ⁸⁴	2008	RA	42/?	Mean 67	100/734	5/26
Grant et al ⁸⁸	2008	RA	115/343	>40 (mean 67.4)	468/1450	2/14
Kasai et al ⁵⁸	2009	RA	11/40	52–73	35/161	5/7
Martin et al ⁸⁰	2010	Case series	589	Mean 70	?	26/—
Koka et al ⁹⁰	2010	RA	55/82	50–93/(mean 71)	121/166	1/3
Shabestari et al ⁵⁹	2010	RA	21/0	42–79 (mean 53)	46/—	0/—
Bell et al ⁸⁵	2011	RA	655 in total	?	24/898	0/15
Famili et al ⁸⁶	2011	RA	22/98	>50	75/272	1/0
Zahid et al ⁹⁴	2011	RA	26/274	17–87 (mean 56)	51/610	3/16
Leonida et al ⁷⁵	2012	PS	9/0	45–68	54/—	0/—
Memon et al ⁹¹	2012	RA	100/100	47–90 (mean 63)	153/132	10/6
Yip et al ⁶¹	2012	RA	20/317	>40 (mean 57)	74/1107	20/143
Wagenberg et al ⁹⁵	2013	RA	541 in total	12–88 (mean 58)	35/1151	??
Al-Sabbagh et al ⁸³	2015	RA	20/183	21–90 (55.5)	46/469	0/0
Mozzati et al ⁹⁶	2015	RA	235/0	48–79 (60.7)	1267/—	16/—
Tallarico et al ⁶⁰	2015	PS	32/0	46–80 (mean 64,6)	98/—	1/—
Siebert et al ⁷⁶	2015	PS	12/12	>54	60/60	0/0
Khoury and Hidajat ⁷⁸	2016	Case series	15	55–72	71/—	1/—
Suvarna et al ⁹²	2016	RA	112/0	?	140/—	10/—

*— indicates non-existent; ?, not mentioned in the study; IV, intravenous; PS, prospective study; RA, retrospective analysis.

TABLE 2

Studies that describe cases of MRONJ in patients with dental implants and a history of antiresorptive medication*

Author	Year	Study Type	Patients	Age	Number of Implants	Number of Implant Failures
Lazarovici et al ⁷⁹	2010	Case series	27	Mean 70	?	?
Goss et al ⁷⁷	2010	Case series	7	49–75 (mean 65.7)	19	9
Lopez-Cedrun et al ⁵⁷	2013	Case series	9	66	57	12
Jacobsen et al ⁶⁶	2013	RA	12	?	23	12
Tam et al ⁸²	2014	Case Series	6	72	15	10
Holzinger et al ⁸⁹	2014	RA	13	65.7	47	30
Kwon et al ⁶³	2014	RA	19	42–85	23	23
Giovannacci et al ⁶²	2016	RA	15	64	34 (22 in ONJ sites)	52
Troeltzsch et al ⁶⁵	2016	RA	19	71	117 (62 in ONJ sites)	62
Pogrel and Ruggiero ⁸¹	2018	Case series	11	?	?	?

* ? indicates not mentioned in the study; IV, intravenous; MRONJ, medication-related osteonecrosis of the jaw; ONJ, osteonecrosis of the jaw; p/a, posterior/anterior; RA, retrospective analysis.

TABLE 1

Extended

MRONJ Cases	Drug/Route of Administration	Duration of Medication Before Implant placement, mo	Failure Rate of Implants, Cases/Controls	Follow-up, mo
0	Alendronate, risedronate/oral	12–48	0%/0%	>36
0	Alendronate/?	?	0.026%/0.040%	12–193 (mean 71)
0	Alendronate, risedronate/oral	40	0%	12–24
0	Alendronate, risedronate, ibandronate/oral	6–132	5%/3.54%	37
0	Alendronate, risedronate, ibandronate/oral	38 (26 patients received medication after implant placement)	0.43%/0.97%	?
0	Alendronate/oral	>36	14.29%/4.35%	64–186 (mean 84)
0	Alendronate, risedronate ibandronate/oral	3–108	?	1–132
0	Alendronate/oral	Some patients <36 Some patients >60 Some patients 36–60	0.83%/1.81%	?
0	Alendronate/oral	20.5	0%/—	96
0	?	?	0%/1.67%	3–93 (mean 20)
0	Alendronate, risedronate, ibandronate/oral	6 patients 6–12 9 patients >12 5 patients >60 2 patients ?	1.33%/0%	30
0	Alendronate, ibandronate/oral	6–192 (information for 11 patients missing)	5.88%/2.62%	2–78 (mean 26)
0	Alendronate, risedronate/oral	<36	0%/—	24
0	Alendronate, risedronate, ibandronate/oral	20 patients <12 19 patients 12–36 15 patients >36 42 patients: ?	6.54%/4.54%	4–6
0	Alendronate, risedronate/oral	?	27.03%/12.92%	3.96–142.8 (mean 72)
0	Alendronate/?	?	?/?	12–264 (mean 120)
0	?/Oral	>36	0	10–120 (mean 94)
0	Alendronate, risedronate, ibandronate/oral	7–87 (mean 39)	1.26%/—	24–120
0	Alendronate/oral	>36	1.02%/—	47.6
0	Zoledronic acid/IV	12–36	0%/0%	12
0	Alendronate, ibandronate, risedronate, clodronate/oral Ibandronate/IV	12–120	0.014%/—	>36
0	Alendronate, risedronate, ibandronate/oral	?	7.14%/—	>36

TABLE 2

Extended

Drug/Route of Administration	Duration of Medication Before Implant Placement, mo	MRONJ Cases/ Location	Time of MRONJ From Implant Placement, mo
Alendronate/oral, pamidronate, zoledronic acid/IV	0–108	27/mandible (p/a, 15/5) maxilla (p/a, 4/3)	0–53
Alendronate, risedronate/oral	3–120	5/mandible (p/a, 3/1) maxilla (p/a, 1/0)	?
Alendronate, ibandronate, risedronate/oral	?	9/mandible (p/a, 7/1) Maxilla (p/a, 1/0)	60
Zoledronic acid, pamidronate, ibandronate/IV, alendronate/oral	38 for IV users, 50 for oral users	12/mandible (p/a, 5/3) Maxilla (p/a, 4/0)	20.9
Alendronate, zoledronate/oral and IV	?	6/mandible (p/a, 3/1) Maxilla (p/a, 2/0)	1–17 (5 patients 1–4)
Zoledronate, ibandronate/IV, alendronate, pamidronate/oral	Group 1: 0 Group 2: 65–140 Group 3: 39–243	13/12 mandible, 1 maxilla	Group 1: 80–220 Group 2: 0–66 Group 3: 6–72
Alendronate, risedronate, zoledronate/oral; ibandronate/oral and IV; pamidronate/IV	6–108	19/mandible (p/a, 10/1) Maxilla (p/a, 8/0)	6–35 (mean 24)
Alendronate, ibandronate/oral; zoledronic acid, pamidronate/IV	Group 1: 83.7 Group 2: 27.8	20/11 mandible, 9 maxilla	Group 1: 2–10 Group 2: 12–180
Alendronate/oral, zoledronic acid, pamidronate, ibandronate, denosumab, clodronate, etidronate	Most of them 0	19/14 mandible, 5 maxilla	23–45.4 (mean 38)
Alendronate, zoledronate, denosumab/?	0	11/9 mandible, 2 maxilla	24–156 (mean 57.6)

TABLE 3

Assessment of quality (NOS) for studies of Table 1†

Study	Selection of Patients			Comparability			Outcome			Total
	Representativeness of the Exposed Cohort	Selection of Nonexposed Cohort	Ascertainment of Exposure	Outcome of Interest not Present at the Start	Main Factor (Age)	Additional Factor (Smoking)	Assessment of Outcome	Follow-up Long Enough	Adequacy of Follow-up	
Jeffcoat et al ⁷⁴	—	*	*	*	*	*	*	—	—	6/9
Wagenberg and Froum ⁹³	—	*	*	—	*	*	*	*	—	6/9
Fugazzotto et al ⁸⁷	—	—	*	—	—	—	*	—	—	2/9
Bell and Bell ⁸⁴	*	*	*	—	*	*	*	—	—	6/9
Grant et al ⁸⁸	—	*	—	—	*	—	—	—	—	2/9
Kasai et al ⁵⁸	—	*	*	—	*	*	*	*	—	6/9
Martin et al ⁸⁰	—	—	*	—	—	—	*	—	—	2/9
Koka et al ⁹⁰	—	*	*	—	*	*	*	—	—	5/9
Shabestari et al ⁵⁹	—	—	*	—	—	—	*	*	—	3/9
Bell et al ⁸⁵	—	*	*	—	*	—	*	—	—	4/9
Famili et al ⁸⁶	*	*	*	—	*	—	*	—	—	5/9
Zahid et al ⁹⁴	*	*	*	—	*	*	*	—	—	6/9
Leonida et al ⁷⁵	—	—	*	*	—	—	*	—	—	3/9
Memon et al ⁹¹	—	*	*	—	*	—	*	—	*	5/9
Yip et al ⁶¹	—	*	*	—	*	*	*	*	—	6/9
Wagenberg et al ⁹⁵	—	*	*	—	*	—	*	*	—	5/9
Al-Sabbagh et al ⁸³	*	*	—	—	*	—	—	*	—	4/9
Mozzati et al ⁹⁶	—	—	*	—	—	—	*	—	—	2/9
Tallarico et al ⁶⁰	—	—	*	*	—	—	*	—	—	3/9
Siebert et al ⁷⁶	—	*	*	*	*	*	*	—	—	4/9
Khoury and Hidajat ⁷⁸	—	—	*	—	—	—	*	—	—	2/9
Suvarna et al ⁹²	—	—	*	—	—	—	*	—	—	2/9

†NOS indicates Newcastle-Ottawa Scale; *, high quality item; —, low quality item.

average of 35 months. They highlighted that the role of micro cracks around the dental implant surface needs to be further investigated and that bone destruction around this area is different from peri-implantitis bone destruction. A later study by Troeltzsch et al⁶⁵ results in similar conclusions, claiming that there are indications that peri-implant pathology such as peri-implantitis may be associated with MRONJ occurrence. Authors believe that a higher risk of MRONJ developing around dental

implants in patients under antiresorptive medication is a fact. MRONJ cases presented in studies of group 2 are mostly located in the posterior areas of the mandible, a fact that agrees with the AAOMS position paper.⁵ Therefore, the need for careful calculation before implant placement in such areas and frequent follow-ups are recommended, as Jacobsen et al⁶⁶ suggested. Holzinger et al⁸⁹ could not come to any conclusions about the incidence of BRONJ in connection with dental

TABLE 4

Assessment of quality (NOS) for studies in Table 2†

Study	Selection			Comparability			Exposure			Total
	Case Definition Adequate	Representativeness of the Cases	Selection of Controls	Definition of Controls	Main Factor	Additional Factor	Ascertainment of Exposure	Same Method of Ascertainment for Cases and Controls	Nonresponse Rate	
Lazarovici et al ⁷⁹	*	*	—	—	—	—	*	—	—	3/9
Goss et al ⁷⁷	*	*	—	—	—	—	*	—	—	3/9
Lopez-Cedrun et al ⁵⁷	*	*	—	—	—	—	*	—	—	3/9
Jacobsen et al ⁶⁶	*	*	—	—	—	—	*	—	—	3/9
Tam et al ⁸²	*	*	—	—	—	—	*	—	—	3/9
Holzinger et al ⁸⁹	*	*	—	—	—	—	*	—	—	3/9
Kwon et al ⁶³	*	*	—	—	—	—	*	—	—	3/9
Giovannacci et al ⁶²	*	*	—	—	—	—	*	—	—	3/9
Troeltzsch et al ⁶⁵	*	*	—	—	—	—	*	—	—	3/9
Pogrel and Ruggiero ⁸¹	*	*	—	—	—	—	*	—	—	3/9

†NOS indicates Newcastle-Ottawa Scale; *, high quality item; —, low quality item.

implants, although they stated that the duration of BP therapy has an influence on the development of BRONJ. They also concluded that the occurrence of BRONJ is delayed when dental implants have been placed before the initiation of BP administration. Lopez-Cedrun et al⁵⁷ emphasized that more studies are needed to evaluate possible risk factors other than the duration of BP treatment. Although most of these studies came to similar conclusions, their limited evidence prevents us from reaching an indisputable conclusion about the safety of dental implantology in patients under antiresorptive medication. A quite interesting fact is that of 138 patients included in this group of studies, 91 developed MRONJ at least 6 months after dental implant placement, as shown in Table 2. The limitations of the studies, such as the absence of control groups and small patient samples, prevents us from claiming that MRONJ is more likely to occur as a late complication than as an early complication related to the surgical procedure of dental implant placement. However, it is an observation worth mentioning, and we highlight the need for future studies evaluating this aspect.

The safety of dental implantology in patients under antiresorptive medication is a matter of great significance, as dental implants can improve the quality of life in patients under antiresorptive therapy,⁹⁸ analogous to patients without antiresorptive therapy,⁹⁹ whereas MRONJ has an enormous negative impact on the quality of life of affected patients. An alternative treatment option to dental implants is the denture, but even this option can be a risk factor, as denture pressure sores can be a trigger factor for the development of MRONJ.^{100–103} A need to weigh in the possible gain of quality of life by an implant-supported restoration and the possible risk of developing MRONJ is very important.

An interesting fact is that the AAOMS position paper of 2014 suggested that a drug holiday is a prudent approach for patients with extended exposure history (>4 years), although the group of experts acknowledged the fact that there are limited data to support or refute the benefits of this strategy.⁵ Drug holiday is a discontinuation of the antiresorptive therapy to allow bone marrow recovery and the formation of new osteoclasts so they can reach previous numbers prior to their reduction.⁹⁷ According to the American Dental Association Council on Scientific Affairs,¹⁰⁴ there is not enough evidence to recommend a holiday from antiresorptive medication or waiting periods before performing dental treatment. In the studies included in this review, some authors support the recent recommendations of the AAOMS,⁶¹ whereas others suggest that such a strategy is not needed.⁹⁰

As for denosumab, a drug that does not bind to the bone,²⁶ there are no studies to make any clear conclusions. Unlike BPs, the antiresorptive effects of denosumab should be mostly dissipated within 6 months of ceasing drug intake. However, there are no studies to support or reject the strategy of quitting denosumab therapy in the prevention or treatment of MRONJ.⁵ It is necessary to compare the benefits of a drug holiday before dental implant placement, with the risk of osteoporosis progression in the absence of an antiresorptive medication. There were no studies evaluating dental implant outcomes in patients under treatment with selective estrogen receptor modulators, strontium ranelate, or calcitonin that matched the

inclusion criteria. Hormone therapy for the treatment of osteoporosis and its possible dental implant outcomes was not evaluated in this study, as it is prescribed in a rather limited extent.

Oral hygiene should be improved before antiresorptive medication begins, as it is an important factor to the prevention of MRONJ.¹⁰⁵ Dental implant placement, being a surgical procedure, is often followed by an inadequacy of mechanical plaque control because of pain and discomfort, leading to poor oral hygiene.¹⁰⁶ Chlorhexidine mouthwashes appear effective in reducing inflammation and biofilm during these early healing periods.^{107,108} Patients should also be informed about the possible association between peri-implantitis and the development of MRONJ.⁶⁵ Antibiotic prophylaxis also seems to be a tool for decreasing MRONJ frequency after a surgical procedure.^{105,109} Ata-Ali et al¹¹⁰ in their meta-analysis in 2014 demonstrated that antibiotic use lowered the dental implant failure rate by 66.9%. A similar strategy should be followed in patients under antiresorptive medication who are going to receive dental implants, both to reduce implant failure rates and to possibly minimize the risk of developing MRONJ. In some studies, grafting procedures and sinus lifts before dental implant placement were successfully performed, and the authors reported no cases of MRONJ. The use of plasma rich in growth factors to enhance the healing process was also mentioned.^{78,92,96} However, there is not enough evidence about the safety and success of these procedures in patients under antiresorptive medication, and they should therefore be avoided, whereas minimally invasive operations are preferred. An exact planning phase, primary wound closure, a diet of liquid or soft food, and frequent follow-ups are recommended, similar to teeth extractions.¹¹¹ It is worth mentioning that patients with additional risk factors such as prior or current glucocorticoid exposure (in combination with BPs), rheumatoid arthritis, diabetes, and smoking are at higher risk for developing MRONJ. Therefore, the above-mentioned safety practices are even more important, and determining the individual risk of each patient is the strategy of choice.⁵

CONCLUSION

The results of the included studies cannot claim that antiresorptive medication reduces the success rate of dental implants nor that antiresorptive medication does not affect implant survival rates. This is because of a high number of studies with a limited number of cases, no control groups, and short follow-up periods. Therefore, the accurate success rate of dental implants placed in patients receiving antiresorptive medication cannot be established. Based on the current literature, the accurate risk of MRONJ development in dental implant patients cannot be established either, as a result of the limited number of studies with a proper patient sample. Some studies present cases in which MRONJ occurred as a later complication of previously successful osseointegrated dental implants, but more studies are needed to verify this assertion. Successful dental implant placement is possible in patients who receive antiresorptive medication, but these patients must be informed about the importance of oral hygiene and the possible risk of developing MRONJ as an early or late

complication. Minimally invasive procedures are preferred, and evaluating the individual risk of each patient is very important. A perioperative antibiotic prophylaxis and careful treatment planning with many and frequent follow-ups are recommended. Dental implant placement in patients receiving IV antiresorptive drugs is an absolute contraindication. For patients with benign diseases, antibiotic prophylaxis, or even in some cases, a drug holiday could be the strategy of choice. Nonetheless, more scientific evidence is needed for definitive conclusions on the matter.

ABBREVIATIONS

AAOMS: American Association of Oral and Maxillofacial Surgeons
 ACP: American College of Physicians
 ATP: adenosine triphosphate
 BP: bisphosphonate
 BRONJ: bisphosphonate-related osteonecrosis of the jaw
 IV: intravenous
 MRONJ: medication-related osteonecrosis of the jaw
 NOS: Newcastle-Ottawa Scale

CONFLICT OF INTEREST

The authors report no conflict of interest.

REFERENCES

- Russell RG. Bisphosphonates: the first 40 years. *Bone*. 2011;49:2–19.
- Russell RG, Bisaz S, Fleisch H, et al. Inorganic pyrophosphate in plasma, urine, and synovial fluid of patients with pyrophosphate arthropathy (chondrocalcinosis or pseudogout). *Lancet*. 1970;2:899–902.
- Rupel K, Ottaviani G, Gobbo M, et al. A systematic review of therapeutical approaches in bisphosphonate-related osteonecrosis of the jaw (BRONJ). *Oral Oncol*. 2014;50:1049–1057.
- Drake MT, Clarke BL, Lewiecki EM. The pathophysiology and treatment of osteoporosis. *Clin Ther*. 2015;37:1837–1850.
- Ruggiero SL, Dodson TB, Fantasia J, et al. American Association of Oral and Maxillofacial Surgeons position paper on medication-related osteonecrosis of the jaw—2014 update. *J Oral Maxillofac Surg*. 2014;72:1938–1956.
- Watts NB. Bisphosphonate treatment of osteoporosis. *Clin Geriatr Med*. 2003;19:395–414.
- Delmas PD, Meunier PJ. The management of Paget's disease of bone. *N Engl J Med*. 1997;336:558–566.
- Letocha AD, Cintas HL, Troendle JF, et al. Controlled trial of pamidronate in children with types III and IV osteogenesis imperfecta confirms vertebral gains but not short-term functional improvement. *J Bone Miner Res*. 2005;20:977–986.
- Jung A, Bisaz S, Fleisch H. The binding of pyrophosphate and two diphosphonates by hydroxyapatite crystals. *Calcified Tissue Res*. 1973;11:269–280.
- Rodan GA, Fleisch HA. Bisphosphonates: mechanisms of action. *J Clin Invest*. 1996;97:2692–2696.
- Coxon FP, Thompson K, Roelofs AJ, Ebetino FH, Rogers MJ. Visualizing mineral binding and uptake of bisphosphonate by osteoclasts and non-resorbing cells. *Bone*. 2008;42:848–860.
- Hoefert S, Schmitz I, Tannapfel A, Eufinger H. Importance of microcracks in etiology of bisphosphonate-related osteonecrosis of the jaw: a possible pathogenetic model of symptomatic and non-symptomatic osteonecrosis of the jaw based on scanning electron microscopy findings. *Clin Oral Invest*. 2010;14:271–284.
- Drake MT, Clarke BL, Khosla S. Bisphosphonates: mechanism of action and role in clinical practice. *Mayo Clin Proc*. 2008;83:1032–1045.
- Creemers SC, Eekhoff ME, Den Hartigh J, Hamdy NA, Vermeij P, Papapoulos SE. Relationships between pharmacokinetics and rate of bone turnover after intravenous bisphosphonate (olpadronate) in patients with Paget's disease of bone. *J Bone Miner Res*. 2003;18:868–875.
- Khan SA, Kanis JA, Vasikaran S, et al. Elimination and biochemical responses to intravenous alendronate in postmenopausal osteoporosis. *J Bone Miner Res*. 1997;12:1700–1707.
- Black DM, Abrahamsen B, Bouxsein ML, Einhorn T, Napoli N. Atypical femur fractures: review of epidemiology, relationship to bisphosphonates, prevention, and clinical management. *Endocr Rev*. 2019;40:333–368.
- Gedimantas L, Solomon DH, Kim SC. Bisphosphonates and risk of subtrochanteric, femoral shaft, and atypical femur fracture: a systematic review and meta-analysis. *J Bone Miner Res*. 2013;28:1729–1737.
- Lichtenberger LM, Romero JJ, Gibson GW, Blank MA. Effect of bisphosphonates on surface hydrophobicity and phosphatidylcholine concentration of rodent gastric mucosa. *Dig Dis Sci*. 2000;45:1792–1801.
- Peter CP, Kindt MV, Majka JA. Comparative study of potential for bisphosphonates to damage gastric mucosa of rats. *Dig Dis Sci*. 1998;43:1009–1015.
- Yamamoto K, Kishino M, Nakamura S, Tokushige K. Symptoms and upper gastrointestinal mucosal injury associated with bisphosphonate therapy. *Intern Med*. 2019;58:1049–1056.
- Bone HG, Bolognese MA, Yuen CK, et al. Effects of denosumab on bone mineral density and bone turnover in postmenopausal women. *J Clin Endocrinol Metab*. 2008;93:2149–2157.
- Charopoulos I, Orme S, Giannoudis PV. The role and efficacy of denosumab in the treatment of osteoporosis: an update. *Expert Opin Drug Saf*. 2011;10:205–217.
- Delmas PD. Clinical potential of RANKL inhibition for the management of postmenopausal osteoporosis and other metabolic bone diseases. *J Clin Densitometry*. 2008;11:325–338.
- Cummings SR, San Martin J, McClung MR, et al. Denosumab for prevention of fractures in postmenopausal women with osteoporosis. *N Engl J Med*. 2009;361:756–765.
- Stopeck AT, Lipton A, Body JJ, et al. Denosumab compared with zoledronic acid for the treatment of bone metastases in patients with advanced breast cancer: a randomized, double-blind study. *J Clin Oncol*. 2010;28:5132–5139.
- Hanley DA, Adachi JD, Bell A, Brown V. Denosumab: mechanism of action and clinical outcomes. *Int J Clin Pract*. 2012;66:1139–1146.
- Anastasilakis AD, Toulis KA, Polyzos SA, Anastasilakis CD, Makras P. Long-term treatment of osteoporosis: safety and efficacy appraisal of denosumab. *Ther Clin Risk Manage*. 2012;8:295–306.
- Lipton A, Steger GG, Figueroa J, et al. Extended efficacy and safety of denosumab in breast cancer patients with bone metastases not receiving prior bisphosphonate therapy. *Clin Cancer Res*. 2008;14:6690–6696.
- Uyenne J, Calhoun CC, Le AD. Antiresorptive drug-related osteonecrosis of the jaw. *Dent Clin North Am*. 2014;58:369–384.
- Anastasilakis AD, Makras P. Multiple clinical vertebral fractures following denosumab discontinuation. *Osteoporosis Int*. 2016;27:1929–1930.
- Aubry-Rozier B, Gonzalez-Rodriguez E, Stoll D, Lamy O. Severe spontaneous vertebral fractures after denosumab discontinuation: three case reports. *Osteoporosis Int*. 2016;27:1923–1925.
- Lamy O, Gonzalez-Rodriguez E, Aubry-Rozier B. Response to letter: severe rebound-associated vertebral fractures after denosumab discontinuation. *J Clin Endocrinol Metab*. 2017;102:2112.
- Anastasilakis AD, Polyzos SA, Makras P, Aubry-Rozier B, Kaouri S, Lamy O. Clinical features of 24 patients with rebound-associated vertebral fractures after denosumab discontinuation: systematic review and additional cases. *J Bone Miner Res*. 2017;32:1291–1296.
- Tsourd E, Langdahl B, Cohen-Solal M, et al. Discontinuation of denosumab therapy for osteoporosis: a systematic review and position statement by ECTS. *Bone*. 2017;105:11–17.
- Gambacciani M, Levancini M. Hormone replacement therapy and the prevention of postmenopausal osteoporosis. *Prz Menopausalny*. 2014;13:213–220.
- Jin J. Hormone therapy for primary prevention of chronic conditions in postmenopausal women. *JAMA*. 2017;318:2265.
- Anderson GL, Limacher M, Assaf AR, et al. Effects of conjugated equine estrogen in postmenopausal women with hysterectomy: the Women's Health Initiative randomized controlled trial. *JAMA*. 2004;291:1701–1712.
- Cauley JA, Robbins J, Chen Z, et al. Effects of estrogen plus

progestin on risk of fracture and bone mineral density: the Women's Health Initiative randomized trial. *JAMA*. 2003;290:1729–1738.

39. Qaseem A, Forciea MA, McLean RM, Denberg TD; Clinical Guidelines Committee of the American College of Physicians. Treatment of low bone density or osteoporosis to prevent fractures in men and women: a clinical practice guideline update from the American College of Physicians. *Ann Intern Med*. 2017;166:818–839.
40. Ellis AJ, Hendrick VM, Williams R, Komm BS. Selective estrogen receptor modulators in clinical practice: a safety overview. *Expert Opin Drug Safety*. 2015;14:921–934.
41. Ishtiaq S, Fogelman I, Hampson G. Treatment of post-menopausal osteoporosis: beyond bisphosphonates. *J Endocrinol Invest*. 2015;38:13–29.
42. Meunier PJ, Roux C, Seeman E, et al. The effects of strontium ranelate on the risk of vertebral fracture in women with postmenopausal osteoporosis. *N Engl J Med*. 2004;350:459–468.
43. Reginster JY, Seeman E, De Verjoul MC, et al. Strontium ranelate reduces the risk of nonvertebral fractures in postmenopausal women with osteoporosis: Treatment of Peripheral Osteoporosis (TROPOS) study. *J Clin Endocrinol Metab*. 2005;90:2816–2822.
44. European Medicines Agency. PSUR assessment report. Strontium ranelate. 2013. https://www.ema.europa.eu/documents/variation-report/protelos-h-c-560-psu-0031-epar-assessment-report-periodic-safety-update-report_en.pdf. Accessed December 8, 2018.
45. Huusko TM, Karppi P, Kautiainen H, Suominen H, Avikainen V, Sulkava R. Randomized, double-blind, clinically controlled trial of intranasal calcitonin treatment in patients with hip fracture. *Calcified Tissue Int*. 2002;71:478–484.
46. Marx RE. Pamidronate (Aredia) and zoledronate (Zometa) induced avascular necrosis of the jaws: a growing epidemic. *J Oral Maxillofac Surg*. 2003;61:1115–1117.
47. Troeltzsch M, Woodlock T, Kriegelstein S, Steiner T, Messlinger K, Troeltzsch M. Physiology and pharmacology of nonbisphosphonate drugs implicated in osteonecrosis of the jaw. *J Can Dent Assoc*. 2012;78:c85.
48. Fizazi K, Carducci M, Smith M, et al. Denosumab versus zoledronic acid for treatment of bone metastases in men with castration-resistant prostate cancer: a randomised, double-blind study. *Lancet*. 2011;377:813–822.
49. Guarneri V, Miles D, Robert N, et al. Bevacizumab and osteonecrosis of the jaw: incidence and association with bisphosphonate therapy in three large prospective trials in advanced breast cancer. *Breast Cancer Res Treat*. 2010;122:181–188.
50. Hoefert S, Eufinger H. Sunitinib may raise the risk of bisphosphonate-related osteonecrosis of the jaw: presentation of three cases. *Oral Surg Oral Med Oral Pathol Oral Radiol Endod*. 2010;110:463–469.
51. Vescovi P, Campisi G, Fusco V, et al. Surgery-triggered and non surgery-triggered bisphosphonate-related osteonecrosis of the jaws (BRONJ): a retrospective analysis of 567 cases in an Italian multicenter study. *Oral Oncol*. 2011;47:191–194.
52. Vahtsevanos K, Kyrgidis A, Verrou E, et al. Longitudinal cohort study of risk factors in cancer patients of bisphosphonate-related osteonecrosis of the jaw. *J Clin Oncol*. 2009;27:5356–5362.
53. Saad F, Brown JE, Van Poznak C, et al. Incidence, risk factors, and outcomes of osteonecrosis of the jaw: integrated analysis from three blinded active-controlled phase III trials in cancer patients with bone metastases. *Ann Oncol*. 2012;23:1341–1347.
54. Mavrokokki T, Cheng A, Stein B, Goss A. Nature and frequency of bisphosphonate-associated osteonecrosis of the jaws in Australia. *J Oral Maxillofac Surg*. 2007;65:415–423.
55. Badros A, Terpos E, Katodritou E, et al. Natural history of osteonecrosis of the jaw in patients with multiple myeloma. *J Clin Oncol*. 2008;26:5904–5909.
56. Holzinger D, Seemann R, Matoni N, Ewers R, Millesi W, Wutzl A. Effect of dental implants on bisphosphonate-related osteonecrosis of the jaws. *J Oral Maxillofac Surg*. 2014;72:1937.e1931–1938.
57. Lopez-Cedrun JL, Sanroman JF, Garcia A, et al. Oral bisphosphonate-related osteonecrosis of the jaws in dental implant patients: a case series. *Br J Oral Maxillofac Surg*. 2013;51:874–879.
58. Kasai T, Pogrel MA, Hossaini M. The prognosis for dental implants placed in patients taking oral bisphosphonates. *J Calif Dent Assoc*. 2009;37:39–42.
59. Shabestari GO, Shayesteh YS, Khojasteh A, et al. Implant placement in patients with oral bisphosphonate therapy: a case series. *Clin Implant Dent Relat Res*. 2010;12:175–180.
60. Tallarico M, Canullo L, Khanari E, Meloni SM. Dental implants treatment outcomes in patient under active therapy with alendronate: 3-year follow-up results of a multicenter prospective observational study. *Clin Oral Implants Res*. 2016;27:943–949.
61. Yip JK, Borrell LN, Cho SC, Francisco H, Tarnow DP. Association between oral bisphosphonate use and dental implant failure among middle-aged women. *J Clin Periodontol*. 2012;39:408–414.
62. Giovannacci I, Meleti M, Manfredi M, et al. Medication-related osteonecrosis of the jaw around dental implants: implant surgery-triggered or implant presence-triggered osteonecrosis? *J Craniofac Surg*. 2016;27:697–701.
63. Kwon TG, Lee CO, Park JW, Choi SY, Rijal G, Shin HI. Osteonecrosis associated with dental implants in patients undergoing bisphosphonate treatment. *Clin Oral Implants Res*. 2014;25:632–640.
64. Pogrel MA, Ruggiero SL. Previously successful dental implants can fail when patients commence anti-resorptive therapy: a case series. *Int J Oral Maxillofac Surg*. 2018;47:220–222.
65. Troeltzsch M, Cagna D, Stahler P, et al. Clinical features of peri-implant medication-related osteonecrosis of the jaw: is there an association to peri-implantitis? *J Craniomaxillofacial Surg*. 2016;44:1945–1951.
66. Jacobsen C, Metzler P, Rossle M, Obwegeser J, Zemann W, Gratz KW. Osteopathology induced by bisphosphonates and dental implants: clinical observations. *Clin Oral Invest*. 2013;17:167–175.
67. Camacho PM, Petak SM, Binkley N, et al. American Association of Clinical Endocrinologists and American College of Endocrinology clinical practice guidelines for the diagnosis and treatment of postmenopausal osteoporosis—2016. *Endocr Pract*. 2016;22(suppl 4):1–42.
68. Das S, Crockett JC. Osteoporosis: a current view of pharmacological prevention and treatment. *Drug Des Dev Ther*. 2013;7:435–448.
69. Watts NB, Adler RA, Bilezikian JP, et al. Osteoporosis in men: an Endocrine Society clinical practice guideline. *J Clin Endocrinol Metab*. 2012;97:1802–1822.
70. Buckley L, Guyatt G, Fink HA, et al. 2017 American College of Rheumatology guideline for the prevention and treatment of glucocorticoid-induced osteoporosis. *Arthritis Care Res*. 2017;69:1095–1110.
71. Berardi D, Carlesi T, Rossi F, Calderini M, Volpi R, Perfetti G. Potential applications of bisphosphonates in dental surgical implants. *Int J Immunopathol Pharmacol*. 2007;20:455–465.
72. Lozano-Carrascal N, Salomo-Coll O, Hernandez-Alfaro F, Gehrke SA, Gargallo-Albiol J, Calvo-Guirado JL. Do topical applications of bisphosphonates improve bone formation in oral implants? A systematic review. *Med Oral Patol Oral Cir Bucal*. 2017;22:e512–e519.
73. Wells G, Shea B, O'Connell D, et al. The Newcastle-Ottawa Scale (NOS) for assessing the quality of nonrandomised studies in meta-analyses. http://www.ohri.ca/programs/clinical_epidemiology/oxford.asp. Accessed July 18, 2018.
74. Jeffcoat MK. Safety of oral bisphosphonates: controlled studies on alveolar bone. *Int J Oral Maxillofacial Implants*. 2006;21:349–353.
75. Leonida A, Vescovi P, Baldoni M, Rossi G, Lauritano D. Immediate loading in mandible full-arch: pilot study in patients with osteoporosis in bisphosphonate therapy. *J Oral Implantol*. 2012;38:85–94.
76. Siebert T, Jurkovic R, Stalova D, Strecha J. Immediate implant placement in a patient with osteoporosis undergoing bisphosphonate therapy: 1-year preliminary prospective study. *J Oral Implantol*. 2015;41(special issue):360–365.
77. Goss A, Bartold M, Sambrook P, Hawker P. The nature and frequency of bisphosphonate-associated osteonecrosis of the jaws in dental implant patients: a South Australian case series. *J Oral Maxillofacial Surg*. 2010;68:337–343.
78. Khoury F, Hidajat H. Extensive autogenous bone augmentation and implantation in patients under bisphosphonate treatment: a 15-case series. *Int J Periodontics Restorative Den*. 2016;36:9–18.
79. Lazarovici TS, Yahalom R, Taicher S, Schwartz-Arad D, Peleg O, Yarom N. Bisphosphonate-related osteonecrosis of the jaw associated with dental implants. *J Oral Maxillofacial Surg*. 2010;68:790–796.
80. Martin DC, O'Ryan FS, Indresano AT, et al. Characteristics of implant failures in patients with a history of oral bisphosphonate therapy. *J Oral Maxillofacial Surg*. 2010;68:508–514.
81. Pogrel MA, Ruggiero SL. Previously successful dental implants can fail when patients commence anti-resorptive therapy: a case series. *Int J Oral Maxillofacial Surg*. 2018;47:220–222.
82. Tam Y, Kar K, Nowzari H, Cha HS, Ahn KM. Osteonecrosis of the jaw after implant surgery in patients treated with bisphosphonates: a presentation of six consecutive cases. *Clin Implant Dent Relat Res*. 2014;16:751–761.

83. Al-Sabbagh M, Robinson FG, Romanos G, Thomas MV. Osteoporosis and bisphosphonate-related osteonecrosis in a dental school implant patient population. *Implant Dent*. 2015;24:328–332.
84. Bell BM, Bell RE. Oral bisphosphonates and dental implants: a retrospective study. *J Oral Maxillofacial Surg*. 2008;66:1022–1024.
85. Bell CL, Diehl D, Bell BM, Bell RE. The immediate placement of dental implants into extraction sites with periapical lesions: a retrospective chart review. *J Oral Maxillofacial Surg*. 2011;69:1623–1627.
86. Famili P, Quigley S, Mosher T. Survival of dental implants among post-menopausal female dental school patients taking oral bisphosphonates: a retrospective study. *Compend Contin Educ Dent*. 2011;32:E106–E109.
87. Fugazzotto PA, Lightfoot WS, Jaffin R, Kumar A. Implant placement with or without simultaneous tooth extraction in patients taking oral bisphosphonates: postoperative healing, early follow-up, and the incidence of complications in two private practices. *J Periodontol*. 2007;78:1664–1669.
88. Grant BT, Amenado C, Freeman K, Kraut RA. Outcomes of placing dental implants in patients taking oral bisphosphonates: a review of 115 cases. *J Oral Maxillofacial Surg*. 2008;66:223–230.
89. Holzinger D, Seemann R, Matoni N, Ewers R, Milles W, Wutzl A. Effect of dental implants on bisphosphonate-related osteonecrosis of the jaws. *J Oral Maxillofacial Surg*. 2014;72:e1931–e1938.
90. Koka S, Babu NM, Norell A. Survival of dental implants in post-menopausal bisphosphonate users. *J Prosthodont Res*. 2010;54:108–111.
91. Memon S, Weltman RL, Katancik JA. Oral bisphosphonates: early endosseous dental implant success and crestal bone changes. A retrospective study. *Int J Oral Maxillofacial Implants*. 2012;27:1216–1222.
92. Suvarna S, Dutt P, Misra A, Usmani N, Singh A, Suvarna C. Intricate assessment and evaluation of dental implants in patients on bisphosphonate therapy: a retrospective analysis. *J Contemp Dent Pract*. 2016;17:414–417.
93. Wagenberg B, Froum SJ. A retrospective study of 1925 consecutively placed immediate implants from 1988 to 2004. *Int J Oral Maxillofacial Implants*. 2006;21:71–80.
94. Zahid TM, Wang BY, Cohen RE. Influence of bisphosphonates on alveolar bone loss around osseointegrated implants. *J Oral Implantol*. 2011;37:335–346.
95. Wagenberg BD, Froum SJ, Eckert SE. Long-term bone stability assessment around 1,187 immediately placed implants with 1- to 22-year follow-up. *Int J Oral Maxillofacial Implants*. 2013;28:605–612.
96. Mozzati M, Arata V, Giacomello M, et al. Failure risk estimates after dental implants placement associated with plasma rich in growth factor-Endoret in osteoporotic women under bisphosphonate therapy. *J Craniofacial Surg*. 2015;26:749–755.
97. Marx RE. A decade of bisphosphonate bone complications: what it has taught us about bone physiology. *Int J Oral Maxillofacial Implants*. 2014;29:e247–e258.
98. DeBaz C, Hahn J, Lang L, Palomo L. Dental implant supported restorations improve quality of life in osteoporotic women. *Int J Dent*. 2015;2015:451923.
99. Awad MA, Rashid F, Feine JS, Overdenture effectiveness study team C. The effect of mandibular 2-implant overdentures on oral health-related quality of life: an international multicentre study. *Clin Oral Implants Res*. 2014;25:46–51.
100. Carmagnola D, Celestino S, Abati S. Dental and periodontal history of oncologic patients on parenteral bisphosphonates with or without osteonecrosis of the jaws: a pilot study. *Oral Surg Oral Med Oral Pathol Oral Radiol Endod*. 2008;106:e10–e15.
101. Jabbour Z, El-Hakim M, Mesbah-Ardakani P, Henderson JE, Albuquerque R Jr. The outcomes of conservative and surgical treatment of stage 2 bisphosphonate-related osteonecrosis of the jaws: a case series. *Int J Oral Maxillofacial Surg*. 2012;41:1404–1409.
102. Kumar SK, Meru M, Sedghizadeh PP. Osteonecrosis of the jaws secondary to bisphosphonate therapy: a case series. *J Contemp Dent Pract*. 2008;9:63–69.
103. Niibe K, Ouchi T, Iwasaki R, Nakagawa T, Horie N. Osteonecrosis of the jaw in patients with dental prostheses being treated with bisphosphonates or denosumab. *J Prosthodont Res*. 2015;59:3–5.
104. Hellstein JW, Adler RA, Edwards B, et al. Managing the care of patients receiving antiresorptive therapy for prevention and treatment of osteoporosis: executive summary of recommendations from the American Dental Association Council on Scientific Affairs. *J Am Dent Assoc*. 2011;142:1243–1251.
105. Poxleitner P, Engelhardt M, Schmelzeisen R, Voss P. The prevention of medication-related osteonecrosis of the jaw. *Deutsche Arzteblatt Int*. 2017;114:63–69.
106. Addy M, Moran JM. Clinical indications for the use of chemical adjuncts to plaque control: chlorhexidine formulations. *Periodontol*. 1997;15:52–54.
107. Chye RML, Perrotti V, Piattelli A, Iaculli F, Quaranta A. Effectiveness of different commercial chlorhexidine-based mouthwashes after periodontal and implant surgery: a systematic review. *Implant Dent*. 2019;28:74–85.
108. Solderer A, Kaufmann M, Hofer D, Wiedemeier D, Attin T, Schmidlin PR. Efficacy of chlorhexidine rinses after periodontal or implant surgery: a systematic review. *Clin Oral Invest*. 2019;23:21–32.
109. Montefusco V, Gay F, Spina F, et al. Antibiotic prophylaxis before dental procedures may reduce the incidence of osteonecrosis of the jaw in patients with multiple myeloma treated with bisphosphonates. *Leuk Lymphoma*. 2008;49:2156–2162.
110. Ata-Ali J, Ata-Ali F, Ata-Ali F. Do antibiotics decrease implant failure and postoperative infections? A systematic review and meta-analysis. *Int J Oral Maxillofacial Surg*. 2014;43:68–74.
111. Walter C, Groetz K, Al-Nawas B, Haßfeld S, Sader R, Ullner M. Tooth implants during medical treatment with bone antiresorptive agents (including bisphosphonate) S3-Leitlinie. *DZZ*. 2017;72:64–74.