

Longitudinal Study of Retinal Structure, Vascular, and Neuronal Function in Patients With Relapsing-Remitting Multiple Sclerosis: 1-Year Follow-Up

Qi Chen^{1,2}, Hong Jiang^{2,3}, Silvia Delgado³, Jeffrey Hernandez³, Diego Eduardo Alba², Giovanni Gregori², Kottil W. Rammohan³, Vittorio Porciatti², and Jianhua Wang²

¹ School of Optometry and Ophthalmology, Wenzhou Medical University, Wenzhou, China

² Department of Ophthalmology, Bascom Palmer Eye Institute, University of Miami Miller School of Medicine, Miami, FL, USA

³ Department of Neurology, University of Miami Miller School of Medicine, Miami, FL, USA

Correspondence: Hong Jiang, Bascom Palmer Eye Institute, University of Miami, Miller School of Medicine, 1638 NW 10th Avenue, McKnight Building - Room 202A, Miami, 33136 FL, USA. e-mail: h.jiang@med.miami.edu

Received: July 31, 2020

Accepted: March 28, 2021

Published: May 5, 2021

Keywords: multiple sclerosis; retinal tissue perfusion; volumetric vessel density; low contrast letter acuity; retinal ganglion cell; retinal nerve fiber layer

Citation: Chen Q, Jiang H, Delgado S, Hernandez J, Alba DE, Gregori G, Rammohan KW, Porciatti V, Wang J. Longitudinal study of retinal structure, vascular, and neuronal function in patients with relapsing-remitting multiple sclerosis: 1-year follow-up. *Transl Vis Sci Technol.* 2021;10(6):6. <https://doi.org/10.1167/tvst.10.6.6>

Objective: The purpose of this study was to quantify retinal structural, vascular, and functional changes in patients with relapsing-remitting multiple sclerosis (RRMS) over 1 year.

Methods: Eighty-eight eyes of 44 patients with RRMS underwent assessments of low contrast letter acuity (LCLA), retinal ganglion cell function detected by the steady-state pattern electroretinogram (PERG), axonal microstructural integrity measured as birefringence, intraretinal layer thicknesses by ultra-high-resolution optical coherence tomography (OCT), volumetric vessel density (VVD) by OCT angiography, and retinal tissue perfusion (RTP) by the Retinal Function Imager (RFI). All measurements were performed at baseline and 1-year follow-up. The impacts of disease activities and a history of optic neuritis (ON) were analyzed.

Results: Compared to baseline, there were no significant differences in all variables ($P > 0.05$), except for the axonal birefringence and RTP. The birefringence of the retinal fiber layer at the temporal and superior quadrants was significantly decreased ($P < 0.05$), whereas RTP was significantly increased ($P < 0.05$). In the subgroup with ON, significantly longer PERG latency and decreased VVD were observed at follow-up ($P < 0.05$). In patients with improved LCLA, significantly increased RTP and decreased VVD ($P < 0.05$) were also observed.

Conclusions: This is the first longitudinal study that assessed the RTP and VVD, along with other retinal structural and functional parameters in MS. The recovery of retinal vascular function occurred with the improved LCLA, suggesting that these measurements may be associated with disease progression.

Translational Relevance: The retinal microvascular changes could be potential biomarkers for monitoring therapeutic efficacy in MS.

Introduction

Multiple sclerosis (MS) is a demyelinating inflammatory disorder of the central nervous system with progressive neurodegeneration in young and middle-aged adults. Relapsing-remitting MS (RRMS) is the most common type of MS (more than 80% of all MS cases). Patients with RRMS have acute relapses characterized by periods of clinical/radiological worsening,

such as vision loss and motor deficits, followed by partial or complete recovery (remissions). However, persistent neurological deficits may accumulate after each relapse and progress even without relapses for some patients.¹ The visual pathway is highly involved in MS, with up to 20% of patients with MS presenting with optic neuritis (ON).² Given its highly heterogeneous clinical presentations and disease course, it is critical to identify biomarkers to monitor disease progression and therapeutic efficacy.^{3,4} Although brain

magnetic resonance image (MRI) is routinely used to monitor disease progression, the clinical relevance of the changes in the MRI activity is uncertain.⁵

As the extension of the brain, the retina of the patients with MS displays inflammatory and neurodegenerative changes.⁶⁻⁹ Accumulating evidence indicates that retinal neurodegeneration mirrors brain alterations.¹⁰ For example, using spectral-domain optical coherence tomography (SD-OCT), the thinning of the peripapillary retinal nerve fiber layer (pRNFL) and combined ganglion cell and inner plexiform layer (GCIPL) is correlated with the degree of brain atrophy, visual and global disability, and the effect of MS disease-modifying therapies (DMTs).^{6,7,11} In addition to the retinal neuronal layer thinning, the dysfunction of retinal ganglion cell (RGC) has been detected by the steady-state pattern electroretinogram (PERG).¹² The RNFL is known to exhibit birefringence, which is related to the microstructural integrity of pRNFL and to the normal function of the axons of ganglion cells.¹³ The loss of birefringence of the RNFL was demonstrated by polarization-sensitive OCT (PS-OCT).¹⁴ Besides neurodegeneration, the vascular abnormalities related to chronic inflammation are considered to play a role in MS pathophysiology.¹⁵ Impaired retinal tissue perfusion (RTP),¹⁶ and abnormally increased retinal volumetric microvascular density (VVD)¹⁷ were observed in patients with RRMS.

The goal of the present study was to longitudinally study the retinal microstructure, microvasculature, microcirculation, and axonal and neuronal functions in patients with RRMS to identify possible biomarkers for disease progression and therapeutic efficacy.

Materials and Methods

This is a prospective longitudinal study of 44 patients with RRMS. The study was approved by the Institutional Review Board of the University of Miami and conducted in accordance with the Declaration of Helsinki. The patients were recruited from an ongoing observational cohort study at the MS Center of Excellence and Bascom Palmer Eye Institute of the University of Miami from April 2015 to February 2020. The diagnosis of MS was made based on the 2010, and, more recently, the 2017 revised McDonald Criteria.¹⁸ Prior ON was defined clinically, based on a history of acute vision loss associated with eye pain \geq 6 months ago. Exclusion criteria included ophthalmologic or neurologic disorders (other than MS), such as macular edema, macular degeneration, glaucoma, diabetic and

hypertensive retinopathy, or a refractive error greater than \pm 6 diopters. All subjects were explained about the study procedures and signed informed consents.

Neuroradiology reports of brain MRIs at baseline and follow-up were used to define radiological disease activity. The presence of new or enlarging T2 hyperintense lesions and/or T1 gadolinium enhancement on MRI was defined as having active disease. No evidence of disease activity (NEDA) was defined as no clinical relapses, including ON and other ocular manifestations, no disability progression (Expanded Disability State Scale [EDSS], increased $<$ 1.0), and no active disease on MRI.¹⁹

By consensus, DMTs were classified as low efficacy (interferons, Copaxone, and Aubagio), medium efficacy (Tecfidera and Gilenya), or high efficacy (Tysabri, Ocrevus, and Ofatumumab).²⁰ The change of DMTs within the same efficacy level was defined as lateral change, whereas the change of DMTs to a more efficacious level is defined as DMT escalation.

Routine eye examination was conducted by a neuro-ophthalmologist (author H.J.) at baseline and follow-up visits. The eligibility was reviewed and decided during the eye examination. Patients with other systemic or ocular diseases or refractive errors of more than \pm 6.00 diopters were excluded. Patients were scheduled for a baseline visit and a follow-up visit (12 ± 6 months). During the visit, all participants underwent the routine eye examination, including refraction to get the best-corrected visual acuity (BCVA), slit-lamp biomicroscopy, intraocular pressure (IOP) measurement, and fundus examination, followed by multimodal ophthalmic images. All examinations and imagings were done on the same day of the visits (baseline and follow-up).

Visual Function Measured Using the LCLA Test

The low contrast letter acuity (LCLA; Sloan, Precision Vision, LaSalle, IL, USA) was used to measure low contrast visual acuity with the binocular testing of 2.5% and 1.25% LCLA. Testing occurred with lights off in the test room, and charts were placed on a retro-illuminated cabinet. With the best possible correction for refractive errors, the patients sat at a 2-M distance to read the letters, proceeding top to bottom and from left to right. The number of letters correctly read by the patient was recorded as the test score.²¹

RGC Function Measured Using the PERG Test

A steady-state PERG (SS-PERG) was used. The instrumentation and settings were reported

previously in detail.¹² Briefly, the visual stimulus, a pattern of black-white horizontal square-wave gratings, was generated on a 14 × 14 cm light-emitting diode (LED) display (1.6 cycles/degree, 15.63 reversals/s, 98% contrast, 800 cd/sqm mean luminance, 25 degrees field; Jorvec Corp., Miami, FL, USA). The display LED monitor was placed at 30 cm viewing distance in a dimly lit room. The corrective lenses were worn for the viewing distance to obtain a Jaeger J1+ visual acuity. Subjects looked at the center of the stimulus, while the PERG was recorded from both eyes. The SS-PERG has a sinusoidal-like waveform whose first positive peak corresponds to the P1 wave of the standard transient PERG, and the peak-to-trough amplitude includes both P1 and N2 waves and the standard transient PERG.²² SS-PERG were Fourier-analyzed to extract the zero-to-peak amplitude (microvolts) and phase in degrees that was converted in latency (milliseconds).²³

Axonal Microstructural Integrity Measured as Birefringence Using PS-OCT

The PS-OCT device was custom built, and the instrumentation was reported previously.¹⁴ Briefly, this is a spectral-domain OCT with two identical spectrometers to acquire the reflectivity from the polarized light reflected from the retina and a reference mirror. The birefringence was measured as the phase retardation per unit depth (PR/UD), which is proportional to the birefringence.¹⁴ Because RNFL is known to exhibit birefringence, which is related to the microstructural integrity and normal function of the axons of ganglion cells.¹³ PS-OCT has been used to obtain the information about tissue integrity,¹³ which we refer to here as the axonal microstructural integrity of the retinal nerve fiber. A circular scan with a diameter of 3.5 mm centered on the optic nerve head was performed, and PR/UD data of the pRNFL was calculated in average and quadrantal measurements.¹⁴ One eye of each patient was tested to reduce the patient's burden of having multiple testing. The right eye was the first choice for imaging. If the right eye was not eligible, the left eye was imaged.

Retinal Microvasculature Measured Using OCT Angiography

The Zeiss Cirrus OCT angiography (OCTA) device with AngioFlex (Carl Zeiss Meditec, Dublin, CA, USA) was used to measure retinal microvascular density in the macula of 3 × 3 mm centered on the fovea from both eyes. Enface view vessel images, including

total retinal vascular network (RVN), superficial vascular plexus (SVP), and deep vascular plexus (DVP), were exported and analyzed using the fractal analysis (TruSoft Benoit Pro 2.0; TruSoft International, Inc., St. Petersburg, FL, USA) to obtain fractal dimension (Dbox), representing the vessel density.^{17,24,25} OCTA projection errors as the image artifacts occur due to the large vessels in the superficial layer projected into the deep vascular plexus.^{24,26} Therefore, large vessels with a width > 25 μm were removed in the DVP. In addition, large vessels were also removed from the SVP. Fractal analysis was performed on the skeletonized vessel images to obtain the total retinal vascular density (RVD), superficial retinal vascular density (SVD), and deep retinal vascular density (DVD) in the 2.5-mm diameter annular zone after excluding the foveal avascular zone (diameter = 0.6 mm). VVD (unitless value) was calculated as the vessel density (i.e. Dbox) divided by the corresponding intraretinal tissue volume.¹⁷ The measurements included VVD in the SVP (VVDs), DVP (VVDd), and RVN (VVDr). The tissue volume of these corresponding intraretinal layers was measured in the same zone (2.5 mm in diameter) centered on the fovea using ultra-high-resolution optical coherence tomography (UHR-OCT).

Retinal Microstructure Measured Using UHR-OCT

The UHR-OCT device was custom built and described in many previous studies.^{24,27} Briefly, this is an SD-OCT with an axial resolution of approximately 3 μm and a scan speed of 24,000 A-scans per second. The image acquisition and repeatability of segmentation were investigated and reported previously.²⁸ The details of segmentation and analysis of intraretinal layers using UHR-OCT have also been reported in previous studies in healthy subjects,^{24,29} and patients with Alzheimer's disease³⁰ and MS.^{27,31} In the present study, the scan was set to be 6 × 6 mm centered on the fovea (Fig.). The volumetric scan data (512 × 128 pixels) was processed using commercially available segmentation software (Orion; Voxeleron LLC, Pleasanton, CA, USA) to obtain annular thicknesses and tissue volumes (diameter 6 mm center on the fovea) of intraretinal layers from both eyes.^{27,31} Three intraretinal layers were segmented from the dataset acquired using UHR-OCT. These segmented layers included total retinal thickness (TRT), macular retinal nerve fiber layer (mRNFL), and GCIPL. In comparison, GCIPL and pRNFL were also scanned using the Zeiss Cirrus OCT. The Zeiss elliptical area (red dotted line) was also used to obtain the average thickness of

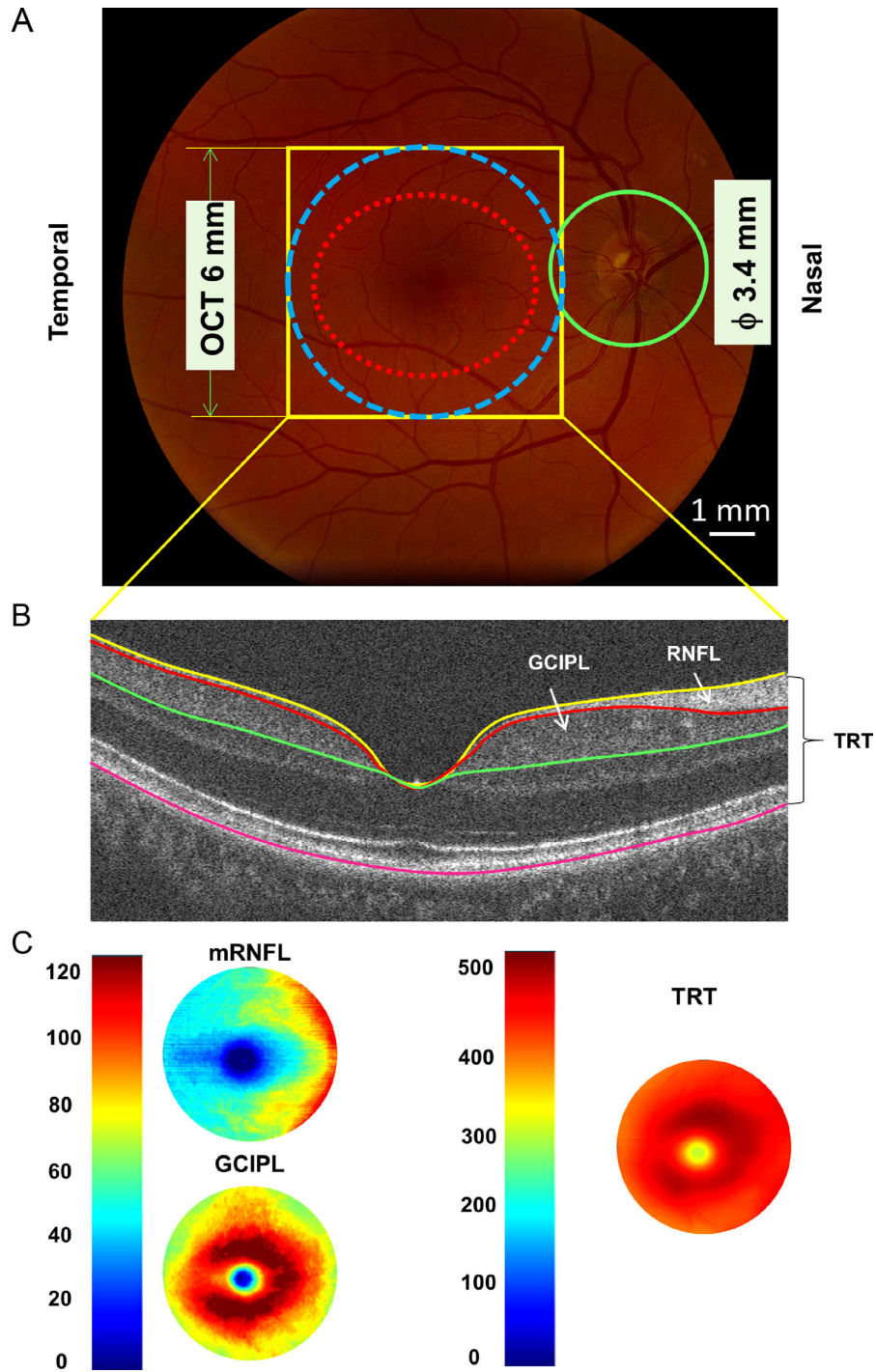

Figure. Retinal thickness measurements using optical coherence tomography. (A) UHR-OCT was used to scan the fovea with a 6×6 mm scan protocol (yellow rectangular area). The data were analyzed in the area of 6 mm disk (blue dotted circle) centered on the fovea to obtain tomographic thickness maps. In comparison, the Zeiss elliptical area (red dotted line) was also used to obtain the average thickness of ganglion cell-inner plexiform layer (GCIPL), imaged using Zeiss Cirrus OCT. In addition, the peripapillary retinal fiber layer (pRNFL, green circle) was also scanned using Zeiss Cirrus OCT. (B) Three intraretinal layers were segmented from the dataset acquired using UHR-OCT. These segmented layers included total retinal thickness (TRT), macular retinal nerve fiber layer (mRNFL), and ganglion cell-inner plexiform layer (GCIPL). (C) Intraretinal layer thickness was calculated using EDTRS partition, and annular thickness in the annulus from 1 to 6 mm in diameter was used. OCT, optical coherence tomography; UHR-OCT, ultra-high resolution optical coherence tomography, ETDRS, Early Treatment Diabetic Retinopathy Study.

GCIPL, which was obtained from the Zeiss GCIPL report. The pRNFL was also obtained from the Zeiss pRNFL report.

Retinal Microcirculation Measured Using Retinal Function Imager

The retinal function imager (RFI) device (Optical Imaging Ltd, Rehovot, Israel) was used to measure retinal blood flow velocity (BFV) and retinal blood flow (RBF). The system was well-described previously.^{24,29,32,33} It applies a stroboscopic light source and a high-speed camera to capture the motion of red blood cell clusters (i.e. blood flow), and the BFV in small vessels is measured. In addition, the RBF was then calculated in all vessels entering the fovea area (diameter 2.5 mm). The RTP was calculated as the RBF divided by the corresponding tissue volume of the macula (diameter 2.5 mm) obtained by UHR-OCT, including RNFL, GCIPL, inner nuclear layer (INL), and outer plexiform layer (OPL).¹⁶ One eye of each patient was tested to reduce the patient’s burden of having multiple testing. The right eye was the first choice for imaging. If the right eye was not eligible, the left eye was imaged.

Statistical Analysis

Descriptive statistics and data analysis were conducted by a statistical software package (SPSS for Windows 26.0; SPSS Inc, Chicago, IL, USA). Values were presented as means ± standard deviation.

Paired *t*-tests were used to determine whether there were any differences in the variables of LCLA, microcirculation, and PR/UD between baseline and after 1-year follow-up. To count inter-eye correlation and visits with the subject between subgroups, generalized estimating equation (GEE) models were used to analyze the changes of these variables between subgroups determined by LCLA, ON, disease activity, and DMT. The covariates were age, sex, and eye. In an exploratory attempt, stepwise regression was used to determine the parameters to predict the LCLA changes. In addition, binary logistic regression was also used to determine the parameters to associate the eyes with a history of ON. Any *P* < 0.05 was considered significant.

Results

The demographic characteristics of 44 patients with MS (88 eyes) at baseline and follow-up are listed in Table 1. In 88 eyes, there were 17 eyes with remote ON. The mean follow-up duration of patients with MS was 11.8 ± 2.2 months ranged from 6 to 18 months. There were no significant differences in parameters, such as mean ocular perfusion pressure (MOPP). Color vision was full, and the confrontation visual field was normal.

The details of the DMT administration over the study period are listed in Table 2. Seventeen patients had DMT escalation (newly started DMT or escalated from low efficacy to high efficacy DMT) due to clinical

Table 1. Demographic Characteristics of Study Subjects

	Baseline	1-y Follow-Up	P Values
Subjects, <i>n</i>	44	44	–
Eye, <i>n</i>	88	88	–
Age, y	40.1 ± 10.3	41.2 ± 10.3	NA
Gender, F:M	38:6	38:6	–
Follow-up duration (mo)	NA	11.8 ± 2.2	NA
SBP (mm Hg)	119.3 ± 11.8	122.4 ± 12.6	0.129
DBP (mm Hg)	79.2 ± 8.9	79.4 ± 7.9	0.872
MAP (mm Hg)	92.5 ± 9.1	93.7 ± 8.9	0.505
HR (beat per minute)	72.5 ± 11.3	72.5 ± 10.8	0.774
IOP (mm Hg)	15.5 ± 2.4	16.1 ± 2.3	0.285
MOPP (mm Hg)	51.1 ± 6.1	51.7 ± 6.0	0.774
EDSS scores	2.4 ± 1.7	2.5 ± 1.7	0.439
DD (y)	5.7 ± 6.7	6.8 ± 6.7	–

F, female; M, male; SBP, systolic blood pressure; DBP, diastolic blood pressure; MAP, mean arterial pressure = DBP + (1/3) (SBP-DBP); HR, heart rate; IOP, intraocular pressure; MOPP, mean ocular perfusion pressure = (2/3) (MAP-IOP); EDSS, Expanded Disability State Scale; DD, disease duration; -, not performed; NA, not applicable.

Table 2. Disease-Modifying Therapy

DMT Escalation	N	DA
None to Gilenya	7	R
None to Tecfidera	1	R
Aubagio to Ofatumumab	1	R
Plegridy to Gilenya	1	R
Tecfidera to Ocrevus	1	R
Copaxone to Gilenya	2	R
Copaxone to Ocrevus	2	R
Betaseron to Gilenya	1	R
Rebif to Gilenya	1	R
Non-DMT escalation		
Rebif	4	NEDA
Tecfidera	7	NEDA
Gilenya	2	NEDA
Tysabri	2	NEDA
Aubagio	1	NEDA
Plegridy	2	NEDA
Copaxone	2	NEDA
None	2	NEDA
Tysabri to Ocrevus due to positive JCV	2	NEDA
Tecfidera to Gilenya due to GI	1	NEDA
Ocrevus	2	MRIa

DMT escalation, newly started or changes of disease-modifying therapy to a more potent level; Non-DMT escalation, no change or changes of disease-modifying therapy within the same potent level; N, number of patients; R, clinical relapses; NEDA, no evidence of disease activities; MRIa, magnetic resonance imaging of new T2 lesions; DA, disease activity; JCV, John Cunningham virus; GI, gastrointestinal side effects.

relapses, which happened more than 3 months before the follow-up visit. The majority of the patients met no evidence of disease activity (NEDA) status and did not change DMT or had a lateral change of DMT. Two patients on Ocrevus had increased MRI disease activity (new T2 lesions) and remained on Ocrevus.

Analysis of the Entire Cohort Between Baseline and Follow-Up

Compared to baseline, there were no significant differences in all variables ($P > 0.05$), except for the pRNFL birefringence and RFI measurements (Table 3). Temporal and superior PR/UD measurements were significantly decreased at follow-up ($P < 0.05$). The arteriolar and venular RBF and RTP were significantly increased at follow-up ($P < 0.05$).

Analysis of Subgroups According to LCLA

Based on the changes of the 2.5% LCLA between baseline and the follow-up, the cohort was divided into two subgroups. All retinal variables were compared between the subgroup with worsened 2.5% LCLA ($n = 16$) and the subgroup with stable or improved LCLA ($n = 23$). Except in the subgroup with significantly improved 2.5% LCLA ($P < 0.001$), there were no significant differences of all the variables between the two subgroups ($P > 0.05$; Table 4).

In the subgroup with worsened 2.5% LCLA, the inferior PR/UD was significantly decreased at the follow-up visit ($P < 0.05$). In the subgroup with stable or improved 2.5% LCLA, a significant decrease of temporal and superior PR/UD, and significant increases of arteriolar and venular RBF and RTP were observed at the follow-up visit ($P < 0.05$).

The patients were also divided into two subgroups according to the change of 1.25% LCLA, resulting in 17 patients with worsened 1.25% LCLA and 22 with stable or improved 1.25% LCLA. There was a significant decline of VVDs in the stable or improved 1.25% LCLA subgroup compared with the worsened 1.25% LCLA subgroup ($P = 0.045$ and $P = 0.035$, respectively).

In the subgroup with worsened 1.25% LCLA, a significant decline of temporal and superior PR/UD were found at the follow-up visit, and also significant decreases of VVDr and VVDs, as well as significantly increased arteriolar and venular RBF and RTP in the subgroup with stable or improved 1.25% LCLA were observed at the follow-up visit ($P < 0.05$). Stepwise regression yielded no parameters entered in the equation to predict the LCLA.

Analysis of Subgroups According to the History of Optic Neuritis

Based on the remote history of optic neuritis (ON; 6 months to 11 years), 88 eyes were divided into ON (17 eyes) and non-ON (71 eyes) subgroups, respectively. There were significant changes of 2.5% LCLA ($P = 0.038$) and PERG latency ($P < 0.001$) between these two subgroups (Tables 5, 6).

In the ON subgroup, significantly longer PERG latency and decreased VVDr were observed at the follow-up visit ($P < 0.05$). In the non-ON subgroup, the changes between the baseline and 1-year follow-up of temporal and superior PR/UD were also significant ($P < 0.05$). Binary logistic regression yielded that no parameters were entered in the equation to predict the eyes with a history of ON.

Table 3. Comparisons of All the Variables Between Baseline and 1-Year Follow-Up in Patients With Multiple Sclerosis

Variables		Baseline (N = 44)	1-y Follow-Up (N = 44)	P Values
Vision function by LCLA test	2.5% LCLA	51.0 ± 8.7	51.6 ± 9.5	0.606
	1.25% LCLA	26.4 ± 10.3	26.5 ± 10.3	0.967
BCVA	LogMAR	0.0 ± 0.2	0.0 ± 0.2	NA
RGC function by PERG test	Amplitude (nV)	962.8 ± 381.9	969.1 ± 361.4	0.952
	Latency (ms)	50.8 ± 3.4	51.1 ± 3.7	0.818
pRNFL birefringence by PS-OCT ^a	Average PR/UD (degree/100 μm)	4.3 ± 2.5	3.7 ± 3.0	0.342
	Temporal PR/UD (degree/100 μm)	5.0 ± 3.9	3.0 ± 2.9	0.010
	Superior PR/UD (degree/100 μm)	4.1 ± 3.3	1.8 ± 2.7	0.001
	Nasal PR/UD (degree/100 μm)	7.8 ± 7.4	7.0 ± 6.1	0.588
	Inferior PR/UD (degree/100 μm)	5.6 ± 3.7	4.2 ± 4.5	0.088
Microvasculature by OCTA	VVDr	1.703 ± 0.224	1.682 ± 0.202	0.183
	VVDs	2.903 ± 0.511	2.867 ± 0.448	0.167
	VVDd	4.077 ± 0.436	4.046 ± 0.373	0.418
Microstructure by UHR-OCT	TRT-annulus (μm)	269.2 ± 13.6	268.6 ± 13.6	0.723
	mRNFL-annulus (μm)	33.6 ± 4.8	33.7 ± 4.7	0.911
	GCIPL-annulus (μm)	65.8 ± 7.6	65.2 ± 7.0	0.546
Microstructure by Zeiss OCT	GCIPL (μm)	76.3 ± 10.0	75.9 ± 9.9	0.004
	pRNFL (μm)	90.6 ± 13.1	89.9 ± 12.8	0.214
Microcirculation by RFI ^a	Arteriolar RBF (nl/s)	2.56 ± 0.80	2.94 ± 0.98	0.016
	Venular RBF (nl/s)	2.49 ± 0.83	2.87 ± 1.00	0.013
	RTP (nl/s/mm³)	2.43 ± 0.88	2.76 ± 1.00	0.042

LCLA, low contrast letter acuity; BCVA, best corrected high contrast visual acuity; PERG, pattern electroretinogram; mRNFL, macular retinal nerve fiber layer; pRNFL, peripapillary retinal nerve fiber layer; PS-OCT, polarization-sensitive optical coherence tomography; PR/UD, phase retardation per unit depth; OCTA, optical coherence tomography angiography; VVDr, volumetric vessel density of retinal vascular network; VVDs, volumetric vessel density of superficial vascular plexus; VVDd, volumetric vessel density of deep vascular plexus; UHR-OCT, ultra-high-resolution optical coherence tomography; TRT, total retinal thickness; RNFL, retinal nerve fiber layer; GCIPL, ganglion cell, and inner plexiform layer; RFI, retinal function imager; RBF, retinal blood flow; RTP, retinal tissue perfusion.

Bold P value represents < 0.05.

^aOnly one eye of each patient was imaged.

Analysis of Subgroups According to Disease Activity

According to disease activity during the study period, the cohort was divided into two subgroups (NEDA vs. non-NEDA). There were 25 patients in NEDA status and 19 with either clinical relapses and/or radiological disease activity. There were no significant differences in the changes in all variables between these two subgroups ($P > 0.05$; Table 7).

In the non-NEDA subgroup, arteriolar RBF, venular RBF, and RTP were significantly increased at 1-year follow-up ($P < 0.05$). In the NEDA subgroup, significantly decreased superior PR/UD was observed at the follow-up visit ($P < 0.05$).

Discussion

To the best of our knowledge, this is the first longitudinal prospective study that monitored a series of

retinal microstructural, microvascular, and neuronal functional and axonal microstructural variables in patients with RRMS. No significant differences in EDSS and LCLA at the follow-up visit compared to that at baseline. The intriguing findings of this study were the improvement of retinal microcirculation (increased RBF and RTP) and the worsening of axonal microstructural integrity (decreased RNFL birefringence) at the follow-up visit in this cohort of patients with stable EDSS, LCLA, and thickness of RNFL.

In MS, the thinning of the RNFL and GCIPL is not only regarded as an early phenomenon,^{34,35} but also has been used as a biomarker for monitoring disease progression.^{36,37} However, the yearly thinning rate of the RNFL is within 1 μm,³⁸ which may explain why we did not see significant changes in pRNFL thickness in the present study. In contrast, the axonal microstructural integrity tested as the birefringence showed a significant decrease, especially in the subgroup of patients who had increased disease activities (clinical relapses and/or radiological disease

Table 4. Comparisons of the Differences of all the Variables Between Baseline and 1-Y Follow-Up According to the Changes of 2.5% and 1.25% LCLA in Patients With Multiple Sclerosis

Δ Variables	Δ 2.5% LCLA			Δ 1.25% LCLA			
	<0 (n = 16)	≥ 0 (n = 23)	P Values	<0 (n = 17)	≥ 0 (n = 22)	P Values	
Clinical index							
	EDSS scores	0.1 ± 0.2	0.0 ± 0.4	0.257	0.1 ± 0.5	0.0 ± 0.2	0.639
	MOPP (mm Hg)	-0.2 ± 5.9	-0.4 ± 6.1	0.907	0.2 ± 7.5	-0.7 ± 4.4	0.673
Vision function by LCLA test	2.5% LCLA	-5.3 ± 4.6*	4.7 ± 5.7*	<0.001	-1.8 ± 7.0	2.5 ± 6.9	0.054
	1.25% LCLA	-1.8 ± 7.6	1.1 ± 5.3	0.181	-5.5 ± 4.0*	4.1 ± 4.5*	<0.001
RGC function by PERG test	Amplitude (nV)	-29.8 ± 293.8	12.3 ± 439.3	0.689	-114.2 ± 432.8	79.4 ± 324.9	0.097
	Latency (ms)	0.2 ± 3.0	-0.6 ± 3.1	0.372	-0.8 ± 3.6	0.1 ± 2.6	0.428
pRNFL birefringence by PS-OCT^b	Average PR/UD (degree/100 μm)	-0.5 ± 4.3	-1.2 ± 4.0	0.648	-0.2 ± 4.4	-1.5 ± 3.8	0.353
	Temporal PR/UD (degree/100 μm)	-1.6 ± 5.5	-2.4 ± 4.5^a	0.651	-3.4 ± 4.0^a	-0.9 ± 5.4	0.109
	Superior PR/UD (degree/100 μm)	-1.6 ± 5.8	-2.1 ± 3.1^a	0.756	-2.7 ± 3.3^a	-1.3 ± 5.0	0.306
	Nasal PR/UD (degree/100 μm)	-3.8 ± 10.0	-1.0 ± 8.7	0.384	-3.8 ± 9.6	-0.8 ± 8.9	0.326
	Inferior PR/UD (degree/100 μm)	-2.9 ± 5.1^a	-0.7 ± 5.6	0.220	-2.9 ± 5.9	-0.5 ± 4.9	0.181
Microvasculature by OCTA	VVDr	-0.030 ± 0.142	-0.030 ± 0.138	0.982	-0.003 ± 0.134	-0.053 ± 0.140^a	0.165
	VVDs	-0.104 ± 0.271	-0.028 ± 0.273	0.307	0.015 ± 0.230	-0.131 ± 0.293^a	0.045
	VVDd	0.004 ± 0.388	-0.108 ± 0.407	0.258	-0.037 ± 0.414	-0.079 ± 0.393	0.694
Microstructure by UHR-OCT	TRT-annulus (μm)	-0.5 ± 6.4	0.9 ± 5.2	0.335	0.1 ± 5.6	0.5 ± 5.8	0.762
	mRNFL-annulus (μm)	0.2 ± 2.2	0.4 ± 3.0	0.725	0.1 ± 2.4	0.5 ± 2.9	0.504
	GCIPL-annulus (μm)	0.7 ± 3.1	-0.6 ± 3.5	0.076	0.3 ± 3.3	-0.4 ± 3.5	0.413
	GCIPL (μm)	-0.3 ± 1.4	-0.6 ± 2.0^a	0.509	-0.3 ± 1.3	-0.7 ± 2.0^a	0.271
Microstructure by Zeiss OCT	pRNFL (μm)	-1.1 ± 3.8	-0.2 ± 4.3	0.345	-0.6 ± 3.1	-0.6 ± 4.8	0.942
Microcirculation by RFI^b	Arteriolar RBF (nl/s)	0.37 ± 0.96	0.55 ± 1.13^a	0.638	0.27 ± 1.17	0.63 ± 0.99^a	0.343
	Venular RBF (nl/s)	0.28 ± 0.93	0.56 ± 1.18^a	0.441	0.19 ± 1.23	0.65 ± 0.98^a	0.241
	RTP (nl/s/mm³)	0.22 ± 1.14	0.46 ± 1.03^a	0.549	0.17 ± 1.29	0.52 ± 0.87^a	0.380

EDSS, Expanded Disability State Scale; LCLA, low contrast letter acuity; PERG, pattern electroretinogram; mRNFL, macular retinal nerve fiber layer; pRNFL, peripapillary retinal nerve fiber layer; PR/UD, phase retardation per unit depth; OCTA, optical coherence tomography angiography; VVDr, volumetric vessel density of retinal vascular network; VVDs, volumetric vessel density of superficial vascular plexus; VVDd, volumetric vessel density of deep vascular plexus; UHR-OCT, ultra-high-resolution optical coherence tomography; TRT, total retinal thickness; RNFL, retinal nerve fiber layer; GCIPL, ganglion cell, and inner plexiform layer; RFI, retinal function imager; RBF, retinal blood flow; RTP, retinal tissue perfusion. Δ, differences between baseline and 1-year follow-up.

^aWith bold values, *P* < 0.05 baseline versus 1-year follow-up. Bold *P* value represents < 0.05.

^bOnly one eye of each patient was imaged.

activity) and associated DMT escalation. The worsening of axonal microstructural integrity but preserved pRNFL thickness indicated possible subtle deterioration of the axonal filaments, such as neurofilaments, axoplasmic membranes, and microtubules.¹³ It coincides with the previous reports that deterioration of axonal cytoskeleton, including neurofilament compactness and phosphorylation, could precede axonal loss.³⁹ The neurodegeneration in patients with MS is noted to be an early onset and continuous progression, even if there are no clinical signs of relapses.^{40,41} Hence, the decreased axonal microstructural integrity but preserved RNFL thickness indicate that RNFL birefringence may be a sensitive biomarker of neurodegeneration.

Furthermore, those patients who were in NEDA status and did not change their DMT had significantly improved retinal microcirculation (increased RTP). On the contrary, those patients who required DMT escalation due to the suboptimal response to treatment did not have significant improvement in their retinal micro-

circulation. These results imply that the retinal microcirculation might correlate with disease activities.

The low contrast visual acuity has been suggested to reflect the neurologic impairment in MS.²¹ Hence, the analysis of subgroups based on the change of the LCLA may provide some critical information. Indeed, in patients with stable or improved 1.25% LCLA, decreased VVDr and VVDs and increased BFV, RBF, and RTP were evident, indicating the improvement of the retinal microvasculature and microcirculation associated with improved visual function. Previous cross-sectional studies demonstrated that the increased VVD might be due to inflammation in patients with RRMS and was found to associate with poor low contrast visual acuity and disability.¹⁷ A trend of increased VVD from healthy subjects to patients with MS and to patients with a history of ON has been reported.¹⁷ The increased VVD has been speculated to be due to diffuse chronic inflammation and relate angiogenesis.^{42,43} The increased inflammation has also been confirmed by histopathologic studies in the

Table 5. Comparisons of all the Variables Between Baseline and 1 Year Follow-Up in Multiple Sclerosis Patients With and Without ON Eyes

Variables	Baseline			1-y Follow-Up			
	ON (17 Eyes)	NON (71 Eyes)	P Values	ON (17 Eyes)	NON (71 Eyes)	P Values	
Vision function by LCLA test	2.5% LCLA	48.9 ± 12.8	51.5 ± 7.3	0.557	47.6 ± 13.6	52.6 ± 8.0	0.224
	1.25% LCLA	21.5 ± 13.0	27.7 ± 9.2	0.141	22.4 ± 14.1	27.6 ± 9.0	0.200
RGC function by PERG test	Amplitude (nV)	719.0 ± 248.2	1027.8 ± 386.4	<0.001^a	699.0 ± 271.4	1033.6 ± 351.6	<0.001^a
	Latency (ms)	48.4 ± 4.5	51.4 ± 2.8	<0.001^a	51.0 ± 5.7	51.1 ± 3.0	0.956
pRNFL birefringence by PS-OCT ^b	Average PR/UD (degree/100 μm)	3.9 ± 2.7	4.4 ± 2.5	0.530	3.5 ± 4.2	3.7 ± 2.5	0.880
	Temporal PR/UD (degree/100 μm)	3.3 ± 3.4	5.6 ± 3.9	0.051	2.3 ± 2.7	3.3 ± 3.0	0.299
	Superior PR/UD (degree/100 μm)	2.7 ± 4.4	4.6 ± 2.7	0.151	1.0 ± 3.6	2.2 ± 2.3	0.309
	Nasal PR/UD (degree/100 μm)	7.3 ± 7.8	8.0 ± 7.3	0.798	7.6 ± 5.8	6.8 ± 6.3	0.728
	Inferior PR/UD (degree/100 μm)	5.5 ± 4.2	5.6 ± 3.6	0.932	2.7 ± 5.8	4.8 ± 3.8	0.263
Microvasculature by OCTA	VVD _r	1.915 ± 0.293	1.653 ± 0.173	0.006^a	1.830 ± 0.276	1.649 ± 0.166	0.082
	VVD _s	3.429 ± 0.658	2.781 ± 0.384	0.002^a	3.210 ± 0.603	2.787 ± 0.366	0.025^a
	VVD _d	4.287 ± 0.609	4.028 ± 0.374	0.163	4.180 ± 0.484	4.016 ± 0.341	0.381
Microstructure by UHR-OCT	TRT-annulus (μm)	255.7 ± 15.8	272.3 ± 10.9	<0.001^a	257.2 ± 15.9	271.4 ± 11.4	<0.001^a
	mRNFL-annulus (μm)	28.9 ± 5.2	34.8 ± 4.0	<0.001^a	29.2 ± 5.5	34.8 ± 3.7	<0.001^a
	GCIPL-annulus (μm)	57.3 ± 7.7	67.8 ± 6.0	<0.001^a	58.4 ± 7.2	66.9 ± 5.9	<0.001^a
Microstructure by Zeiss OCT	GCIPL (μm)	65.9 ± 9.7	78.9 ± 8.3	<0.001^a	65.4 ± 10.1	78.4 ± 8.1	<0.001^a
	pRNFL (μm)	79.3 ± 11.5	93.5 ± 11.9	<0.001^a	80.7 ± 12.0	92.1 ± 12.0	<0.001^a
Microcirculation by RFI ^b	Arteriolar RBF (nl/s)	2.33 ± 0.75	2.62 ± 0.81	0.280	2.79 ± 0.78	2.98 ± 1.03	0.549
	Venular RBF (nl/s)	2.22 ± 0.73	2.55 ± 0.85	0.222	2.65 ± 0.58	2.93 ± 1.08	0.307
	RTP (nl/s/mm ³)	2.57 ± 1.18	2.39 ± 0.81	0.657	2.92 ± 0.92	2.72 ± 1.03	0.588

ON, optic neuritis; EDSS, Expanded Disability State Scale; LCLA, low contrast letter acuity; PERG, pattern electroretinogram; pRNFL, peripapillary retinal nerve fiber layer; PS-OCT, polarization-sensitive optical coherence tomography; PR/UD, phase retardation per unit depth; OCTA, optical coherence tomography angiography; VVD_r, volumetric vessel density of retinal vascular network; VVD_s, volumetric vessel density of superficial vascular plexus; VVD_d, volumetric vessel density of deep vascular plexus; UHR-OCT, ultra-high-resolution optical coherence tomography; TRT, total retinal thickness; RNFL, retinal nerve fiber layer; GCIPL, ganglion cell inner plexiform layer; RFI, retinal function imager; RBF, retinal blood flow; RTP, retinal tissue perfusion.

Δ, differences between baseline and 1-year follow-up.

^aWith bold values, *P* < 0.05 baseline versus 1-year follow-up. Bold *P* value represents < 0.05.

^bOnly one eye of each patient was imaged.

brain and retina in patients with MS.^{9,44} The present study showed the recovery of retinal microvasculature (i.e. decreased VVD) occurred in patients with improved LCLA, suggesting that improved microvasculature might contribute to the improvement of visual function. On the other hand, the retinal microcirculation (abnormally decreased RBF and RTP) was reported to be impaired in patients with RRMS.^{16,32} In the present longitudinal study, some recovery (i.e. increase of the RBF and RTP) of retinal microvascular function was observed in these patients with stable and improved visual function. Furthermore, the recovery of retinal blood flow co-existed with the decrease of the VVD in patients with improved LCLA may indicate that RTP and VVD could be potential markers for evaluation of disease progression and therapeutic efficacy.

Interestingly, temporal and superior PR/UD measurements were significantly decreased at follow-up in patients with improved 2.5% LCLA. This finding is consistent with previous reports that temporal

pRNFL (pRNFL-T)^{45,46} and nasal GCIPL³¹ were significantly thinner when comparing MS patients without a history of ON to healthy controls. The thinning in these sectors was found to associate with visual function and disability. Furthermore, the nasal GCIPL focal thinning of MSNON could be used to predict the conversion to RRMS from the clinically isolated syndrome.⁴⁷ Hence, the decreased temporal and superior PR/UD measurement in patients with improved 2.5% LCLA could be due to the insidious progression in these clinically stable patients, indicating temporal pRNFL axonal microstructural integrity may be a sensitive biomarker in monitoring the disease progression and therapeutic efficacy. However, this speculation will need to be validated in future studies with a large sample size and longer follow-up period.

ON is highly prevalent in patients with MS.⁴⁸ More subretinal thinning,²² impaired microvasculature¹⁷ and microcirculation,^{16,32} and RGC function¹² have been well documented in patients with MS and a history of ON. Shortened PERG latency in patients with RRMS

Table 6. Comparisons of the Differences of All the Variables Between Baseline and 1 Year Follow-Up in Patients With Multiple Sclerosis With and Without ON Eyes

Δ Variables	ON Eyes Versus Non-On Eyes			
	ON (17 Eyes)	Non-On (71 Eyes)	P Values	
Clinical index	EDSS scores	0.0 ± 0.1	0.1 ± 0.4	0.208
	MOPP (mm Hg)	-1.6 ± 6.3	0.1 ± 5.9	0.451
Vision function by LCLA test	2.5% LCLA	-2.1 ± 6.2	1.3 ± 7.4	0.038
	1.25% LCLA	0.4 ± 7.6	-0.2 ± 6.1	0.741
RGC function by PERG test	Amplitude (nV)	-17.7 ± 267.3	-2.6 ± 406.3	0.503
	Latency (ms)	2.1 ± 3.1^a	-0.9 ± 2.8	<0.001
pRNFL birefringence by PS-OCT^b	Average PR/UD (degree/100 μm)	-0.4 ± 5.5	-0.8 ± 3.5	0.799
	Temporal PR/UD (degree/100 μm)	-1.0 ± 5.1	-2.1 ± 4.7^a	0.510
	Superior PR/UD (degree/100 μm)	-1.7 ± 6.0	-2.0 ± 3.2^a	0.851
	Nasal PR/UD (degree/100 μm)	0.2 ± 10.4	-1.6 ± 9.2	0.608
	Inferior PR/UD (degree/100 μm)	-2.7 ± 6.9	-1.0 ± 4.5	0.425
Microvasculature by OCTA	VVDr	-0.078 ± 0.221^a	-0.014 ± 0.110	0.292
	VVDs	-0.185 ± 0.356	-0.025 ± 0.235	0.168
	VVDd	-0.138 ± 0.642	-0.027 ± 0.329	0.481
Microstructure by UHR-OCT	TRT-annulus (μm)	1.2 ± 6.4	0.0 ± 5.4	0.484
	mRNFL-annulus (μm)	0.3 ± 2.3	0.3 ± 2.7	0.885
	GCIPL-annulus (μm)	0.7 ± 1.8	-0.2 ± 3.6	0.145
Microstructure by Zeiss OCT	GCIPL (μm)	-0.9 ± 2.8	-0.4 ± 1.2^a	0.482
	pRNFL (μm)	1.0 ± 5.5	-1.0 ± 3.6^a	0.125
Microcirculation by RFI^b	Arteriolar RBF (nl/s)	0.43 ± 0.81	0.44 ± 1.13	0.980
	Venular RBF (nl/s)	0.40 ± 0.81	0.42 ± 1.16	0.945
	RTP (nl/s/mm³)	0.34 ± 1.19	0.33 ± 1.02	0.979

ON, optic neuritis; EDSS, Expanded Disability State Scale; LCLA, low contrast letter acuity; PERG, pattern electroretinogram; mRNFL, macular retinal nerve fiber layer; pRNFL, peripapillary retinal nerve fiber layer; PS-OCT, polarization-sensitive optical coherence tomography; PR/UD, phase retardation per unit depth; OCTA, optical coherence tomography angiography; VVDr, volumetric vessel density of retinal vascular network; VVDs, volumetric vessel density of superficial vascular plexus; VVDd, volumetric vessel density of deep vascular plexus; UHR-OCT, ultra-high-resolution optical coherence tomography; TRT, total retinal thickness; RNFL, retinal nerve fiber layer; GCIPL, ganglion cell inner plexiform layer; RFI, retinal function imager; RBF, retinal blood flow; RTP, retinal tissue perfusion.

Δ, differences between baseline and 1-year follow-up.

^aWith bold values, *P* < 0.05 baseline versus 1-year follow-up. Bold *P* value represents < 0.05.

^bOnly one eye of each patient was imaged.

translational vision science & technology

and more profound shortening in the eyes with a history of ON were demonstrated.¹² The increased PERG latency in the eyes with a history of ON compared to the eyes without a history of ON, found in the present study, may indicate some recovery of the RGC function.

There are some limitations of the present study. First, the follow-up period may be too short, which may not show the slow and subtle changes. In addition, the follow-up window was too broad, which may further yield variation of the changes. Further studies with longer follow-up time and narrower windows are needed. Second, we did not have patients with progressive MS to further explore these retinal parameter alterations in disease progression. Third, although the MRI brain was used to define the disease activity, the brain

volume loss was not measured. In addition, simultaneously studying the changes in the eyes and brain will further validate whether these retinal alterations could be developed as biomarkers for monitoring disease progression and therapeutic efficacy.

In summary, this longitudinal study of patients with RRMS revealed that the decline of the axonal microstructural integrity in the setting of preserved pRNFL thickness and stable LCLA, which indicated that RNFL birefringence could be a sensitive marker of neurodegeneration. Furthermore, the improved retinal vascular function occurred in patients with improved LCLA, and those in NEDA status suggested that these measurements may be developed as imaging markers for monitoring disease progression and therapeutic efficacy.

Table 7. Comparisons of the Differences of All the Variables Between Baseline and 1 Year Follow-Up in Patients With Multiple Sclerosis With Disease Activity

Δ Variables		Disease Activity		P Values
		NEDA (n = 25)	Activity (n = 19)	
Clinical index	EDSS scores	0.0 ± 0.4	0.1 ± 0.3	0.340
	MOPP (mm Hg)	-1.6 ± 6.6	1.3 ± 4.6	0.139
Vision function by LCLA test	2.5% LCLA	-0.2 ± 8.7	1.6 ± 4.6	0.409
	1.25% LCLA	-0.8 ± 6.5	0.9 ± 6.2	0.386
RGC function by PERG test	Amplitude (nV)	52.3 ± 373.8	-80.7 ± 379.7	0.224
	Latency (ms)	-0.4 ± 2.6	-0.1 ± 3.6	0.880
pRNFL birefringence by PS-OCT^b	Average PR/UD (degree/100 μm)	-0.2 ± 4.1	-1.1 ± 4.2	0.485
	Temporal PR/UD (degree/100 μm)	-1.7 ± 4.7	-2.0 ± 4.9	0.833
	Superior PR/UD (degree/100 μm)	-1.8 ± 4.9	-2.1 ± 3.0^a	0.819
	Nasal PR/UD (degree/100 μm)	-0.5 ± 9.9	-1.7 ± 9.0	0.665
	Inferior PR/UD (degree/100 μm)	-1.5 ± 5.3	-1.5 ± 5.3	0.990
Microvasculature by OCTA	VVDr	-0.032 ± 0.154	-0.019 ± 0.116	0.761
	VVDs	-0.073 ± 0.298	-0.036 ± 0.229	0.636
	VVDd	-0.053 ± 0.401	-0.042 ± 0.407	0.937
Microstructure by UHR-OCT	TRT-annulus (μm)	0.3 ± 5.1	0.2 ± 6.2	0.982
	mRNFL-annulus (μm)	0.3 ± 2.0	0.3 ± 3.2	0.920
	GCIPL-annulus (μm)	0.2 ± 3.4	-0.2 ± 3.3	0.585
Microstructure by Zeiss OCT	GCIPL (μm)	-0.3 ± 1.1	-0.7 ± 2.3	0.247
	pRNFL (μm)	-0.2 ± 3.4	-1.2 ± 4.9	0.326
	Microcirculation by RFI^b	Arteriolar RBF (nl/s)	0.49 ± 0.94^a	0.38 ± 1.19	0.752
Venular RBF (nl/s)		0.48 ± 0.93^a	0.35 ± 1.25	0.717
RTP (nl/s/mm³)		0.37 ± 1.08	0.30 ± 1.03	0.848

NEDA, no evidence of disease activity; EDSS, Expanded Disability State Scale; LCLA, low contrast letter acuity; PERG, pattern electroretinogram; mRNFL, macular retinal nerve fiber layer; pRNFL, peripapillary retinal nerve fiber layer; PS-OCT, polarization-sensitive OCT; PR/UD, phase retardation per unit depth; OCTA, optical coherence tomography angiography; VVDr, volumetric vessel density of retinal vascular network; VVDs, volumetric vessel density of superficial vascular plexus; VVDd, volumetric vessel density of deep vascular plexus; UHR-OCT, ultra-high-resolution optical coherence tomography; TRT, total retinal thickness; RNFL, retinal nerve fiber layer; GCIPL, ganglion cell, and inner plexiform layer; RFI, retinal function imager; RBF, retinal blood flow; RTP, retinal tissue perfusion.

Δ, Differences between baseline and 1-year follow-up.

^aWith bold values, P < 0.05 baseline versus 1-year follow-up. Bold P value represents < 0.05.

^bOnly one eye of each patient was imaged.

Acknowledgments

Supported by the National Multiple Sclerosis Society (RG-1506-04890), NIH Center Grant P30 EY014801, and a Grant from Research to Prevent Blindness (R.P.B.).

Disclosure: **Q. Chen**, None; **H. Jiang**, None; **S. Delgado**, None; **J. Hernandez**, None; **D.E. Alba**, None; **G. Gregori**, None; **K.W. Rammohan**, None; **V. Porciatti**, None; **J. Wang**, None

References

- Noseworthy JH, Lucchinetti C, Rodriguez M, Weinshenker BG. Multiple sclerosis. *N Engl J Med*. 2000;343:938–952.
- Balcer LJ. Optic neuritis. *Curr Treat Options Neurol*. 2001;3:389–398.
- Heesen C, Scalfari A, Galea I. Prognostic information for people with MS: Impossible or inevitable? *Mult Scler*. 2020;26(7):771–773.
- Maysam EN, Eid C, Khoury SJ, Hannoun S. “No evidence of disease activity”: Is it an aspirational therapeutic goal in multiple sclerosis? *Mult Scler Relat Disord*. 2020;40:101935.
- Gasparini C, Prosperini L, Tintore M, Sormani MP, Filippi M, Rio J, Palace J, Rocca MA, Ciccarelli O, Barkhof F, Sastre-Garriga J, Vrenken H, Frederiksen JL, Yousry TA, Enzinger C, Rovira A, Kappos L, Pozzilli C, Montalban X, De SN. Unraveling treatment response in multiple sclerosis: A clinical and MRI challenge. *Neurology*. 2019;92:180–192.

6. Brandt AU, Martinez-Lapiscina EH, Nolan R, Saidha S. Monitoring the Course of MS With Optical Coherence Tomography. *Curr Treat Options Neurol.* 2017;19:15.
7. Talman LS, Bisker ER, Sackel DJ, Long DA, Jr., Galetta KM, Ratchford JN, Lile DJ, Farrell SK, Loguidice MJ, Remington G, Conger A, Frohman TC, Jacobs DA, Markowitz CE, Cutter GR, Ying GS, Dai Y, Maguire MG, Galetta SL, Frohman EM, Calabresi PA, Balcer LJ. Longitudinal study of vision and retinal nerve fiber layer thickness in multiple sclerosis. *Ann Neurol.* 2010;67:749–760.
8. Frohman EM, Fujimoto JG, Frohman TC, Calabresi PA, Cutter G, Balcer LJ. Optical coherence tomography: a window into the mechanisms of multiple sclerosis. *Nat Clin Pract Neurol.* 2008;4:664–675.
9. Green AJ, McQuaid S, Hauser SL, Allen IV, Lyness R. Ocular pathology in multiple sclerosis: retinal atrophy and inflammation irrespective of disease duration. *Brain.* 2010;133:1591–1601.
10. Saidha S, Sotirchos ES, Oh J, Syc SB, Seigo MA, Shiee N, Eckstein C, Durbin MK, Oakley JD, Meyer SA, Frohman TC, Newsome S, Ratchford JN, Balcer LJ, Pham DL, Crainiceanu CM, Frohman EM, Reich DS, Calabresi PA. Relationships between retinal axonal and neuronal measures and global central nervous system pathology in multiple sclerosis. *JAMA Neurol.* 2013;70:34–43.
11. Frohman EM, Costello F, Stuve O, Calabresi P, Miller DH, Hickman SJ, Sergott R, Conger A, Salter A, Krumwiede KH, Frohman TC, Balcer L, Zivadinov R. Modeling axonal degeneration within the anterior visual system: implications for demonstrating neuroprotection in multiple sclerosis. *Arch Neurol.* 2008;65:26–35.
12. Jiang H, Gameiro GR, Hu H, Monsalve PF, Dong C, Hernandez J, Delgado SR, Porciatti VD, Wang J. Shortened Pattern Electroretinogram Latency and Impaired Autoregulatory Dynamics to Steady-State Stimuli in Patients With Multiple Sclerosis. *J Neuroophthalmol.* 2021;41:60–68.
13. Huang XR, Knighton RW. Microtubules contribute to the birefringence of the retinal nerve fiber layer. *Invest Ophthalmol Vis Sci.* 2005;46:4588–4593.
14. Jiang H, Chen W, Delgado S, Liu Y, Lin Y, Wang J. Altered birefringence of peripapillary retinal nerve fiber layer in multiple sclerosis measured by polarization sensitive optical coherence tomography. *Eye Vis (Lond).* 2018;5:14.
15. Minagar A, Jy W, Jimenez JJ, Alexander JS. Multiple sclerosis as a vascular disease. *Neurol Res.* 2006;28:230–235.
16. Liu Y, Delgado S, Jiang H, Lin Y, Hernandez J, Deng Y, Gameiro GR, Wang J. Retinal Tissue Perfusion in Patients with Multiple Sclerosis. *Curr Eye Res.* 2019;44:1091–1097.
17. Jiang H, Gameiro GR, Liu Y, Lin Y, Jeffrey H, Deng Y, Gregori G, Delgado S, Wang J. Visual Function and Disability are Associated with Increased Retinal Volumetric Vessel Density in Patients with Multiple Sclerosis. *Am J Ophthalmol.* 2020;Epub ahead of print.
18. Polman CH, Reingold SC, Banwell B, Clanet M, Cohen JA, Filippi M, Fujihara K, Havrdova E, Hutchinson M, Kappos L, Lublin FD, Montalban X, O'Connor P, Sandberg-Wollheim M, Thompson AJ, Waubant E, Weinshenker B, Wolinsky JS. Diagnostic criteria for multiple sclerosis: 2010 revisions to the McDonald criteria. *Ann Neurol.* 2011;69:292–302.
19. Rotstein DL, Healy BC, Malik MT, Chitnis T, Weiner HL. Evaluation of no evidence of disease activity in a 7-year longitudinal multiple sclerosis cohort. *JAMA Neurol.* 2015;72:152–158.
20. Canissario R, Conway DS, Naismith R, Hyland M. Real world disease modifying therapy prescribing practices in the MS PATHS network in response to MRI activity in multiple sclerosis. ACTRIMS Forum 2020 – Poster Session 1. *Mult Scler J.* 2020;26(1 Suppl.) pp. 16–89. Abstract P112. February 27, 2020. Available at: <https://journals.saagepub.com/action/doSearch?filterOption=thisJournal&SeriesKey=msja&AllField=Real+world+disease+modifying+therapy+prescribing+practices+in+the+MS+PATHS+network+in+response+to+MRI+activity+in+multiple+sclerosis>.
21. Balcer LJ, Baier ML, Cohen JA, et al. Contrast letter acuity as a visual component for the multiple sclerosis functional composite. *Neurology.* 2003;61:1367–1373.
22. Ozdamar O, Toft-Nielsen J, Bohorquez J, Porciatti V. Relationship between transient and steady-state pattern electroretinograms: theoretical and experimental assessment. *Invest Ophthalmol Vis Sci.* 2014;55:8560–8570.
23. Monsalve P, Triolo G, Toft-Nielsen J, et al. Next generation PERG method: expanding the response dynamic range and capturing response adaptation. *Transl Vis Sci Technol.* 2017;6:5.
24. Wei Y, Jiang H, Shi Y, et al. Age-related alterations in the retinal microvasculature,

- microcirculation, and microstructure. *Invest Ophthalmol Vis Sci.* 2017;58:3804–3817.
25. Ong YT, De Silva DA, Cheung CY, et al. Microvascular structure and network in the retina of patients with ischemic stroke. *Stroke.* 2013;44:2121–2127.
 26. Jiang H, Wei Y, Shi Y, et al. Altered macular microvasculature in mild cognitive impairment and Alzheimer disease. *J Neuroophthalmol.* 2018;38:292–298.
 27. Hu H, Jiang H, Gameiro GR, Hernandez J, Delgado S, Wang J. Focal thickness reduction of the ganglion cell-inner plexiform layer best discriminates prior optic neuritis in patients with multiple sclerosis. *Invest Ophthalmol Vis Sci.* 2019;60:4257–4269.
 28. Tan J, Yang Y, Jiang H, et al. The measurement repeatability using different partition methods of intraretinal tomographic thickness maps in healthy human subjects. *Clin Ophthalmol.* 2016;10:2403–2415.
 29. Lin Y, Jiang H, Liu Y, et al. Age-related alterations in retinal tissue perfusion and volumetric vessel density. *Invest Ophthalmol Vis Sci.* 2019;60:685–693.
 30. Shao Y, Jiang H, Wei Y, et al. Visualization of focal thinning of the ganglion cell-inner plexiform layer in patients with mild cognitive impairment and Alzheimer's disease. *J Alzheimers Dis.* 2018;64:1261–1273.
 31. Shi C, Jiang H, Gameiro GR, et al. Visual function and disability are associated with focal thickness reduction of the ganglion cell-inner plexiform layer in patients with multiple sclerosis. *Invest Ophthalmol Vis Sci.* 2019;60:1213–1223.
 32. Jiang H, Delgado S, Tan J, et al. Impaired retinal microcirculation in multiple sclerosis. *Mult Scler.* 2016;22:1812–1820.
 33. Wang L, Jiang H, Grinvald A, Jayadev C, Wang J. A mini review of clinical and research applications of the retinal function imager. *Curr Eye Res.* 2018;43:273–288.
 34. Behbehani R, Adnan H, Al-Hassan AA, Al-Salahat A, Alroughani R. Predictors of retinal atrophy in multiple sclerosis: a longitudinal study using spectral domain optical coherence tomography with segmentation analysis. *Mult Scler Relat Disord.* 2018;21:56–62.
 35. Saidha S, Al-Louzi O, Ratchford JN, et al. Optical coherence tomography reflects brain atrophy in multiple sclerosis: a four-year study. *Ann Neurol.* 2015;78:801–813.
 36. Rothman A, Murphy OC, Fitzgerald KC, et al. Retinal measurements predict 10-year disability in multiple sclerosis. *Ann Clin Transl Neurol.* 2019;6:222–232.
 37. Caldito NG, Saidha S, Sotirchos ES, et al. Brain and retinal atrophy in African-Americans versus Caucasian-Americans with multiple sclerosis: a longitudinal study. *Brain.* 2018;141:3115–3129.
 38. Nolan RC, Akhand O, Rizzo JR, Galetta SL, Balcer LJ. Evolution of visual outcomes in clinical trials for multiple sclerosis disease-modifying therapies. *J Neuroophthalmol.* 2018;38:202–209.
 39. Huang XR, Zhou Y, Kong W, Knighton RW. Reflectance decreases before thickness changes in the retinal nerve fiber layer in glaucomatous retinas. *Invest Ophthalmol Vis Sci.* 2011;52:6737–6742.
 40. Cortese R, Tur C, Prados F, et al. Ongoing microstructural changes in the cervical cord underpin disability progression in early primary progressive multiple sclerosis. *Mult Scler.* 2021;27(1):28–38.
 41. Azevedo CJ, Overton E, Khadka S, et al. Early CNS neurodegeneration in radiologically isolated syndrome. *Neurol Neuroimmunol Neuroinflamm.* 2015;2:e102.
 42. Girolamo F, Coppola C, Ribatti D, Trojano M. Angiogenesis in multiple sclerosis and experimental autoimmune encephalomyelitis. *Acta Neuropathol Commun.* 2014;2:84.
 43. Kirk S, Frank JA, Karlik S. Angiogenesis in multiple sclerosis: is it good, bad or an epiphenomenon? *J Neurol Sci.* 2004;217:125–130.
 44. Frischer JM, Bramow S, Dal-Bianco A, et al. The relation between inflammation and neurodegeneration in multiple sclerosis brains. *Brain.* 2009;132:1175–1189.
 45. Birkeldh U, Manouchehrinia A, Hietala MA, et al. The temporal retinal nerve fiber layer thickness is the most important optical coherence tomography estimate in multiple sclerosis. *Front Neurol.* 2017;8:675.
 46. Klistorner A, Sriram P, Vootakuru N, et al. Axonal loss of retinal neurons in multiple sclerosis associated with optic radiation lesions. *Neurology.* 2014;82:2165–2172.
 47. Pihl-Jensen G, Wanscher B, Frederiksen JL. Predictive value of optical coherence tomography, multifocal visual evoked potentials, and full-field visual evoked potentials of the fellow, non-symptomatic eye for subsequent multiple sclerosis development in patients with acute optic neuritis. *Mult Scler.* 2021;27(3):391–400.
 48. Saidha S, Naismith RT. Optical coherence tomography for diagnosing optic neuritis: are we there yet? *Neurology.* 2019;92:253–254.